การแก้ไขไส้เลื่อนข้างทวารหนักโดยใช้เยื่อหุ้มอัณฑะปลูกถ่ายของตัวเองในสุนัข

<mark>นางสาวกิตติยา ประทุมมินทร์</mark>

ศูนยวทยทรพยากร จุฬาลงกรณ์มหาวิทยาลัย

วิทยานิพนธ์นี้เป็นส่วนหนึ่งของการศึกษาตามหลักสูตรปริญญาวิทยาศาสตรมหาบัณฑิต สาขาวิชาศัลยศาสตร์ทางสัตวแพทย์ ภาควิชาศัลยศาสตร์ คณะสัตวแพทยศาสตร์ จุฬาลงกรณ์มหาวิทยาลัย ปีการศึกษา 2553 ลิขสิทธิ์ของจุฬาลงกรณ์มหาวิทยาลัย

PERINEAL HERNIA REPAIR USING A TUNICA VAGINALIS AUTOGRAFT IN DOGS

Miss Kittiya Pratummintra

สูนย์วิทยทรัพยากร

A Thesis Submitted in Partial Fulfillment of the Requirements for the Degree of Master of Science Program in Veterinary Surgery Department of Veterinary Surgery Faculty of Veterinary science Chulalongkorn University Academic Year 2010 Copyright of Chulalongkorn University

Thesis Title	PERINEAL HERNIA REPAIR USING A TUNICA VAGINALIS	
	AUTOGRAFT IN DOGS	
Ву	Ms. Kittiya Pratummintra	
Field of Study	Veterinary Surgery	
Thesis Advisor	Professor Marissak Kalpravidh, B.Sc., D.V.M., M.S., Ph.D.	

Accepted by the Faculty of Veterinary Science, Chulalongkorn University in

Partial Fulfillment of the Requirements for the Master's Degree

M. Techakum Dean of the Faculty of Veterinary Science

(Professor Mongkol Techakumphu, D.V.M., Doctorate de 3º cycle)

THESIS COMMITTEE

Y. na Songlibla. Chairman

(Assistant Professor Voraphan na Songkhla, D.V.M., Dr.med.vet.)

Maissach Kalprauithe Thesis Advisor

(Professor Marissak Kalpravidh, B.Sc., D.V.M., M.S., Ph.D.)

Stichat Brahmara Examiner

(Professor Atichat Brahmasa, D.V.M., M.Sc.)

M-BL_____Examiner

(Associate Professor Wijit Banlunara, D.V.M., Ph.D.)

htmahmt External Examiner

(Associate Professor Preenun Jitasombuti, D.V.M., M.S.)

กิตติยา ประทุมมินทร์ : การแก้ไขไส้เลื่อนข้างทวารหนักโดยใช้เยื่อหุ้มอัณฑะปลูกถ่าย ของตัวเองในสุนัข. (PERINEAL HERNIA REPAIR USING A TUNICA VAGINALIS AUTOGRAFT IN DOGS) อ. ที่ปรึกษาวิทยานิพนธ์หลัก : ศาสตราจารย์ นายสัตวแพทย์ ดร. มาริษศักร์ กัลล์ประวิทธ์, 58 หน้า.

การแก้ไขได้เลื่อนข้างทวารหนักโดยใช้เยื่อหุ้มอัณฑะปลูกถ่ายของตัวเอง ในสุนัขปวย เพศผู้ และยังไม่ได้ทำหมัน ที่เข้ามารับการรักษาที่โรงพยาบาลลัตว์เล็ก คณะลัตวแพทยศาสตร์ จุฬาลงกรณ์ มหาวิทยาลัย จำนวน 19 ตัว เป็นได้เลื่อนข้างเดียวจำนวน 14 ตัว และ เป็นได้เลื่อนทั้งสองข้างจำนวน 5 ตัว มีได้เลื่อนทั้งหมด 22 ข้างที่ได้รับเยื่อหุ้มอัณฑะปลูกถ่าย สุนัขปวยได้รับการทำศัลยกรรมตัดลูก อัณฑะ และเตรียมแผ่นเยื่อหุ้มอัณฑะก่อนทำการศัลยกรรมแก้ไขได้เลื่อน การทำศัลยกรรมแก้ไขได้เลื่อน จำนวน 17 ข้างที่มีช่องเปิดไม่ได้ขยายลงทางด้านล่างของรูทวาร ใช้การปลูกถ่ายเยื่อหุ้มอัณฑะเพียง อย่างเดียว ส่วนใต้เลื่อนจำนวน 5 ข้างที่มีช่องเปิดขยายกว้างลงไปทางด้านล่างของรูทวาร หรือขนาด ของช่องเปิดได้เลื่อนมีขนาดใหญ่มาก การแก้ไขใช้การปลูกถ่ายเยื่อหุ้มอัณฑะร่วมกับการย้ายตำแหน่ง กล้ามเนื้อ internal obturator จากการติดตามผลเป็นระยะเวลาเฉลี่ย 8.51 (±3.61) เดือน พบว่ามีอัตรา ความลำเร็จคิดเป็นร้อยละ 88.23 (15 ข้าง) ของได้เลื่อนที่ได้รับการปลูกถ่ายเยื่อหุ้มอัณฑะร่วมกับการย้ายตำแหน่ง กล้ามเนื้อ internal obturator จากการติดตามผลเป็นระยะเวลาเฉลี่ย 8.51 (±3.61) เดือน พบว่ามีอัตรา ความลำเร็จคิดเป็นร้อยละ 88.23 (15 ข้าง) ของได้เลื่อนที่ได้รับการปลูกถ่ายเยื่อหุ้มอัณฑะร่วมกับการย้ายตำแหน่ง กล้ามเนื้อ internal obturator หลังการผ่าตัดเป็นเวลา 3 เดือน สุนัขจำนวน 18 ตัว สามารถขับถ่ายได้ ปกติ ส่วนสุนัชอีก 1 ตัว มีอาการเบ่งถ่ายเล็กน้อย พบการกลับมาเป็นใหม่ของได้เลื่อนจำนวน 2 ตัวและ ได้รับการศัลยกรรมแก้ไขและการติดตัวอย่างขึ้นเนื้อของเยื่อหุ้มอัณฑะที่ได้ทำการปลูกถ่ายไว้และ

เนื้อเยื่อใกล้เคียงเพื่อตรวจทางจุลพยาธิวิทยา พบว่าเนื้อเยื่อปลูกถ่ายยังคงมีชีวิตและไม่พบลักษณะการ ปฏิเสธเนื้อเยื่อปลูกถ่าย พบอาการแทรกซ้อนหลังการผ่าตัด ได้แก่ แผลผ่าตัดติดเชื้อ 3 ตัว แผลแตก 2 ตัว และ อัมพฤกษ์ชั่วคราวจากการกระทบเล้นประสาท sciatic 2 ตัว จากการศึกษาในครั้งนี้ พบว่าการ ปลูกถ่ายเยื่อหุ้มอัณฑะของตัวเอง เป็นวิธีการทำศัลยกรรมที่เหมาะสำหรับใช้แก้ไขไส้เลื่อนข้างทวาร หนักในสุนัข ที่มีขนาดช่องเปิดไส้เลื่อนขนาดใหญ่หรือมีกลุ่มกล้ามเนื้อ pelvic diaphragm บาง ซึ่งไม่ สามารถแก้ไขด้วยวิธีมาตรฐาน หรือ วิธีข้ายตำแหน่งกล้ามเนื้อ internal obturator และ เมื่อใช้วิธีการ ปลูกถ่ายเยื่อหุ้มอัณฑะนี้ ร่วมกับการข้ายตำแหน่งกล้ามเนื้อ internal obturator ให้ผลในการแก้ไขไส้ เลื่อนข้างทวารหนักที่ดีกว่าการแก้ไขด้วยวิธีใดวิธีหนึ่งเพียงอย่างเดียว

ภาควิชา.....ศัลยศาสตร์.......ลายมือชื่อนิสิต..<u>ส่องสุด</u> ป<u>รรจ</u>กร สาขาวิชา....ศัลยศาสตร์ทางสัตวแพทย์...ลายมือชื่อ อ.ที่ปรึกษาวิทยานิพนธ์หลัก ปีการศึกษา 2553.....

527 55537 31 : MAJOR VETERINARY SURGERY

KEYWORDS : DOGS / GRAFT / HERNIORRHAPHY / PERINEAL HERNIA / TUNICA VAGINALIS

KITTIYA PRATUMMINTRA : PERINEAL HERNIA REPAIR USING A TUNICA VAGINALIS AUTOGRAFT IN DOGS. THESIS ADVISOR : PROFESSOR MARISSAK KALPRAVIDH, B. Sc., D.V.M., M.S., Ph.D., 58 pp.

Perineal herniorrhaphy using an autologous tunica vaginalis was performed in 19 intact male dogs presented at the Small Animal Hospital, Faculty of Veterinary Science, Chulalongkorm University. Fourteen dogs had unilateral perineal hernia (PH) and 5 dogs had bilateral PH. There were 22 hernias receiving tunica vaginalis autografting. Before PH repair, all dogs were castrated and the tunica vaginalis was harvested. The tunica vaginalis autografting alone was used for repairing 17 hernias that the hernial ring did not extend to ventral of the anus. For 5 hernias with a very large hernial ring or that extended to ventral of the anus, combination of the autografting and transposition of the internal obturator muscle (TIOM) was performed. The postoperative follow-up of 8.51 (±3.61) months found the success rates of 88.23% (15 hernias) of the hernias receiving the autografting alone and 100% (5 hernias) of those receiving the autografting combined with TIOM. At 3 months after surgery, 18 dogs had normal defecation while 1 dog had mild defecation difficulty. Rehemiations occurred in 2 dogs and were repaired by resultring. The grafts together with the adjacent tissues were biopsied for histopathological examination. The grafts were viable and no sign of graft rejection was observed. Postoperative complications were wound infection (3 dogs), wound dehiscence (2 dogs), and temporary sciatic nerve paresis (2 dogs). In conclusion, tunica vaginalis autografting is suitable for repairing the hernia with large hernial ring or thin pelvic diaphragm muscles that is not a candidate of the standard herniorrhaphy or transposition of the internal obturator muscle. Use of this technique in combination with transposition of the internal obturator muscle provides a better result of perineal hemiorrhaphy.

Academic Year : 2010

 Department : Veterinary Surgery
 Student's Signature Kidiye
 Proframe'rich.

 Field of Study : Veterinary Surgery
 Advisor's Signature
 Kidiye

Acknowledgements

I would like to express my deep gratitude to professor Dr. Marissak Kalpravidh for serving as my advisor. His time, interest, and assistance during the research period and thesis preparation can not be expressed adequately. His expertise and encouragement have made my academic accomplishment possible. The gratitude is extended to the Department of Veterinary Surgery and Faculty of Veterinary Science, Chulalongkorn University for funding this research.

I am grateful to my graduate committee, assistant professor Dr. Voraphan na Songkhla, professor Dr. Atichat Brahmasa, associate professor Dr. Wijit Banlunara, and associate professor Dr. Preenun Jitasombuti for their time on review and comments. A special thank is given to associate professor Dr. Wijit Banlunara for his help in histopathological examination.

I wish to express my sincere appreciation to assistant professor Dr. Suwicha Chuthatep for his encouragement, guidance, and support throughout the study, associate professor Achara Tawatsin for her assistance in statistical analysis, and Dr. Sunsanee Pankhum for her help on surgical operations throughout this study.

Appreciation is extended to all faculty members of the Department of Veterinary Surgery, Faculty of Veterinary Science, Chulalongkorn University for their supports. Special thanks are expressed to Ms. Chayada Nonthakijyothin, staff, and nurses in the Surgery Unit of Small Animal Hospital, Faculty of Veterinary Science, Chulalongkorn University for their assistance.

I would like to thank truly my friends for their help, moral support, and providing a pleasant work environment. Many thanks are given to all dogs and theirs owners in this study for their dedication and cooperation.

Finally, I would like to express my most gratitude to my family for their love, support and encouragement throughout my study.

Contents

Page

Abstract (Thai)		
Abstract (English)		
Acknowledgements		
Contents	vii	
List of Tables	х	
List of Figures		
Chapter		
I. Introduction	1	
Importance and Rationale	1	
Objective of Study	3	
Advantag <mark>e</mark> of <mark>Stud</mark> y	4	
II. Literature Review	5	
Perineal anat <mark>o</mark> my	5	
Pathogenesis	6	
Clinical signs	8	
Diagnostic tools	8	
Medical and dietary treatments	9	
Surgical treatments	9	
Other surgical procedures	10	
Placement of prosthetic implants	11	
Placement of autogenous grafts	12	
Use of tunica vaginalis in urethral defect repair	13	
Use of tunica vaginalis in hernia repair	13	
Use of tunica vaginalis in perineal hernia repair	14	
Additional procedures	14	
Complications	14	

Chapter

III. N	Naterials and Methods	16
	Animals	16
	Equipments	16
	Materials and Methods	17
	Anesthesia	17
	Radiography	17
	Surgical procedures	19
	Postoperative management	25
	Monitoring period	25
	Data Collection and Analysis	25
	Blood profiles	25
	Clinical signs	25
	Plain and contrast radiographs	25
	Surgical procedure and time	25
	Bacterial culture and sensitivity test	26
	Tissue collection and histopathological examination	26
	Graft collection and histopathological examination	26
	Recurrence and complications	26
	Statistic analysis	26
IV. F	Results	27
	Signalment	27
	Clinical signs	27
	Laboratory findings	30
	Radiographic findings	32
	Surgical procedures	32
	Follow-up evaluation	33
	Postoperative complications	40
	Tissue collection and histopathological examination	40

Chapter

Graft collection and histopathological examination	40
V. Conclusion, Discussion, Comment	44
Conclusion	44
Discussion	45
Comment	52
References	53
Biography	58



ศูนย์วิทยทรัพยากร จุฬาลงกรณ์มหาวิทยาลัย

List of Tables

Table		Page
1	Signalment, clinical signs, and concurrent diseases	28
2	Number of dogs with and without urinary bladder (UB) retroflexion and	
	with and without prostatomegaly associated with perineal hernia that	
	had increased preoperative blood urea nitrogen (BUN), creatinine, and	
	WBC	30
3	Preoperative complete blood count and blood chemistry	31
4	Description of hernias and surgical procedures	37
5	Preoperative and postoperative radiographic findings of the rectum and	
	defecation pattern	38



List of Figures

Figure		Page
1	A Foley inserted into the rectum and fixed in place with a purse-string	
	suture and the catheter's balloon filled with normal saline solution	18
2	A Foley connected with a 3-way stop-cock attached to a syringe for air	
	inflation	18
3	Ventrodorsal and lateral radiographs of the caudal abdomen taken	
	immediately after air inflated into the rectum and colon	19
4	A) Testis with tunica vaginalis after castration. B) The TV was cut along	
	the greater curvature. C) The harvested TV graft	20
5	Herniated small intestine	21
6	Aspiration of the prostatic abscess	21
7	The tunica vaginalis graft inserted under the coccygeal muscle	22
8	Four to 5 sutures anchoring the TV graft with the sacrotuberous	
	ligament and external anal sphincter	23
9	Numbers of the dogs showing various clinical signs	27
10	Surgical procedures used for unilateral and bilateral PH repairs	32
11	A and B) Preoperative left lateral and ventrodorsal abdominal contrast	
	radiographs showed rectal dilation. C and D) Immediate postoperative	
	left lateral and ventrodorsal abdominal contrast radiographs showed	
	improvement of rectal alignment and decrease in rectal size	35
12	A) Preoperative left lateral contrast radiograph showed rectal	
	deviation. B) Immediate postoperative left lateral contrast radiograph	
	showed an improvement of rectal	
	alignment	36
13	Preoperative and postoperative rectal abnormalities	36
14	The histopathological findings of the graft biopsied from dog 2. The	
	apposing area between the tunica vaginalis graft and the adjacent	
	tissue. Neovascularization	41

Figure

- The histopathological findings of the graft biopsied from dog 19.
 Fibrous hypertrophy and collagen synthesis, regeneration of
 mesothelial cells and neovascularization in the tunica vaginalis graft.... 43



ศูนย์วิทยทรัพยากร จุฬาลงกรณ์มหาวิทยาลัย

Page

Chapter I

Introduction

Importance and Rationale

Perineal hernia (PH) is a protrusion of the abdominal organs into the perineal area. It results from failure of pelvic diaphragm muscles that support the rectal wall. The pelvic diaphragm muscles consist of the coccygeal and levator ani muscles which are covered by the external and internal fascias. PH commonly develops between the external anal sphincter and levator ani muscle and occasionally develops between the levator ani and coccygeal muscles (Bellenger and Canfield, 2002). Deterioration of these muscles results in weakness of the rectal support. Causes of the deterioration could be one or combination of the pathological processes including sex hormonal imbalance, prostate abnormalities, muscle atrophy, and myopathies (Bellenger and Canfield, 2002). The incidence of PH in dogs of 35.83% at Murdoch University Veterinary Hospital (1978-1999) and 44.03% at University of Sydney Veterinary Teaching Hospital (1974-1989) have been reported (Read and Bellenger, 2002). PH is most common in aging male dogs (7-9 years) and rarely found in female or age before 5 years (Bellenger and Canfield, 2002).

Clinical signs associated with PH would not be permanently eliminated by conservative treatment using medicine and dietary control. Surgical treatment is the treatment of choice for the reconstruction of the pelvic diaphragm and alleviation of the clinical signs (Bellenger and Canfield, 2002). Since the first report of suturing repair of the pelvic diaphragm in 1950s, there have been several reports on the use of standard perineal herniorrhaphy (Bojrab, 1981; Robertson, 1984; Orsher, 1986; Anderson et al., 1998). Recurrence of PH commonly occurs at the ventral area (Vnuk et al., 2008) and is found at the rates of 10% (Petit, 1962), 15.4% (Bellenger, 1980), and 46% (Burrows and Harvey, 1973). Several techniques of perineal herniorrhaphy have been reported in attempt to lessen the recurrence. Among these, transposition of the internal obturator muscle (TIOM) is one of techniques that can increase the strength of the

ventral hernial area and decrease the recurrence rate to lower than 10% (Bellenger and Canfield, 2002). Other techniques that use the patient own tissue in closing the defect are transposition of the superficial gluteal muscle (Spreull and Frankland, 1980), transposition of the semitendinosus muscle (Chamber and Rawling, 1991). The success rate of the latter 2 techniques using the gluteal muscle were less than that of the standard herniorrhaphy. Use of fascia lata as an autologous graft for repairing PH was studied and no recurrence was found during 5.8 postoperative months. The dog lamed but was normal within a few days after surgery (Bongartz et al., 2005). Recent case report in a dog with PH repaired by closing the perineal hernial ring with an autologous tunica vaginalis flap inserted intraabdominally through the inguinal ring (Shigeo et al., 2004). An excellent result with no recurrence was found during 5 years of observation. Placement of prosthetic implants, either synthetic materials or biological grafts, is an alternative technique of PH repair in dogs. These materials include polypropylene mesh (Clarke, 1989), porcine dermal collagen sheet (Frankland, 1986), and porcine small intestinal submucosa (PSIS) (Stoll et al., 2002). The success rate of polypropylene mesh placement is 91.7% (Clarke, 1989). A recent study has proved that PSIS is a suitable biomaterial for perineal herniorrhaphy in the dog (Stoll et al., 2002). Although uses of the synthetic and biological materials are effective, they are expensive. An ideal material should be inexpensive and easy to use, promote host tissue ingrowth, heal the defect with the strength equal to the normal tissue, resist the infection, not enhance the inflammatory response, and inhibit adhesion and fistula formation (Stoll et al., 2002).

There have been a few studies on the effective use of tunica vaginalis for repairing various defects such as the urethral defect in rabbits (Calado et al., 2005; Leslie et al., 2009), the abdominal wall defects in rats (Hafeez et al., 2005), the umbilical hernia in sheep (Abass, 2008), and the induced urinary bladder wall defect in dogs (Wongsetthachai et al., 2010). The purpose of this study was to repair large PH with an autologous tunica vaginalis graft in dogs. The graft could be harvested right before perineal herniorrhaphy from castration which should be performed to eliminate the effect of relaxin on PH pathogenesis (Niebauer et al., 2005).

Objectives of Study

To evaluate the efficacy of the autologous tunica vaginalis graft in PH repair in dogs

Research Frame

This study was designed to use the tunica vaginalis as an autograft to repair PH in 20 dogs which were presented at the surgery unit of Small Animal Hospital, Faculty of Veterinary Science, Chulalongkorn University. Signalment, clinical signs, duration and side of PH, and concurrent diseases of the animals were recorded. All dogs were anesthesized and plain or contrast radiographs of the caudal abdomen and perineal area were taken before surgery to identify the herniated organs and concurrent rectal diseases. Afterwards, the dogs were castrated and the tunica vaginalis was harvested. Then, herniorrhaphy was performed using an autologous tunica vaginalis graft to strengthen the pelvic diaphragm. In case of hernial ring extended to ventral of the anus, transposition of the internal obturator muscle was additionally performed. In dogs with a very large PH, massive bowel herniation, recurrence, or rectal prolapse, the colopexy was also applied. During 4 postoperative days, the surgical wound was cleaned and observed for swelling, seroma, dehiscence, hematoma, and infection. Stitch removal was made 10 days after surgery after which the follow-up was made by phone call every 2 to 4 weeks. Defecation was subjectively assessed as normal or tenesmus by the dog owners. Radiographs and contrast radiography were indicated if rectal disorder or defecation difficulty remained.

Research Question.

Can tunica vaginalis be used as an autologous graft for PH repair in dogs?

Keywords (Thai):

สุนัข เนื้อเยื่อปลูกถ่าย การแก้ไขไส้เลื่อน ใส้เลื่อนข้างทวารหนัก เยื่อหุ้มอัณฑะทูนิกา วาจัยนาลิส

Keywords (English):

Dogs, Graft, Herniorrhaphy, Perineal hernia, Tunica vaginalis

Advantages of Study

Tunica vaginalis transplantation would be an alternative surgical treatment in the dog with moderate to large PH. The technique would be beneficial for the patient with very weak pelvic diaphragm which cannot be repaired solely by standard herniorrhaphy and/or transposition of the internal obturator muscle.



ิ คูนยวทยทรพยากร จุฬาลงกรณ์มหาวิทยาลัย

Chapter II Literature Review

Perineal hernia (PH) is caused by weakness of pelvic diaphragm resulting in protrusion of the internal organs. PH commonly occurs in old intact male dogs. Pathogenesis of PH involves many factors which may be one or combination of various pathological processes. The pathology includes muscular atrophy, myopathies, imbalance of gonadal hormone, and prostate involvement (Bellenger and Canfield, 2002). Castration can reduce relaxin hormone which increases in diseased prostate and causes friable pelvic diaphragm (Burrows and Harvey, 1973). Consequently, castration can reduce recurrent rate (Bellenger and Canfield, 2002). The commonly used surgical treatments of PH consists of standard herniorrhphy and transposition of the internal obturator muscle. The limitations of these surgical procedures are weak or friable pelvic diaphragm muscles including the internal obturator muscle (Aliabadi and Dehghani, 2007) and very large PH. Therefore, synthetic or biological material is used for repairing PH that is not the candidate of the standard herniorrhphy and transposition of the internal obturator muscle. However, both types of the materials are expensive and thus their use is limited. This study is interested in using the tunica vaginalis as an autograft for large PH repair in dogs. The graft can be harvested from castration right before herniorrhaphy. There was only one report on the use of a tunica vaginalis pedicle graft to repair PH with satisfied result of no recurrence or postoperative complications during 5 years of observation (Shigeo et al., 2004).

Perineal anatomy

The perineum is part of the body wall which covers up the pelvic outlet and surrounds the rectum and urogenital canal. Boundaries of this area are the first caudal vertebra dorsally, the sacrotuberous ligament laterally, and the ischial tuberosities and arch ventrally. The important structure in this area is the pelvic diaphragm which composes of the levator ani and coccygeal muscles. The straplike coccygeal muscle extends from the ischiatic spine to transverse processes of the caudal vertebrae 2 to 4. The fan-shape levator ani muscle has two parts, the iliocaudal and pubocaudal parts.

The iliocaudal part extends from medial surface of the ilial body to ventral aspect of the caudal vertebra 5 while the pubocaudal part extends from dorsal surface of the pubis to ventral surface of the caudal vertebra 4. Actions of the coccygeal muscle and the iliocaudal part of the levator ani muscle are bilateral pressing the tail base against the anus and unilateral flexing the tail laterally. Action of the pubocaudal part of the levator ani muscle is bilateral compression on the rectal wall during defecation. Muscles forming a partition between the pelvic canal and the ischiorectal fossa consist of the external anal sphincter, the coccygeal and levator ani muscles medially, caudal part of the superficial gluteal muscle laterally, and the internal obturator muscle ventrally. Others important structures in this area include the pudendal nerve, internal pudendal artery and vein which should be identified and reflected during surgery (Bellenger and Canfield, 2002). Their direction is caudomedially over the internal obturator muscle towards root of the penis. The most important branch of the pudendal nerve innervates the external anal sphincture to control anal canal closure.

Pathogenesis

Etiology and pathogenesis of PH involve many factors causing deterioration of the pelvic diaphragm muscles which may be one or combination of various pathological processes. Muscular atrophy is the progressive process that may be neurogenic or senile (McGavin and Valentine, 2001). The neurogenic atrophy is resulted from partial or complete interruption of the nerve. The affected muscle is reduced in size but retains normally structural features. The interruption of the nerve may be resulted from straining during defecation that stretches the motor nerve (Harvey, 1977). Clinical signs are tenesmus and perineal swelling (Campbell and Lawson, 1963; Weaver, 1974). The senile atrophy develops gradually and all muscles of the body are affected to varying degree (McGavin and Valentine, 2001). Myopathies are primary degenerative conditions including muscular dystrophy, dermatomyositis, and polymyositis (Sjollema et al., 1993). Other disorders that may be associated with myopathies are endocrine imbalance and neoplasia. Imbalance of gonadal hormones may involve in the pathogenesis of PH. Excessive estrogen from aging testis may contribute to relaxation of the pelvic diaphragm muscles (Petit, 1962). However, one study did not find estrogen receptors in the levator ani and coccygeal muscles in healthy beagle dogs before or after castration and in dogs with PH (Mann et al., 1995). Another theory implies that a deficiency of androgenic steroids can cause weakening of the pelvic diaphragm muscles (Mann et al., 1989). Concentrations of androgen receptors in the levator ani and coccygeal muscles in the castrated and noncastrated dogs with PH were lower than in the castrated and noncastrated dogs without PH. Moreover, significant increase of androgen receptors was observed after castration in normal dogs but not observed in the castrated dogs with PH. Paucity of androgen receptors may result in inadequate androgenic trophic influence and subsequent muscular atrophy leading to PH (Mann et al., 1995).

In a preliminary study of the effect of testosterone on the levator ani muscle in six male dogs, no correlation was found among the testosterone level, muscle fiber size, and fiber type I and type II distribution (Desai, 1982). Serum testosterone level in noncastrated dogs with PH was not significantly different from that in the noncastrated dogs without PH of the same age, whereas the serum testosterone level in the castrated dogs with PH was significantly less than that in the noncastrated dogs with PH and in the noncastrated dogs without PH (Mann et al., 1989). The serum testosterone-to-estradiol ratio paralleled the serum testosterone concentration. Because of no significant difference in serum estradiol-17ß concentration among the noncastrated dogs with PH, castrated dogs with PH, and noncastrated dogs without PH, castration is not recommended unless the prostatomegaly or other castration-responsive contributory factor is present (Mann et al., 1989).

Merchav et al. (2005) found higher relaxin receptor, compared with clinically normal dogs, within muscles of the pelvic diaphragm of dogs with PH. Relaxin hormone of the many species is synthesized in the prostate gland and secreted into the seminal plasma (Weiss, 1989). Relaxin may leak from the hypertrophied prostate of dogs causing local muscle atrophy and softening of the connective tissue, leading to PH formation (Niebauer et al., 2005). Therefore, castration should be performed in dogs with PH to decrease relaxin production from the hypertrophic prostates and periprostatic tissue, commonly found in dogs with PH, to prevent the recurrence.

Clinical signs

Clinical signs of PH are usually present as swelling on one or both sides of the perineal area, constipation (difficult defecation), obstipation (intractable constipation), tenesmus (straining to defecation), and dyschezia (painful defecation) which may be caused by concurrent rectal diseases. Stranguria (painful urination) may be associated with prostatic diseases or retroflexed urinary bladder. The bladder retroflexia occurs in 20-25% of the dogs with PH (Hosgood et al., 1995). Other occasional clinical signs include ulceration of the skin overlying the swelling, fecal incontinence (Burrows and Harvey, 1973; Sjollema and Sluijs, 1989), urinary incontinence (Sjollema and Sluijs, 1989), and altered tail carriage (Bellenger, 1980).

Diagnostic tools

Diagnosis of PH is based on history, clinical signs, physical examination including rectal examination, radiology, and ultrasonography. During the early stage of perineal hernia, diagnosis may be difficult, however, it is obvious when clinical signs are progressive (Anderson et al., 1998). The distinct clinical sign indicating PH is swelling of one or both sides of the perineal area (Bellenger and Canfield, 2002).

Rectal examination can assess the support deficit of the pelvic diaphragm on one or both sides of the rectum. Rectal deviation (curvature of the rectum into the hernia), rectal sacculation (unilateral dilation of the rectal wall), rectal dilation (bilateral dilation of the rectal wall), and rectal diverticulum (tearing of seromuscular layers of the rectal wall resulting in mucosa protrusion into the hernia) may be found (Vnuk et al., 2008).

For patients with clinical signs of urinary tract involvement, the caudal abdominal radiographs should be taken. Furthermore, radiographs can identify others herniated organs. If the urinary bladder is not clearly seen in plain radiographs, retrograde urethrography or cystography should be additionally performed (Anderson et al., 1998). Ultrasonography is a beneficial noninvasive diagnostic tool that can identify location of the urinary bladder and diseased prostate. In addition, ultrasonography can be used for guiding cystocentesis and prostatocentesis (Anderson et al., 1998).

Medical and dietary treatments

Medical treatment is adjunctive to the surgical treatment. Without surgical procedure, the clinical signs associated with PH would not be permanently cured (Harvey, 1977). Goal of the medical treatment is to palliate the clinical signs by softening feces and maintaining regular defecation.

The medical treatment consists of giving high fiber and moist food, bulkforming laxatives (to retain water and electrolytes on the intestinal lumen to soften and increase fecal bulk) (Upson, 1972; Fingl, 1980), docusates (to reduce absorption of electrolytes, to increase permeability of the mucosa, and to keep feces soft) (Fingl, 1980), and hormonal therapy (such as castration in case of prostate gland hyperplasia) (Bellenger and Canfield, 2002).

Surgical treatments

Two surgical techniques commonly used are standard herniorrhaphy and transposition of the internal obturator muscle (TIOM). The standard herniorrhaphy is the anatomical reposition technique which places simple interrupted sutures securing together the external anal sphincter, levator ani and coccygeus muscles, and sacrotuberous ligament at the ventrolateral perineal area. In addition, suturing the external anal sphincture with the internal obturator muscle is commonly performed (Hedlund and Fossum, 2007). The advantage of this technique is that the procedure is not complicated but it is difficult to close the ventral aspect of the hernia. Postoperative tenesmus and rectal prolapse are frequently found (Hedlund and Fossum, 2007) and the recurrence rate after this technique ranges from 10 to 46% (Petit, 1962; Burrows and Harvey, 1973).

TIOM is performed by elevating and rolling up the periosteum together with the internal obturator muscle from the ischium over the defect to allow incorporation of the muscle with the external anal sphincter, coccygeal, and levator ani muscles (Hedlund and Fossum, 2007). Strength of the pelvic diaphragm was improved after the TIOM. A comparative study on the correction of PH by TIOM and standard herniorrhaphy found the recurrence rates of 11% and 27%, respectively (Vnuk et al., 2008). Furthermore, less tension on the suture line and less deformity of the anus were observed after TIOM. However, this technique is limited in case of weak and friable internal obturator muscle (Aliabadi and Dehghani, 2007).

Others surgical procedures

Superficial gluteal muscle transplantation (Spreull and Frankland, 1980) and use of the semitendinosus muscle flap (Chamber and Rawling, 1991) in attempt to make a strong pelvic diaphragm have been reported.

Superficial gluteal muscle transplantation

Transplantation of the superficial gluteal muscle has been reported in some cases of large breed dogs especially the Boxer in which TIOM is not feasible because of inadequate length of the muscle to cover the defect. This technique is also used when the coccygeal muscle is deficient (Bellenger and Canfield, 2002). The surgical procedure is performed with the dog in lateral recumbency and the affected side upward. An incision is made extending from thigh to the anal sphincter. Skin and fascia are reflected to expose the superficial gluteal muscle on the craniodorsal aspect of the biceps muscle. Tendon of the biceps at its insertion, the trochanter tertius at the proximal fifth of the lateral aspect of the femur, and the posterior part of tensor fascia lata are cut and reflected to cover the ischiorectal fossa. The anterior gluteal blood and nerve supply are preserved to make the transplanted muscle flap alive. The gluteal aponeurotic tendon is placed over and sutured with the external anal sphincter muscle while the muscle belly is sutured to the adjacent tissues below and above the fossa. Then, the subcutaneous tissue and skin are closed. In one study, the superficial gluteal muscle transplanted 3 years previously survived and effectively supported the rectum

(Spreull and Frankland, 1980). The success rate of this technique was 64% which was lower than 81% of the standard herniorrhaphy (Weaver and Omamegbe, 1981).

Use of the semitendinosus muscle flap

This technique has been reported in a dog with bilateral PH which recurred after surgery at the ventral area (Chambers and Rawlings, 1991). The rectal sacculation with fecal accumulation was observed. Physical and rectal examinations 15 months after surgery revealed normal finding. A skin incision is extended from the caudal border of the ischiatic tuberosity to the caudal aspect of the distal third of the left thigh. The muscle is cut at midbelly and reflected to cover both sides of the ventral herniated area. The distal end of the muscle flap is secured with the right internal obturator muscle. The lateral side of the flap is secured with the fascia lining the dorsal border of the ischiatic tuberosity.

Placement of prosthetic implants

Use of synthetic and biological materials for the correction of PH in dogs has been reported. The implant can be applied through either the perineal or abdominal approach. Clarke (1989) placed and secured a polypropylene mesh, the synthetic material, with the coccygeus muscle dorsally and laterally, sacrotuberous ligament laterally, tuber ischii and fascia of the internal obturator muscle ventrally, and external anal sphincter medially in seventeen dogs. Each suture was tied loosely and 2 long ends of each suture were secured with the mesh. Two long ends are used to appose the lateral and medial borders of the mesh with the adjacent tissue. Suture sinuses developed in two dogs 2 months postoperatively. The sinuses were associated with polypropylene suture and resolved after the sutures had been removed. The recurrence was found at the ventral side in only one dog. There was another report on using the polypropylene mesh in addition to the internal obturator transposition in 36 dogs with the recurrence and overall success rates of 12.5% and 80.5%, respectively (Szabo et al., 2007). Application of the polypropylene mesh is limited in case that the internal obturator muscle is weak and friable to hold the sutures. No recurrence of PH was found when the mesh was secured with the pelvic bone. The advantage of this technique is the strong support at the ventral side (Vnuk et al., 2006).

Use of a small sheet of porcine dermal collagen derived from dermal layer of pig skin for PH repair has been reported with a success rate of 59.3% in dogs (Frankland, 1986). The dermal layer is cut into 0.6 mm thickness, depilated by chemical solution, and immersed in enzyme bath to remove all non-collagen elements. Glutaraldehyde was used for slow rate of absorption. Before using the collagen sheet, sutures were preplaced dorsally from the external anal sphincter to the coccygeal muscle, and/or fascia adjacent to the base of the tail, and ventrally from the external anal sphincter to fascia and the internal obturator muscle. The sheet of porcine dermal collagen is cut to the appropriate size and secured with the preplaced sutures at the external anal sphincter, the coccygeal, and internal obturator muscles.

Use of porcine small intestinal submucosa (PSIS), a biological material, for repairing PH was compared with TIOM in relation to postoperative complications, biomechanical testing, and histological examination. There were no significant differences of postoperative complications, graft failure, anal displacement, and stiffness. However, the histological examination of the TIOM group at 2 weeks revealed inflammation, mineralization, and necrosis, which were not present in the PSIS group. Nevertheless, histological examination at 12 and 16 weeks did not show any differences in cell population and tissue characteristics between the 2 groups. This study suggests that PSIS can be used when the internal obturator muscle is friable or in recurred cases (Stoll et al., 2002).

Placement of autogenous grafts

According to Bongartz et al. (2005), an autogenous fascia lata graft (FLG) was harvested and stored in a sterile saline soaked sponge. The graft was sutured directly to the ischiourethralis ventromedially, periosteum of the ischium ventrally, ventral part of the levator ani muscle and caudal part of the external anal sphincture medially, and sacrotuberous ligament laterally. There was no recurrence during a mean follow –up of 5.8 months. Lameness was the minor complication and resolved spontaneously. The histopathological examination in 1 dog showed incorporation of FLG with the adjacent tissues without significant tissue reaction.

Use of tunica vaginalis in urethral defect repair

Tunica vaginalis is consisted of mesothelial cells and a connective tissue layer. The parietal layer of the tunica is attached to the inner surface of the scrotum while the visceral layer is in contact with the underlying capsule of the testis (Wrobel and Bergmann, 2006). There have been experimental studies on using tunica vaginalis as autologous, homologous and heterologous grafts. Calado et al. (2005) applied a tunica vaginalis graft on the dorsal surface of the urethral defect in rabbits. All rabbits could void urine spontaneously after surgery and retrograde urethrogram did not revealed either stricture or fistula. Inflammation degraded and finally disappeared with time after surgery. The mesothelial lining of the graft was gradually replaced by stratified epithelial lining of the native urethra. Leslie et al. (2009) used a tunica vaginalis graft and an internal preputial island flap as the onlay graft for urethroplasty in rabbit model. All rabbits could void urine spontaneously after surgery. No evidence of wound dehiscence was observed but 2 of 16 rabbits developed urethrocutaneous fistulae. Microscopic finding revealed good tissue integration and the tunica vaginalis mesothelium was gradually replaced by cells similar to those in the urothelial lining of the native urethra.

Use of tunica vaginalis in hernia repair

Lyophylized and glycerolized bovine parietal tunica vaginalis were used for repairing a full thickness abdominal wall defect (Hafeez et al., 2005). The effectiveness of the graft was compared with that of the expanded polytetrafluoroethylene (ePTFE) mycro mesh in a rat model. There was no significant difference in total mean values of healing tensile strength and breaking load. This bovine origin implants were gradually absorbed and replaced with recipient fibrous tissue, whereas the mesh implant was encapsulated by fibrous tissue and remained without marked changes throughout the study period. In addition, the successful use of fresh bovine tunica vaginalis for repairing umbilical hernia was observed in eight sheep (Abass, 2008). There was no sign of graft rejection and all, except one, were completely healed. The histological examination found invasion of dense fibrous connective tissue consisting of heavy bundles of collagen fibers, neovascularization, mononuclear inflammatory cells, and melanin deposition.

Use of tunica vaginalis in perineal hernia repair

Use of tunica vaginalis for PH repair has been reported only in one dog (Shigeo et al., 2004). The graft was inserted towards the perineum through the inguinal ring and the abdominal cavity. The patient had uneventful recovery with no recurrence or complication at 5 years after surgery.

Additional procedures

Colopexy is used fundamentally to repair severe rectal dilation or recurrent rectal prolapse. A midline celiotomy and left-sided paramedian abdominal wall incision are performed. The colon is pulled cranially and stay sutures are placed. A longitudinal incision is made through serosa layer on the anti-mesenteric border of the descending colon in the apposition to the proposed incision on the abdominal wall. Then, the two incisions were apposed with simple interrupted sutures (Bellenger and Canfeild, 2002).

Cystopexy is a supportive procedure for the treatment of bladder retroflexion (Hosgood et al., 1995). Cystopexy is temporarily currative procedure that can not solely prevent recurrent bladder retroflexion. Therefore, hernia correction is required. Cystopexy creates permanent adhesion between the bladder and right paramedian abdominal wall by simple interrupted sutures (Bellenger and Canfeild, 2002).

Complications

Wound infection after standard herniorrhaphy has been recorded at 13% (Weaver and Ommamegbe, 1981), 20% (Bellenger, 1980), and 26% (Burrows and Harvey, 1973). The most commonly identified organism is *Escherichia coli*. Others organisms occasionally found in wound infection include *Proteus*, *Staphylococcus*, *Klebsiella*, and *Bacteroides* species. Risk of infection can be reduced by minimal traumatic surgical technique. If wound infection occurs, the ventral stitches must be

removed to allow irrigation and drainage. Antibiotic therapy is based on bacterial culture and sensitivity result (Bellenger and Canfeild, 2002).

Fecal incontinence may result from decrease of the external anal sphincter function caused by damage of the pudendal nerve or caudal rectal nerve (Bellenger and Canfeild, 2002). Severity of the nerve trauma affects duration of functional recovery. Generally, permanent fecal incontinence results from bilateral nerve damage. Tenesmus may occur due to suturing through the rectal wall. It will resolve with time after removal of the suture.

Rectal prolapse is the common transient problem which responds to sedation. If the dog does not respond to sedation, temporary purse-string placement should be performed. In case of recurrent rectal prolapse, colopexy or colon resection may necessitate (Bellenger and Canfeild, 2002).

Urinary tract malfunctions may be found due to urinary bladder retroflaxion that can cause neurological injury. The clinical sign includes urinary incontinence which is commonly transient and normal bladder function can return within 1 week though incontinence may remain in some dogs (Bellenger and Canfeild, 2002).

Sciatic nerve paralysis caused by penetrating or entrapping the nerve during placing sutures craniolaterally around the sacrotuberous ligament. Nerve trauma causes temporary or permanent lameness, marked pain, and nonweight bearing. The stitches must be removed. Recovery may take several weeks to months and may not be completed (Bellenger and Canfeild, 2002).

จุฬาลงกรณ่มหาวิทยาลัย

Chapter III Materials and Methods

Animals

The animals enrolled in this study were 20 intact male dogs with PH that were not candidates of the standard herniorrhaphy because of marked thin or friable pelvic diaphragm muscles or a large hernial ring with massive herniated contents. The hernias occurred bilaterally and unilaterally in 5 and 15 dogs, respectively. All were surgical treated by the same surgeon at Small Animal Hospital, Faculty of Veterinary Science, Chulalongkorn University. Study protocol were reviewed and approved by Animal Care and Use Committee of Chulalongkorn University. Before surgery, the owners were informed about the technique and occasional postoperative complications and agreed to complete the follow-up evaluation. Signalment, clinical signs, duration and side of PH, and concurrent abnormalities were recorded. Complete blood count and serum chemistry were examined before anesthesia. The herniated organs, rectum, and prostate gland were examined radiographically and per rectum.

Equipments

- 1. Surgical instruments
- 2. Equipments and drugs for general and epidural anesthesia
- 3. Anesthetic machine
- 4. Indirect blood pressure measuring equipment
- 5. Pulseoximeter
- 6. ECG monitoring equipment
- 7. Radiographic machine
- 8. Equipments for pneumocolon radiography
- 9. Stethoscope
- 10.Photographic equipment

Materials and Methods

1. Anesthesia

The dogs had been physically examined before intramuscular premedication with acepromazine (Combistress[®], Phenix, Belgium) 0.02 mg/kg and morphine (Morphine sulfate injection, the Food and Drug Administration, Thailand) 0.4 mg/kg was given to dogs without heart diseases. Dogs with heart diseases or older than 7 years were premedicated with intramuscular midazolam (Domicum[®], Roche, France) 0.2 mg/kg and morphine 0.4 mg/kg. The animals were intubated and general anesthesia was induced to effect intravenously with propofol (1% Propofol[®] Emulsion, Fresenius Kabi, Austria). Anesthesia was maintained with isoflurane (Forane[®], ABBOTT, England) in oxygen and epidural bupivacaine (Marcain[®], AstraZeneca, Australia) 2 mg/kg and morphine 0.1 mg/kg. Enrofloxacin (Baytril[®], Bayer HealthCare LLC, USA) 5 mg/kg was administrated subcutaneously before surgery. Anesthetic depth, heart rates, respiratory rates, O₂ saturation, blood pressures, and electrocardiography were monitored every 5-15 minutes during surgery until complete recovery.

2. Radiography

Plain and contrast radiographs of the caudal abdomen and perineal area were taken to identify the herniated organs and concurrent abnormalities. For contrast radiographs, pneumocolon, a Foley catheter was inserted through the anus into the rectum and fixed in place with a purse-string suture and the catheter's balloon filled with normal saline solution (Fig. 1). Air, 10 ml/kg, was inflated into the rectum and colon lumen through the Foley tip set (Fig. 2). Radiographs were taken immediately after air at an appropriate volume had been inflated into the rectum and colon (Fig.3).

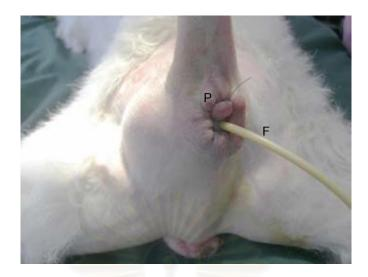

Figure 1. A Foley (F) inserted into the rectum and fixed in place with a purse-string suture (P) and the catheter's balloon filled with normal saline solution.

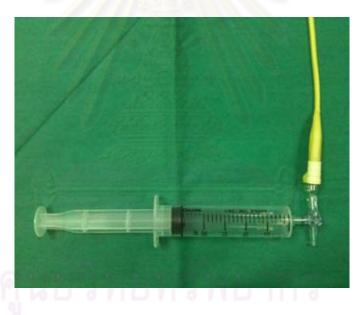

Figure 2. A Foley connected with a 3-way stop-cock attached to a syringe for air inflation.

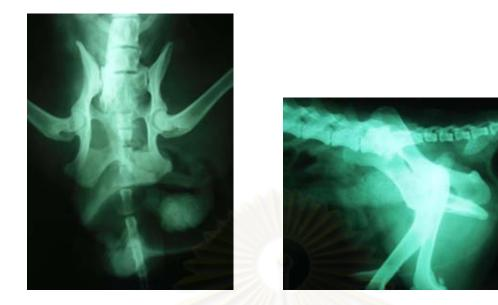

Figure 3. Ventrodorsal and lateral radiographs of the caudal abdomen taken immediately after air inflated into the rectum and colon.

Urethra was catheterized with care in case of retroflexed urinary bladder that partially or completely obstructed the urethra. In case that the catheterization was unsuccessful, perineal cystocentesis was performed to empty the urine.

3. Surgical procedures

3.1 Preparation of the surgical area

Skin at the prescrotal area, perineal area, and left caudal abdomen (in case of colopexy was indicated) was clipped and cleaned for surgery with chlohexidine, povidone iodine, and ethyl alcohol.

3.2 Castration and tunica vaginalis preparation

The dog was positioned in dorsal recumbency. The prescrotal area was draped and the scrotum was excluded from the surgical field. The scrotum was manipulated to displace the testicles to the prescrotal area. Skin and subcutaneous tissue were incised on the median raphe over the displaced testicles and one of the testicles was exteriorized. The fibrous attachment between the spermatic cord tunic and scrotum was incised. Fat and fascia were bluntly dissected free from the parietal tunic to maximally exteriorize the spermatic cord. The spermatic cord was clamped with the artery forceps to mark the ligature site where would be tied with the multifilament absorbable polyglactin 910 (Vicryl[™], Ethicon Inc., Belgium) suture. The spermatic cord was cut between the ligatures and another artery forceps. The cord was inspected for hemorrhage and placed back to the inguinal canal. The other testicle was brought out through the incision and removed as previously described. Tunica vaginalis sheet was harvested by cutting along the greater curvature and preserved in normal saline solution (normal saline solution, NSS, Plabottle[®], Otsuka, Thailand) (Fig. 4).

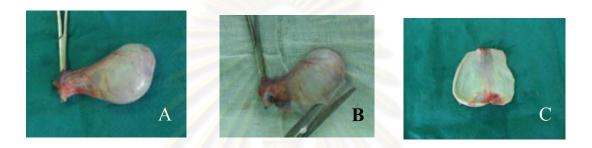

Figure 4. A) Testis with tunica vaginalis (TV) after castration. B) The TV was cut along the greater curvature. C) The harvested TV graft.

Unilateral testicular tumor in 2 dogs was removed and send to histopathological examination.

Subcutaneous tissue was sutured to reduce a dead space with 2/0-3/0 monofilament absorbable polydioxanone (PDS[™]II, Ethicon Inc., Belgium). Skin was closed with 2/0-3/0 monofilament non-absorbable polyamide (Dafilon[®], B/BRAUN, Germany)

3.3 Tunica vaginalis autotransplantation

The dog was positioned in sternal recumbency and the perineal area was draped. A dorsoventral skin incision was made over the hernia, extending from the lateral tail base down to the medial angle of the ischial tuberosity. The hernia sac was partially excised and the herniated organs were explored and returned to their normal location (Fig. 5). In case of prostatic cysts or abscesses, the prostatic size was reduced by aspiration of the fluid using needle and syringe (Fig. 6). The fluid from the diseased prostate was sent for bacterial culture and sensitivity test.

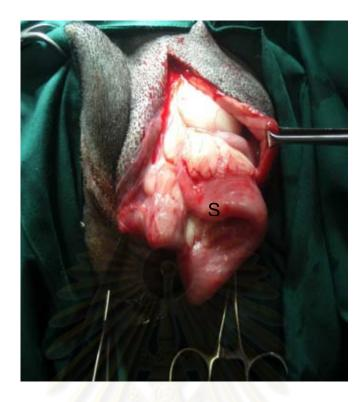

Figure 5. Herniated small intestine (S).

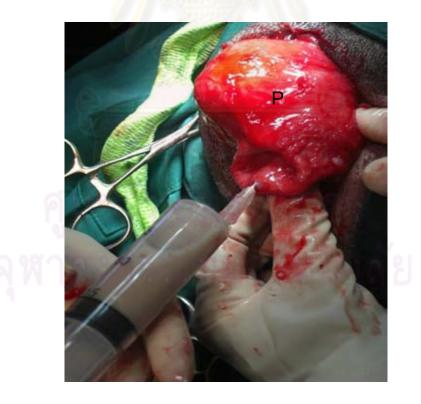

Figure 6. Aspiration of the prostatic abscess (P).

The internal pudendal artery, vein, and pudendal nerve were identified and avoided during suturing. The external anal sphincter, rectum, sacrotuberous ligament, coccygeal, internal obturator, and levator ani muscles were exposed. The harvested tunica vaginalis was inserted under the coccygeal muscle (Fig. 7).

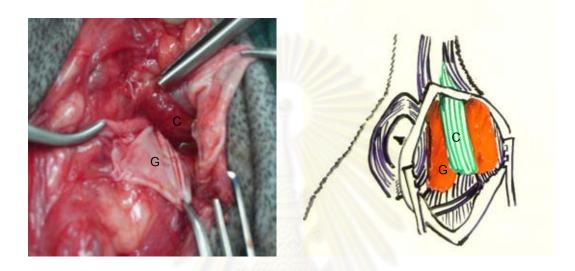

Figure 7. The tunica vaginalis graft (G) inserted under the coccygeal muscle (C).

Four to 5 simple interrupted sutures of 0 - 2/0 monofilament non-absorbable polypropylene material (ProleneTM, Ethicon Inc., Belgium) were preplaced to anchor the graft with the external anal sphincter, sacrotuberous ligament, and internal obturator muscle (Fig. 8). Then, the preplaced sutures were tied. Sterile normal saline solution was used for wound irrigation before closing. Tissue dead space was reduced by simple interrupted suture of 2/0-3/0 monofilament absorbable polydioxanone. The subcutaneous tissue was sutured using absorbable material of 2/0-3/0 polydioxanone. Skin was closed with 2/0-3/0 monofilament non-absorbable polyamide. perineal fat tumor in 1 dogs was removed and send to histopathological examination.

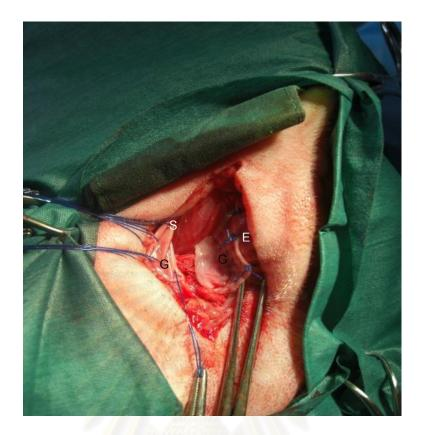

Figure 8. Four to 5 sutures anchoring the TV graft (G) with the sacrotuberous ligament (S) and external anal sphincter (E).

3.4 Transposition of the internal obturator muscle (TIOM)

In case of very weak pelvic diaphragm and the hernia ring extendto the ventral of the anus, TIOM was additionally performed. The internal obturator muscle was incised along the dorsocaudal border of the ischial tuberosity and elevated subperiosteally as cranial as the caudal limit of the obturator foramen. Two to four simple interrupted sutures were preplaced between the internal obturator muscle and ventral rim of the TV graft. One suture was preplaced through the caudal portion of the external anal sphincter, ventromedial rim of the TV graft, and internal obturator muscle. One suture was preplaced through the sacrotuⁱberous ligament, internal obturator muscle. Sterile normal saline solution was used for wound irrigation before closing. Tissue dead space was reduced by simple interrupted suture of 2/0-3/0 monofilament absorbable

polydioxanone. The subcutaneous tissue was sutured using absorbable material of 2/0-3/0 polydioxanone. Skin was closed with 2/0-3/0

monofilament non-absorbable polyamide. Contrast radiographs were taken postoperatively to examine rectal conformation.

3.5 Colopexy

Colopexy (Bellenger and Canfield, 2002) was indicated in case of a very large PH, massive bowel herniation, recurrence, or rectal prolapse. A midline celiotomy through a left-sided paramedian abdominal wall incision was made. The descending colon was pulled cranially to reduce rectal deviation or prolapse. Two stay sutures of 2/0 monofilament absorbable polydioxanone were placed at the rectum. An incision was made longitudinally along the antimesenteric border between the stay sutures through the seromuscular layer of the colonic wall. Another incision was made on the left abdominal wall at the position approximate to the incision on the rectum. Edges of the incision at the colon and abdominal wall were apposed with 3 to 4 simple interrupted sutures of 2/0 or 3/0 monofilament non-absorbable material (nylon or Simple interrupted sutures of 2/0-3/0 monofilament absorbable polypropylene). polydioxanone were applied to close the muscle sheath. Tissue dead space was reduced by simple interrupted suture of 2/0-3/0 monofilament absorbable polydioxanone. The subcutaneous tissue was sutured by subcuticular pattern of absorbable material of 2/0-3/0 polydioxanone while skin was closed by simple interrupted pattern of 2/0-3/0 monofilament non-absorbable polyamide.

3.6 Cystopexy

Cystopexy (Gilley et al., 2003) was performed through the same incision of colopexy. A stay suture of 3/0 monofilament nonabsorbable material (nylon or polypropylene) was placed at the apex and cranial traction on the bladder was applied until the bladder was located in the normal position. The areas to be sutured on serosa of the ventral wall of the urinary bladder and on the peritoneum at the right side of the abdominal wall were lightly abraded with gauze sponge. Partial thickness suturing of the bladder wall with simple interrupted sutures of 2/0-3/0 monofilament non-absorbable polypolypropylene was applie

4. Postoperative management

The animals received enrofloxacin 5 mg/kg for 7 days and tramadol 4 mg/kg for 5 days. Wound was cleaned and observed for swelling, seroma, dehiscence, hematoma, and infection. Defecation was subjectively assessed as normal or tenesmus by the dog owners. In case of no complications, stitches were removed at day 10 after surgery.

5. Monitoring period

The follow-up was made by telephone call every 2 to 4 weeks. The questionnaire was used as a tool of collecting the data. In case of prostatic cyst or abscess, ultrasound was performed to confirm and guide prostatocentesis. The dogs were evaluated every 2-4 weeks depending on severity of the concurrent abnormalities. Radiographs and contrast radiography were indicated in the case that rectal disorder or defecation difficulty remained.

Data Collection and Analysis

1. Blood profiles

Blood was collected for complete blood count, blood chemistry (alanine aminotransferase or SGPT, alkaline phosphatase or ALP, blood urea nitrogen, and creatinine), and blood parasite investigation before surgery.

2. Clinical signs

Clinical signs including depression, vomiting, diarrhea, anorexia, abnormal defecation, abnormal urination, duration of disease, hernia side, and herniated organs, were recorded.

3. Plain and contrast radiographs

Plain and contrast radiographs were taken before surgery for herniated organ and concurrent rectal disease investigation.

4. Surgical procedure and time

Surgical procedure, tunica vaginalis autografting with or without transposition of internal obturator muscle, and time spending in all dogs were recorded.

5. Bacterial culture and sensitivity test

In dogs with prostatic cyst or abscess, the aspirated fluid or pus was sent for bacterial culture and sensitivity test.

6. Tissue collection and histopathological examination

For the perineal and testicular mass, the removed mass was preserved in 10% formalin for histopathological examination.

7. Graft collection and histopathological examination

Tunica vaginalis graft was collected from the recurred case and preserved in 10% formalin for histopathological examination.

8. Recurrence and complications

Recurrence rate and complications including wound infection, fecal incontinence, tenesmus, rectal prolapse, and sciatic nerve paralysis, were recorded.

9. Statistic analysis

Descriptive statistic was used for analyzing the result in relation to signalment, clinical signs, blood parameters between the dogs with and without urinary bladder retroflexion and between the dogs with and without prostatomegaly, radiographic findings (including rectal abnormalities), surgical time, success rate, recurrence rate, defecation and urination problems after surgery, and other complications.

ศูนย์วิทยทรัพยากร จุฬาลงกรณ์มหาวิทยาลัย

Chapter IV Results

Signalment

Twenty intact male dogs were 8 mixed-breed dogs, 5 Shih Tzus, 4 Poodles, 2 Cocker spaniels, and 1 Yorkshire Terrier (Table 1). Means (±SD) of animal age and body weight were 9.45 (±2.40) years (range, 5-13 years) and 8.59 (±4.55) kg (range, 2.6-18.30 kg), respectively. Mean (±SD) duration of herniation was 4.13 (±3.36) months (range, 1-12 months).

Clinical signs

Clinical signs included perineal swelling (20/20), depression (4/20), anorexia (7/20), vomiting (2/20), abdominal clamp (3/20), urination problems (6/20), and defecation problems (19/20) (Figure 9, Table 1). Six dogs with the urination problems were 6 of 7 dogs with the retroflexed urinary bladder. The defecation problems included tenesmus (14/20), dyschezia (2/20), hematochezia (1/20), and defecation difficulty (4/20).

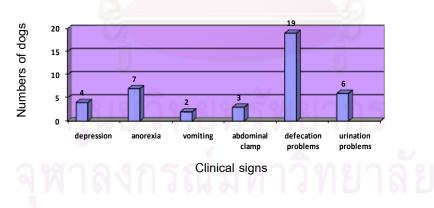

Figure 9. Numbers of the dogs showing various clinical signs

Dog	Breed	Age	Body	General clinical signs	Defecation	Urination	Prostatic diseases	Other concurrent
No.		(years)	weight					diseases
			(kg)					
1	Mixed	11	14.7	None	Tenesmus	None	Prostatomegaly	Tumor of perineal fat
							(Prostatic cyst)	(liposarcoma)
2	Mixed	10	4.85	Depression, anorexia	Tenesmus, dyschezia, and	Dysuria and tenesmus	None	None
					constipation			
3	Mixed	12	6.75	None	Tenesmus	Hematuria, dysuria, and	Prostatomegaly	None
						tenesmus	(Prostatic abscess)	
4	Shih tzu	5	6.80	None	Hematochezia	None	Prostatomegaly	None
5	Mixed	5	12.5	None	Tenesmus	None	None	None
6	Poodle	10	6.55	Anorexia, vomiting	Tenesmus	None	None	None
7	Mixed	9	15.7	None	Strain and soft feces	None	None	None
8	Mixed	13	6.90	None	Strain	None	None	Rt. Testicular tumor
								(seminoma)
9	Poodle	10	9.50	Depression, anorexia	Tenesmus	Hematuria	None	None
10	Mixed	11	6.55	None	Strain	None	None	None

Table 1. Signalment, clinical signs, and concurrent diseases

จุฬาลงกรณ์มหาวิทยาลัย

Dog No.	Breed	Age (years)	Body weight (kg)	General clinical signs	Defecation	Urination	Prostatic diseases	Other concurrent diseases
11	Cocker	8	18.3	None	Strain	None	None	Lt. testicular tumor
	spaniel							(Intratubular
								seminoma)
12	Shih tzu	6	6.15	None	Tenesmus and constipation	None	None	None
13	Shih tzu	8	4.05	Vomiting	Tenesmus and constipation	None	Mild prostatomegaly	None
14	Mixed	10	16.4	Mild abdominal clamp	Tenesmus and constipation	None	Mild prostatomegaly	None
15	Yorkshire	12	2.60	Mild anorexia	None	None	Mild prostatomegaly	None
	terrier							
16	Shih tzu	9	5.15	Depression, anorexia, mild	Tenesmus and dyschezia	Tenesmus	Moderate- severe	None
				abdominal clamp			prostatomegaly	
17	Cocker	13	10.75	Depression, anorexia,	Tenesmus and constipation	Tenesmus	Mild prostatomegaly	None
	spaniel			abdominal clamp				
18	Poodle	11	5.15	None	Tenesmus and constipation	None	None	None
19	Poodle	7	6.85	Mild anorexia	Tenesmus and constipation	Dysuria	None	None
20	Shih tzu	9	5.60	None	None	None	Prostatomegaly	None
							(Prostatic cyst)	

 Table 1. Signalment, clinical signs, and concurrent diseases (continue)

Laboratory findings

Complete blood count and serum chemistry were preoperatively evaluated in all dogs (Table 2 and 3). The laboratory result revealed leukocytosis, thrombocytopenia, anemia, azotemia, elevated SGPT, and elevated ALP in 9, 8, 4, 3, 3, and 2 dogs, respectively. The 9 dogs (dogs 2, 3, 4, 6, 8, 9, 11, 12, and 19) with leukocytosis were 1 dog (dogs 3) with both UB retroflexion and prostatomegaly, 3 dogs (dogs 2, 9, and 19) with UB retroflexion, 1 dog (dog 4) with prostatomegaly, and 4 dogs (dogs 6, 8, 11, and 12) with neither UB retroflexion nor prostatomegaly. Azotemia was found in 6 dogs (dogs 1, 8, 9, 10, 17, and 19) in which 3 (dogs 1, 9, and 17) had an increased creatinine. Of the latter 3 dogs, 1 each had only UB retroflexion (dog 9), only prostatomegaly (dog 1), and both UB retroflexion and prostatomegaly (dog 17.)

Table 2. Number of dogs with and without urinary bladder (UB) retroflexion and with andwithout prostatomegaly associated with perineal hernia that had increasedpreoperative blood urea nitrogen (BUN), creatinine, and WBC.

Parameters	Of 7 dogs with	Of 13 dogs	Of 9 dogs with	Of 11 dogs
(normal range)	UB retroflexion	without UB	prostatomegaly	without
	(dogs)	retroflexion	(dogs)	prostatomegaly
		(dogs)		(dogs)
Increased BUN	3 (dogs 9, 17, and	2 (dogs 1 and 10)	2 (dogs 1 and 17)	3 (dogs 8, 9, and 19)
(6-27mg%)	19)	(NR 1 dog)		(NR 1 dog)
Increased creatinine	2 (dogs 9 and 17)	1 (dog 1)	2 (dogs 1 and 17)	1 (dog 9)
(0.62-1.64 mg%)				
Increased WBC	4 (dogs 2, 3, 9,	5 (dogs 4, 6, 8, 11,	2 (dogs 3 and 4)	7 (dogs 2, 6, 8, 9,
(6,000-17,000 per μl)	and 19)	and 12)	เยาลย	11, 12, and 19)

NR - no report

Dog	RBC	HCT	Hb	PLT	WBC	Neu	Band	Eo	Lym	Mono	SGPT	ALP	BUN	CR	Blood
No.	(x10 ⁶ per µl)	(%)	(g/dl)	(per µl)	(per µl)	(per µl)	(per µl)	(per µl)	(per µl)	(per µl)	(Unit)	(Unit)	(mg%)	(mg%)	parasite
1	7	53	18	236000	9000	6750	90	720	1260	180	102	44	50	2.0	NF
2	4	25	9.1	440000	23000	NR	NR	NR	NR	NR	199	114	16	0.9	NF
3	6	50	17	191000	18000	14400	180	1260	1620	540	34	42	11	0.6	NF
4	7	50	17	88000	26800	1795 <mark>6</mark>	268	804	6164	1608	34	40	18	0.8	NF
5	7	58	18	268000	9400	6 <mark>5</mark> 80	0	658	1692	470	14	51	15	1.1	NF
6	7.2	55	18.6	385000	18600	1469 <mark>4</mark>	744	936	1302	744	76	82	23	0.8	NF
7	6	44	15	224000	10200	8058	204	0	1632	306	36	60	10	1.4	NF
8	6	46	15	130000	17600	10912	0	3520	2640	528	75	100	18	0.7	NF
9	6.6	53	18	228000	20000	NR	NR	NR	NR	NR	57	159	62	4.3	NF
10	6.7	48	16	221000	10000	7700	0	0	2000	300	180	30	42	1.2	NF
11	4.9	33	11.8	134000	21200	15264	0	848	4876	212	36	NR	NR	1.1	NF
12	6	42	14	463000	17500	NR	NR	NR	NR	NR	88	92	16	0.5	NF
13	5.6	39	12	415000	7400	4662	0	888	1480	370	40	33	15	0.6	NF
14	5.4	43	14	178000	15200	8816	0	0	5168	1216	34	40	15	1	NF
15	7.6	51	17	333000	8100	5832	81	144	1620	405	56	20	16	0.6	NF
16	8.8	49	17.2	293000	6200	2604	0	0	3038	558	3	821	16	0.6	NF
17	3.4	24	8	153000	16800	14280	1008	672	504	336	28	46	86	2.4	NF
18	7.5	48	16	156000	8100	5265	0	162	2349	324	25	793	22	0.6	NF
19	6	39	12	48000	22400	13440	0	3360	4704	896	46	70	36	0.8	NF
20	8.2	51	18.1	260000	10800	8208	0	0	1296	1296	149	54	22	0.7	NF

 Table 3. Preoperative complete blood count and blood chemistry

งุฬาลงกรณมหาวิทยาลัย

NR - no report, NF - not found

Radiographic findings

Survey radiographs were taken preoperatively in all dogs to evaluate the herniated organs and concurrent abnormalities. The herniated organs consisted of rectum (17/20, 85%), small intestine (3/20, 15%), urinary bladder (7/20, 35%) and prostate gland (2/20, 10%). Rectal deviation, dilation, and sacculation were found in 13, 8, and 5 dogs, respectively. Prostatomegaly was detected in 9 dogs (45%) (Table 1).

Surgical procedures

Unilateral hernia occurred in 15 dogs (Table 4) (dogs 1, 4, 5, 6, 8, 9, 10, 11, 12, 14, 15, 17, 18, 19, and 20). Herniorrhaphy used tunica vaginalis autografting (TVG) in 10 dogs (dogs 1, 4, 5, 6, 8, 9, 10, 12, 14, and 15), TVG plus TIOM in 3 dogs (dogs 11, 19 and 21), and TVG plus colopexy and cystopexy in 2 dogs (dogs 17 and 19) (Figure 10). Bilateral hernias occurred in 5 dogs (dogs 2, 3, 7, 13, and 16). TVG was used on both sides in 2 dog (dogs 2 and 13) while TVG together with TIOM was used on both sides in 1 dog (dog 7). One dog (dog 3) received TVG on one side and standard herniorrhaphy on the other side. The last dog (dog 16) received TVG on one side and none on the other side. Mean (±SD) of the surgical time of TVG, excluding the dog with perineal tumor, was 63.8 (±21.5) minutes (range, 30-110 minutes) and mean (±SD) of the surgical time of TVG plus (range, 55-100 minutes). Prostatocentesis was performed in 1 dog (dog 3) with prostatic abscess to reduce prostate size.

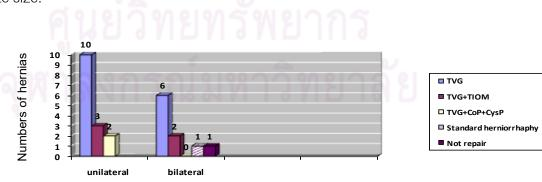

Types of hernia

Figure 10. Surgical procedures used for unilateral and bilateral PH repairs.

Follow-up evaluation

Dog 8 died 2 and a half months after the unilateral PH corrected solely by the tunica vaginalis autografting. This dog was one of the two dogs having the testicular tumor. Cause of death did not relate with the surgical treatment and the hernia did not recur. This dog was excluded leaving 19 dogs and 22 hernias for data analysis. The mean follow-up time was 8.51 (±3.61) months. The follow-up time of more than 12, 6, and 3 were from 5, 10, and 4 dogs, respectively.

Success of the tunica vaginalis autografting was observed in 15 of 17 PH (88.23%) repaired by the autografting alone and 5 of 5 PH (100%) receiving the autografting in conjunction with TIOM. Recurrence was found in 2 of 17 PH (11.77%) receiving the autografting alone and none of 5 PH (0%) receiving the autografting together with TIOM. The PH recurred at the ventral perineum in dog 2 receiving only the autografting at 10 days and in dog 19 receiving the autografting and colopexy at 2 months after surgery (Table 5). Clinical signs started from mild difficult defecation, straining, and then reherniation. The herniated organs were the urinary bladder and prostate gland in dog 2 and only the urinary bladder in dog 19. Both dogs had dysuria and urinary incontinence. The surgical treatment of the recurred PH in dog 2 was performed 3 weeks after the first repair. The pelvic diaphragm muscles were markedly thin and biting of the stitches securing the graft with the internal obturator muscle was observed. The graft was resutured in place after tissue at the apposing area between the graft and the adjacent tissues had been biopsied for histopathological examination. Two and a half months later, the hernia recurred with herniation of the urinary bladder, small intestine, and rectum. Rectal examination found moderate dilation of the caudal rectum. Colopexy, cystopexy, and vasopexy were performed at the 3rd repair. The reherniation occurred and utilization of a polypropylene mesh was planned for the fourth repair. However, the dog's owner refused the treatment plan because the animal could defecate and needed periodic enemas. In dog 19, the second surgery was performed 3 weeks after the recurrence. Biting of the stitches securing the graft with the internal obturator muscle was observed. The tissue at the apposing area between the graft and the adjacent structure had been biopsied for histopathological examination before the graft was resultured in place. The dog had normal urination and defecation afterwards.

Rectal abnormalities were diagnosed from negative contrast colonography (pneumocolon) at pre- and postoperation (Figure 11 and 12). Preoperative radiographs revealed rectal prolapse, deviation, dilation, and sacculation in 1, 13, 8, and 5 dogs, respectively (Figure 13). These occurred as single abnormality or in combination. Immediate postoperative radiographs revealed 8 sides of rectal dilation (with marked improved in 2 sides, slight improved in 1 side, and still dilated in 5 sides) and 5 sides of rectal sacculation (all improved)(Table 5). The dogs with rectal deviation or rectal prolapse were resolved postoperatively. Ten days after surgery, 15 dogs had no defecation difficulty, dyschezia, or tenesmus while 4 dogs had mild defecation difficulty. However, at 3 months after surgery, there was only 1 dog with mild defecation difficulty.

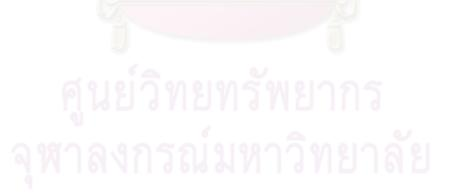

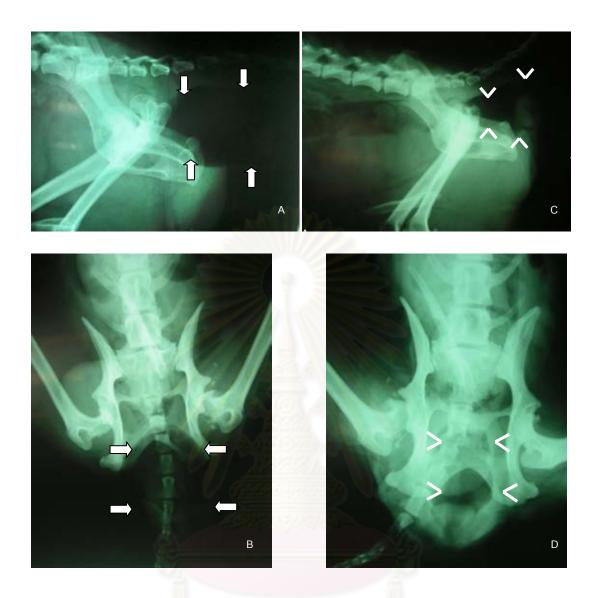

Figure 11. A. and B., Preoperative left lateral and ventrodorsal abdominal contrast radiographs showed rectal dilation (white arrows). C. and D., Immediate postoperative left lateral and ventrodorsal abdominal contrast radiographs showed improvement of rectal alignment and decrease in rectal size (arrow heads).

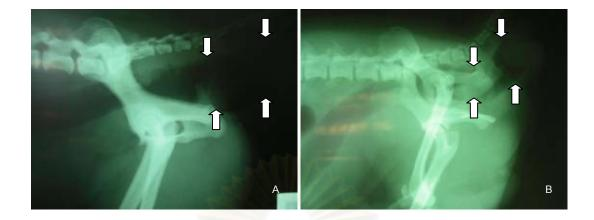

Figure 12. A., Preoperative left lateral contrast radiograph showed rectal deviation.B., Immediate postoperative left lateral contrast radiograph showed an improvement of rectal alignment (white arrows).

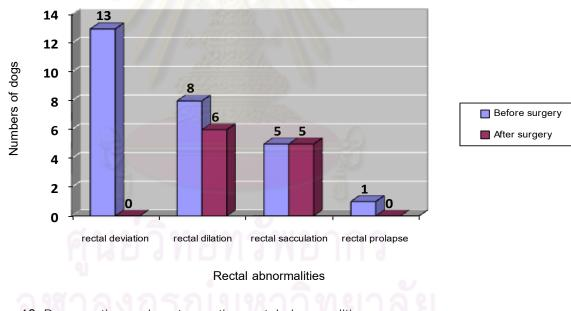

Figure 13. Preoperative and postoperative rectal abnormalities.

Dog	Side of hernia	Herniated organs	Duration of	Surgical procedure	TVG time	
No.			hernia (months)		(minutes)	
1	Left	Rectum,fat	7	TVG +perineal tumor	165	
				removal		
2	Both	Rt: small bowel, rectum	8	Rt: TVG	Rt: 75	
		Lt: UB, small bowel, rectum		Lt: TVG	Lt: 60	
3	Both	Rt: UB, PG	3	Rt: STD	Rt: 50	
		Lt: small bowel, rectum		Lt: TVG	Lt: 70	
4	Right	Rectum	1.5	TVG	75	
5	Left	Rectum	5	TVG	105	
6	Left	Rectum	2.5	TVG	110	
7	Both	Rt: retum	6	Rt: TVG+TIOM	Rt: 55	
		Lt: fat		Lt: TVG+TIOM	Lt: 55	
8	Right	Rectum	1	TVG	65	
9	Right	Rectum, U <mark>B</mark>	2	TVG	75	
10	Left	Rectum	2.5	TVG	55	
11	Right	Rectum, fat	12	TVG+TIOM	100	
12	Right	Rectum	1	TVG	70	
13	Both	Rt: PG	5	Rt: TVG	Rt: 35	
		Lt: rectum		Lt: TVG	Lt: 30	
14	Right	Rectum	1	TVG	65	
15	Right	UB	2	TVG	45	
16	Both	Rt: fat	12	Rt: TVG	40	
		Lt: UB, rectum		Lt: not repaired		
17	Right	UB	2	TVG+ CoP+CysP	55	
18	Left	Rectum	3	TVG+TIOM	80	
19	Right	UB	2	TVG+ CoP+CysP	55	
20	Right	Rectum	4	TVG+TIOM	90	

Table 4. Description of hernias and surgical procedures

Rt - right side, Lt - left side, PG - Prostate gland, UB - Urinary bladder, TVG - Tunica vaginalis autografting, STD - Standard herniorrhaphy, TIOM - Transposition of the internal obturator muscle, CoP - Colopexy, CysP - Cystopexy

Dog	Preoperative rectal abnormalities	Postoperative rectal abnormalities	Preoperative defecation	Postoperative d	efecation pattern	PH repair result
No.			patttern	10days	3 months	
1	Deviation and sacculation	Resolved deviation	Tenesmus	Normal	Normal	Cured
		Improved sacculation				
2	Deviation and dilation	Resolved deviation	Tenesmus, dyschezia	Mild difficulty	Mild difficulty	Recurred 10 days afte
		Remained dilation				surgery
3	Deviation and sacculation (Rt)	Resolved deviation	Tenesmus	Normal	Normal	Cured
		Improved sacculaiton				
4	Deviation and sacculation	Resolved deviation	Hematochezia	Normal	Normal	Cured
		Improved sacculaiton				
5	Sacculation	Improved sacculaiton	Tenesmus	Normal	Normal	Cured
6	Dilation (Lt>>>Rt)	Markedly Improved dilation	Tenesmus	Normal	Normal	Cured
7	Deviation (Rt)	Resolved	Difficult	Normal	Normal	Cured
8	Sacculation	Improved sacculaiton	Difficult	Normal	Normal	Death 2.5 months afte
						surgery
9	Deviation, dilation, and prolapse	Resolved deviation and prolapse	Tenesmus	Normal	Normal	Cured
		Remained dilation				
10	Deviation	Resolved	Difficult	Normal	Normal	Cured

 Table 5. Preoperative and postoperative radiographic findings of the rectum and defecation pattern.

จุฬาลงกรณ์มหาวิทยาลัย

Dog	Preoperative rectal abnormalities	Postoperative rectal abnormalities	Preoperative defecation	Postoperative de	fecation pattern	PH repair result	
No.			patttern	10days	3 months	_	
11	Deviation	Resolved	Difficult	Mild difficulty	Normal	Cured	
12	Deviation	Resolved	Tenesmus	Normal	Normal	Cured	
13	Deviation and dilation	Resolved deviation	Tenesmus	Normal	Normal	Cured	
		Improved dilation					
14	Dilation	Remained dilation	Tenesmus	Mild difficulty	Normal	Cured	
15	None	-	None	-		Cured	
16	Deviation	Resolved	Tenesmus, dyschezia	Normal	Normal	Cured	
17	Dilation	Markedly improved dilation	Tenesmus	Normal	Normal	Cured	
18	Deviation and mild dilation	Resolved deviation	Tenesmus	Normal	Normal	Cured	
		Remained dilation					
19	Dilation	Remained dilation	Tenesmus	Mild difficulty	Normal	Recurred 2 months after	
						surgery	
20	Deviation	Resolved	Normal	Normal	Normal	Cured	

Table 5. Preoperative and postoperative radiographic findings of the rectum and defecation pattern. (continue)

ศูนย์วิทยทรัพยากร เหาลงกรณ์มหาวิทยาลัย

Postoperative complications

The complications included wound infection, would dehiscence, sciatic nerve paralysis, and rectal prolapse. Wound infection in 3 dogs (dogs 8, 11, and 20) and wound dehiscence in 2 dogs (dogs 8 and 11) were observed. The bacterial culture from dog 11 found β -haemolytic Streptococcus spp. and Klebsiella spp. which were susceptible to amikacin, amoxicillin/clavulanic acid, and cephazolin. Non-haemolytic Streptococcus spp. and Pseudomonas aeruginosa were found in the bacterial culture from dog 20 and were susceptible to amikacin and enrofloxacin. Lameness occurred in 2 dogs (dogs 2 and 15) and resolved after removal of the sutures entrapping the sciatic nerve in dog 2. No correction was done in dog 15 according to the owner request. Rectal prolapse occurred temporarily in 1 dog during recovery period and disappeared after receiving the sedative and analgesic drugs.

Tissue collection and histopathological examination

Tumor of perineal fat was found in dog 1 and testicular masses in 2 dogs (dogs 8 and 11). The histopathological examination of the tumor of perineal fat revealed liposarcoma. Seminoma was found in 1 of the testicular masses and intratubular seminoma in the other.

Graft collection and histopathological examination

Graft biopsied from dog 2 at 3 weeks after the first herniorrhaphy had mild Zenker's degeneration and regeneration. The graft was viable and neovascularizated (Figure 14). There was regeneration of the mesenchymal cells which was the native cells of visceral layer of the tunica vaginalis. There was a subacute inflammation with accumulation of neutrophils, pus cells, and macrophages in the soft tissue surrounding the graft. Multifocal hemorrhage was also observed in the graft (Figure 15). Histopathological examination of the graft retrieved from dog 19 at 2 months and 3 weeks after first herniorrhaphy showed fibrous hypertrophy and disorderly collagen synthesis. There was regeneration of mesenchymal cells of visceral layer of the tunica

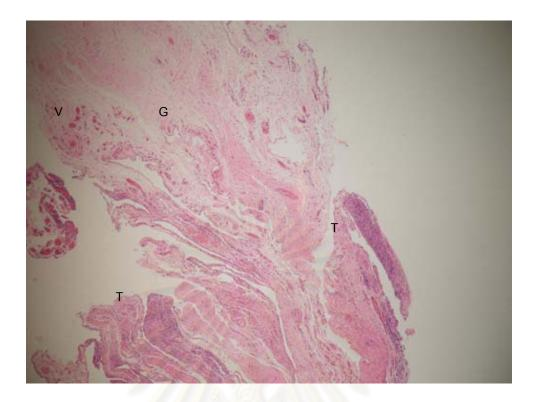

Figure 14. The histopathological findings of the graft biopsied from dog 2. The apposing area between the tunica vaginalis graft (G) and the adjacent tissue (T). Neovascularization (V).

vaginalis. Neovascularization was found in the graft and the adjacent tissue (Figure 16). The graft was viable and sign of graft rejection was not found.

ศูนย์วิทยทรัพยากร จุฬาลงกรณ์มหาวิทยาลัย

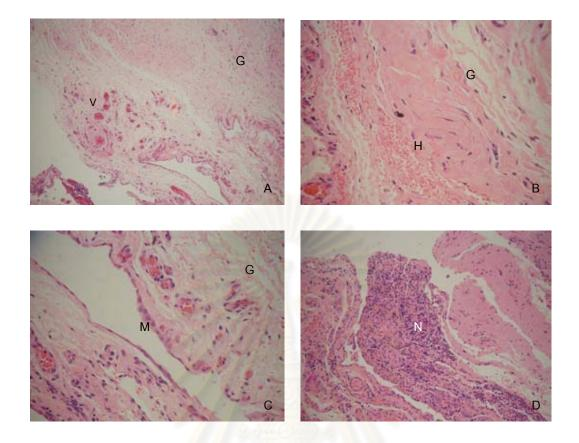

Figure 15. The histopathological findings of the graft biopsied from dog 2. A and B.Neovasculalization (V) and hemorrhage (H) in the tunica vaginalis graft (G).C. Regenerated mesothelial cells (M). D. Accumulation of neutrophils (N) throughout the soft tissue adjacent to the tunica vaginalis graft.

ศูนย์วิทยทรัพยากร จุฬาลงกรณ์มหาวิทยาลัย

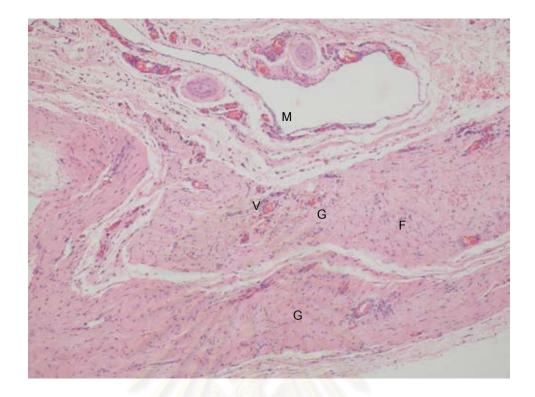

Figure 16. The histopathological findings of the graft biopsied from dog 19. Fibrous hypertrophy and collagen synthesis (F), regeneration of mesothelial cells (M), and neovascularization (V) in the tunica vaginalis graft (G)



Chapter V Conclusion, Discussion, Comment

Conclusion

This study was designed to use the tunica vaginalis as an autograft for repairing perineal hernia (PH) in 20 intact male dogs which were presented at Surgery Unit of the Small Animal Hospital, Faculty of Veterinary Science, Chulalongkorn University. Fifteen dogs had unilateral PH and 5 had bilateral PH. There were 23 hernias receiving the tunica vaginalis autografting. Before the PH repair, all dogs were castrated and the tunica vaginalis was harvested. The autografting alone was used for repairing 18 hernias whose hernial rings did not extend to ventral of the anus. For 5 hernias with a very large hernial ring or the ring extended to ventral of the anus, transposition of the internal obturator muscle (TIOM) was additionally applied. One dog died 2 and a half months after surgery and was excluded leaving 19 dogs with 22 PH for data analysis. The postoperative follow-up of 8.51 (±3.61) months found reherniation in 2 dogs receiving only the autografting, giving a success rate of 88.23% and a recurrence rate of 11.77%. The success rate of the autografting combined with TIOM was 100% in 5 hernias. The 2 recurred hernias were repaired and the grafts were biopsied for histopathological examination at the second repair. The graft biopsied at 3 weeks after the first repair had neovascularization, regeneration of the mesenchymal cells, and subacute inflammation. The graft retrieved from another dog at 2 months and 3 weeks after the first repair had neovascularization, regeneration of the mesenchymal cells, and synthesis of collagen. Both grafts were viable and no sign of graft rejection was observed. Postoperative complications were wound infection (3/19, 15.8%), wound dehiscence (2/19, 10.5%), and temporary sciatic nerve paresis (2/19, 10.5%). At 3 months after surgery, 18 dogs (94.74%) had normal defecation while 1 dog (5.26%) still had mild defecation difficulty. In conclusion, tunica vaginalis autografting is suitable for repairing the hernia with large hernial ring or weak pelvic diaphragm muscles that is not a candidate of the standard herniorrhaphy or transposition of the internal obturator muscle. The autografting in conjunction with the transposition of the internal obturator muscle provide a better result of perineal herniorrhaphy.

Discussion

This study has shown the efficacy of the tunica vaginalis autografting for repairing the perineal hernia with large hernial ring or weak pelvic diaphragm muscles which were not candidates of the standard herniorrhaphy and transposition of the internal obturator muscle (TIOM). Thirty five intact male dogs with PH were presented at the Small Animal Hospital, Faculty of Veterinary Science, Chulalongkorn University during August 2009-June 2010. According to the criteria for inclusion of the cases and the death of 1 dog, 22 hernias in 19 dogs were included in this study and repaired by the autografting with and without TIOM. Mean of the follow-up time was 8.51 months. The success rate of 88.23% and the recurrence rate of 11.77% were found in PH repaired by the autografting alone. When used with TIOM, the success rate was 100%.

The recurrence rates of PH after standard herniorrhaphy have been reported at 10% (Petit, 1962), 15.4% (Bellenger, 1980), 27% (Vnuk et al., 2008), and 46% (Burrows and Harvey, 1973). Recurrence of PH may be due to excessive suture tension at the ventral area of the pelvic diaphragm (Vnuk et al., 2008). TIOM is the alternative technique for a better support of the weak area of the ventral pelvic diaphragm. Recurrence rates after TIOM of 2.4% (Hardie et al., 1983), 5% (Sjollema and Sluijs, 1989), 11% (Vnuk et al., 2008), and 18.75% (Orsher, 1986) have been reported. Comparing with those reports using TIOM, the autografting had higher recurrence rate than TIOM. According to the case inclusion criteria, the hernias of this study were those with large hernial ring or weak pelvic diaphragm muscles which could not be corrected by the standard herniorrhaphy and TIOM. Therefore, our cases might be more complicated than those in the reports using TIOM, resulting in a higher recurrence rate and higher than 8.3% of PH repair using the polypropylene mesh (Clarke, 1989). Importantly, when the autografting was used with TIOM in 5 hernias, no recurrence was found while use of the polypropylene mesh in addition to TIOM found 12.5% recurrence

(Szabo et al., 2007). Therefore, use of TIOM with the tunica vaginalis autografting provide the result better than the use of the autografting alone.

The recurrence of herniation after surgical repair has many contributing factors such as follow-up time, variation of surgeon competency, effect of castration, and repeated herniorrhaphy. During 6-12 months after surgery, the hernia recurred in 8-18% of cases (Burrows and Harvey, 1973; Harvey, 1977; Hosgood, 1995). The increased recurrence rate to 25% was observed with the follow-up lasting more than 1 year (Harvey, 1977) and 50% (Burrows and Harvey, 1973) of cases experienced repeated herniation. The recurrence, when postoperative follow-up time more than 1 year, may be associated with continued deterioration of perineal tissue rather than technical factor (Bellenger and Canfield, 2002). The recurrence was significantly higher when herniorrhaphy was performed by less experience surgeons in some studies (Burrows and Harvey, 1973; Orsher and Johnston, 1985) but not in another (Weaver and Omamegbe, 1981). Recurrence risk of PH in noncastrated dogs is 2-2.7 times greater than in castrated dogs (Hayes et al., 1978; Hosgood et al., 1995). Pooled data from four publications (Bellenger, 1980; Burrows and Harvey, 1973; Harvey, 1977; Hayes et al., 1978) showed that castration reduced the recurrence subsequent to perineal herniorrhaphy from 43% to 23%. However, in the unilateral PH, castration had no effect on the rate of herniation on the contralateral side (Burrows and Harvey, 1973). The higher number of herniorrhaphy may increase risk of the recurrence.

The reherniations in this study were observed in 1 bilateral-PH dog and 1 unilateral-PH dog. In the dog with bilateral PH, the hernia recurred unilaterally on the operated side. Cause of the reherniation may be associated with muscle atrophy or friable pelvic diaphragm muscles secondary to aging and long duration of PH. Pelvic diaphragm atrophy may be due to chronic straining to defecate resulting in stretching of the motor nerves (Harvey, 1977). The hernia extended ventrally to the dilated rectum. It was possible that the muscle was too weak to hold the sutures during straining and stitch bite resulted. The hernia occurred again and colopexy together with cystopexy were additionally performed. In the dog with unilateral PH, the autografting, colopexy, and cystopexy were performed at the first repair. The dog had mild difficult defecation

after surgery. Radiographs showed rectal pouch and caudal displacement of the urinary bladder into the pelvic canal. Both disorders can cause tenesmus, dysuria, or pallakinuria which increase risk of recurrence and rectal prolapse (Gilley et al., 2003). Increased strain may cause caudal displacement of the urinary bladder from the cystopexy site. Benefit of cystopexy is supported by some authors (Hosgood, 1995; Brissot et al., 2004), but not by another (White and Herrtage, 1986). Harvey (1977) suggested that cystopexy is unnecessary in case with bladder retroflexion because of the risk of rupture following anchoring of the urinary bladder. However, PH with bladder retroflexion is a serious problem that requires immediate attention and carries a poor prognosis (Hosgood et al., 1995). Tenesmus remains and recurred PH occurs if the abnormalities of the rectum are not repaired (Vnuk, 2008). Unrepaired rectal abnormalities cause fecal accumulation and straining. Krahwinkel (1983) suggested sacculactomy and rectal plication (inverting suture to rectum) as solution of these problems. However, these techniques was not performed in this study because they may cause postoperative infection and rectal prolapse. Therefore, the dogs' owners in this study were informed to control the diet of their animals. In case of severe rectal dilation or sacculation, colopexy was performed to reduce postoperative tenesmus. Preoperatively, there were 8 dogs with rectal dilation and 5 dogs with rectal sacculation. After surgery, marked improvement of the rectal dilation without signs of difficult defecation or tenesmus was observed in 2 dogs of which 1 received colopexy. Rectal dilation remained in 5 dogs, and slightly improved in 1 dog which received colopexy. However, 5 dogs (included 1 dog with colopexy) did not show signs of difficult defecation or tenesmus. Only 1 dog with remained rectal dilation had mild difficult defecation. This dog was one of the 2 dogs with reherniation (dog 2) which received colopexy later. The difficult defecation was improved but periodically occurred in this dog.

All dogs in this study were castrated to reduce risk of reherniation. There have been many reports (Petit, 1962; Holmes, 1964; Walker, 1965; Hayes et al., 1978; Hosgood et al., 1995) suggesting castration as an important prevention mean of recurred PH while few reports suggest castration only in the case with prostatic

47

abnormalities (Lawson and Campbell, 1964; Burrows and Harvey, 1973; Harvey, 1977). In the study of Merchav et al. (2005), they compared the expression of canine relaxin, relaxin-like factor (RLF), and relaxin receptors within the muscles of the pelvic diaphragm of dogs with PH and clinically normal dogs. There were significantly higher expression levels of canine relaxin receptors within the pelvic diaphragm and internal obturator muscles. They suggested that relaxin might play a role in the pathogenesis of muscular atrophy which predisposed to PH. Atrophy of these muscles may be associated with the increase of relaxin activity. Relaxin is known as polypeptide hormone which is synthesized in prostate gland and secreted in the seminal plasma in the male. Relaxin may leak from the hypertrophied prostate and caused softening of connective tissue and local muscle atrophy that lead to PH formation (Niebauer et al., 2005). Moreover, benign prostatic hyperplasia is present in almost 100% of sexually intact male dogs over 7 years of age. It may be spontaneously in the gland as early as 2-3 years of age and becomes cystic after 4 years of age. In this study, all dogs were more than 5 years of age and, therefore, had risk of benign prostatic hyperplasia. Moreover, 9 dogs had prostate diseases. The recommended and most effective treatment is castration. The castration can reduce size of prostate gland by 50-70% and alleviate clinical signs within 3 weeks (Parry, 2007). Niebauer et al. (2005) found the strong relaxin immunoreactivity within epithelia of hypertrophic prostates and periprostatic tissues in dogs with PH. The immunoreactivity in normal dogs was less than in PH dogs. In castrated dogs, prostate gland was atrophied and relaxin immunoreactivity was weak or absent. Therefore, castration should be performed in dogs with PH to decrease relaxin production from the hypertrophic prostates and periprostatic tissue, commonly found in dogs with PH, to prevent the recurrence.

Other theories of hormone imbalance associated with PH involved estrogen, androgen, testosterone, and estradiol. Excessive estrogen from aging testis may contribute to relaxation of pelvic diaphragm muscles (Petit, 1962) but the estrogen receptor did not found in these muscles (Mann et al., 1995). Androgen receptors in the pelvic diaphragm muscles were detected significantly higher in the castrated dog without PH. The numbers of androgen receptors in dogs with PH were less than both the castrated and the non-castrated normal dogs. The lack of androgen receptors within the pelvic diaphragm muscles may be conduced to etiopathogenesis of PH in dogs (Mann et al., 1995). Serum testosterone level was not significantly different between the noncastrated dogs with PH and the noncastrated dogs without PH of the same age, while the serum testosterone level in the castrated dogs with PH was significantly less than that in the noncastrated dogs with PH and in the noncastrated dogs without PH (Mann et al., 1989). Therefore, they suggested that castration should not be done unless the castration-responsive contributing factors or prostatomegaly was identified.

The concurrent diseases in this study were mainly involved the prostate (9 dogs). They were prostatomegaly, prostatic cyst, and prostatic abscesses which responded to castration. The prostate glands were gradually reduced in size after castration. In case of prostatic abscess, continued antibiotic administration is required for 1 month. Tenesmus caused by an enlarged prostate can apply traction to nerves of the sacral plexus. The damaged nerve can cause neurogenic muscular atrophy in association with the development of PH (Sjollema et al., 1993).

Concurrent tumors were perineal fat-originated in 1 and testicle-originated in 2 dogs. Histopathologically, perineal tumor was liposarcoma of mesenchymal or connective tissue cell in origin. It often occurs in old dogs and arises from the skin or subcutis. Most report it is unlikely metastatic, but few suggest it is aggressive, locally invasive, and commonly metastatic to lung, liver, and bone (Liptak and Forrest, 2007). The dog was called back to be examined and found no matastasis and recurrence. Histopathological examination of the testicular tumors from the 2 dogs revealed seminoma in 1 and intratubular seminoma in the other dogs. Testicular neoplasia occasionally occurs with PH. Most types which frequently occur are seminoma and interstitial cell tumors with 19% and 15% of tumor cases, respectively (Bellenger and Canfield, 2002). They are rarely metastatic (Hedlund, 2007).

There have been many reports of high PH incidence in certain breeds. They are Boston terrier (Burrows and Harvey, 1973), Boxer (Bellenger, 1980; Burrow and Harvey, 1973), Collie (Burrows and Harvey, 1973; Weaver and Omamegbe, 1981), Corgi (Bellenger, 1980; Burrows and Harvey, 1973; Weaver and Omamegbe, 1981), Old English sheep dog (Weaver and Omamegbe, 1981), Pekingese (Weaver and Omamegbe, 1981), toy Poodle (Hosgood et al., 1995), and Yorkshire Terrier (Raffan, 1993). Most dogs with PH enrolled in this study were mixed-breed dogs (8), Shih tzu (5), and Poodle (4) which were popular breeds in Thailand. Seven dogs (33.33%) had docked tails. Their levator ani and coccygeal muscles may be underdeveloped as in the short tailed dog because of lack of tail movement of the muscles (Bellenger and Canfield, 2002). The mean age of dogs in this study was 9 years (range, 5-12 years), similar to another study which found PH most common in dogs with 7-9 years of age (Weaver and Omamegbe, 1981). Risk of PH was increased with age from 7 to 9 years in Boxer, Boston terrier, and Pekingese and from 10 to 14 years in Collie and mongrel dogs (Hayes et al., 1978).

Clinical signs included perineal swelling, depression, anorexia, vomiting, abdominal clamp, urination problems, and defecation problems. Most owners concerned urination and defecation problems more than perineal swelling. Ninety-five percent of the cases had these problems as chief complaints. All cases with urination problems were associated with bladder retroflexion. However, not all cases with bladder retroflexion showed the urinary sign. Azotemia, the accumulation of BUN or other nitrogenous substances such as creatinine, was found in 3 dogs with UB retroflexion and 2 dogs without the retroflexion. UB retroflexion can cause postrenal azotemia due to urinary obstruction (Burrows and Harvey, 1973). In addition, BUN may be increased by endogenous protein catabolism including fever, starvation, prolong exercise, recent glucocorticoid administration, burn, and sepsis, or other factors such as dehydration and decreased cardiac output. Elevated serum creatinine may be associated with renal or postrenal disorders. The majority of creatinine is produced from skeletal muscle breakdown of creatine which is converted to creatinine each day. The amount of creatinine formed daily depends on dietary intake, rate of synthesis, and total skeletal mass. A muscular dog is expected to have a higher serum creatinine than less muscular one (Squires, 2005).

Leukocytosis is vital host defence for initiation and control of inflammation and immunity. Lymphoid cells are required for adaptive and acquired immune response which activated by inflammation induced by any pathogens (Blackwood, 2005). Therefore, leukocytosis in PH cases may be induced by any inflammatory insults, for example, prostatitis, cystitis, or inflammation of the perineal area.

Of 15 unilateral PH, 10 (66.67%) were on the right and 5 (33.33%) were on the left. Similar to the data reviewed by Bellenger and Canfield (2002), 213 of 321 dogs with unilateral hernia (66%) were on the right and 108 (34%) were on the left. There is no proof of an intrinsic muscle weakness on the right side of pelvic diaphragm even though individual muscles vary in weight between the right and left sides that is sometime significantly different. PH may be related to the rate and extent of deterioration of the tissue on the affected side of the pelvic diaphragm. However, the contralateral side of the unilateral hernia is usually weak (Burrows and Harvey, 1973).

Complications found in this study were wound infection (15%), wound dehiscence (10%), and sciatic nerve paralysis (10%). Wound infection and wound dehiscence were the most two common complications of PH repair. The incidence of wound infection or breakdown has been reported as 6% (Orsher, 1986), 13% (Weaver and Omamegbe, 1981), 20% (Bellenger, 1980), and 26% (Burrows and Harvey, 1973). The bacterial culture from 1 of the 2 dogs with wound infection in this study found β haemolytic Streptococcus spp. and Klebsiella spp. which were susceptible to amikacin, amoxicillin/clavulanic acid, and cephazolin. Non-haemolytic Streptococcus spp. and Pseudomonas aeruginosa were found in the bacterial culture from the other dog and were susceptible to amikacin and enrofloxacin. In another study, the most common organism was Escherichia coli and occationally isolated Proteus, Staphylococcus, Klebsiella, and Bacteroides species. Infection rate can be reduced by less traumatic surgical technique and reduction of fecal contamination. However, wound infection and dehiscence in this study did not cause graft failure. Lameness on the same side of surgery occurring in 2 dogs might be a result of trauma at the sciatic nerve that may occur when sutures are placed craniolaterally around the sacrotuberous ligament. The nerve may be penetrated or entrapped and temporary or permanent lameness may be resulted (Burrows and Harvey, 1973). Removal of the sutures should be performed immediately. Recovery may take several weeks to months and may not be completed.

Complete recovery may take 2 to 4 weeks (Bellenger and Canfield, 2002). Sciatic neuroplaxia may be resulted from positioning the patient in sternal recumbency with their legs tied firmly forward. In this study, the lameness resolved after removal of the sutures entrapping the nerve in 1 dog while no surgical correction was done in the other dog according to the owner's request.

The 2 recurred hernias were repaired and the grafts were biopsied. Both grafts were viable and no sign of graft rejection was observed supporting its use in herniorrhaphy. Histopathological examination of the graft biopsied at 3 weeks after the first repair revealed neovascularization, regeneration of the mesenchymal cells, and subacute inflammation. Another graft biopsied at 2 months and 3 weeks after the first repair histopathologically had neovascularization, regeneration of the mesenchymal cells, and synthesis of collagen. Similar to finding of Abass (2008) using bovine tunica vaginalis for repairing the experimentally-created umbilical hernias in 8 sheep. Histopathological examination revealed dense fibrous connective tissues, heavy bundles of collagen fibers, newly formed capillaries, and momonuclear inflammatory cells deposition throughout the graft. Another study used processed bovine tunica vaginalis for implantation in a rat model (Hafeez et al., 2005) and scanning electron microscope for microscopic evaluation. There were excessive infiltration of inflammatory cells at 1 weeks and less structural change at 3 weeks after implantation. At 18 weeks after implantation, no calcification and foreign body giant cell formation were observed and the implants were replaced by fibrous tissue. According to these two reports and our finding, tunica vaginalis can be used as an autograft or the xenograft for herniorrhaphy.

Comment

Tunica vaginalis autografting is effective for repairing the perineal hernia with large hernial ring or weak pelvic diaphragm that is not a candidate of the standard herniorrhaphy or transposition of the internal obturator muscle. Use of this technique in combination with transposition of the internal obturator muscle provides a better result of perineal herniorrhaphy.

References

- Abass, B.T. 2008. Bovine tunica vaginalis: a new material for umbilical hernioplasty in sheep. Iraqi. J. Vet. Sci. 22 (2): 69-76.
- Aliabadi, A. and Dehghani, S. 2007. Internal obturator transposition herniorrhaphy of three perineal hernia cases in dogs. Iranian J. Vet. Surg. 2 (3): 84-90.
- Anderson, M.A., Constantinescu, G.M. and Mann, F.A. 1998. Perineal hernia repair in the dog. In: Current Technique in Small Animal Surgery. 4th ed. M.J. Bojrab (ed.).
 Baltimore: Williams & Wilkins. 555-564.
- Bellenger, C.R. 1980. Perineal hernia in dogs. Aust. Vet. J. 56 (9): 434-438.
- Bellenger, C.R. and Canfield, R.B. 2002. Perineal hernia. In: Textbook of Small Animal Surgery. Volume 1. 3rd ed. D. Slatter (ed.). Philadelphia: Saunders. 487-498.
- Blackwood, L. 2005. Disorder of leucocytes. In: BSAVA Manual of Canine and Feline Clinical Pathology. 2nd ed. E. Villiers and L. Blackwood (eds.). Gluocester: BSAVA. 58-82.
- Bojrab, M.J. 1981. Perineal herniorrhaphy. Comp. Cont. Educ. Pract. Vet. 3 (1): 8-15.
- Bongartz, A., Carofiglio, F., Balligand, M., Heimann, M. and Hamaide, A. 2005. Use of autogenous fascia lata graft for perineal herniorrhaphy in dogs. Vet. Surg. 34 (4): 405-413.
- Brissot, N.H., Dupre, G.P. and Bouvy, B.M. 2004. Use of laparotomy in a staged approach for resolution of bilateral or complicated perineal hernia in 41 dogs. Vet. Surg. 33 (4): 412-421.
- Burrows, C.F. and Harvey, C.E. 1973. Perineal hernia in dog. J. Small Anim. Pract. 14 (6): 315-332.
- Calado, A.A., Jr, A.M., Delcelo, R., Poli de Figueiredo, L.F., Ortiz, V. and Srougi, M. 2005. The tunica vaginalis dorsal graft urethroplasty: experimental study in rabbits. J. Urol. 174 (2): 765-770.
- Campbell, J.R. and Lawson, D.D. 1963. The signs of prostatic disease in the dog. Vet. Rec. 75: 4-7.
- Chambers, J.N. and Rawlings, C.A. 1991. Application of a semitendinosus muscle flap in two dogs. J. Am. Vet. Med. Assoc. 199 (1): 84-89.

- Clarke, R.E. 1989. Perineal herniorrhaphy in the dog using polypropylene mesh. Aust. Vet. Pract. 19 (8): 8-14.
- Desai, R. 1982. An anatomical study of the canine male and female pelvic diaphragm and the effect of testosterone on the status of levator ani of male dogs. J. Am. Anim. Hosp. Assoc. 18 (1): 195-202.
- Fingl, E. 1980. Laxatives and cathartics. In: Goodman and Gilman's The Pharmacological Basis of Therapuetics. 6th ed. A.G. Gilman, L.S. Goodman and A. Gilman (eds.). New York: Macmillan. 1002-1012.
- Frankland, A.L. 1986. Use of porcine dermal collagen in the repair of PH in dogs- a preliminary report. Vet. Rec. 119 (1): 13-14.
- Gilley, R.S., Caywood, D.D., Lulich, J.P., and Bowersox, T.S. 2003. Treatment with a combined cystopexy-colopexy for dysuria and rectal prolapse after bilateral perineal herniorrhaphy in a dog. J. Am. Vet. Med. Assoc. 222 (12): 1717-1721.
- Hafeez, Y.M., Zuki, A.B.Z., Loqman, M.Y., Noordin, M.M. and Norimah, Y. 2005.Comparative evaluations of the processed bovine tunica vaginalis implant in a rat model. Anatomical Science International. 80 (4): 181-188.
- Hardie, E.M., Kolata, R.J., Earley, T.D., Rawlings, C.A. and Gorgacz, E.J. 1983. Evaluation of internal obturator muscle transposition in treatment of perineal hernia in dogs. Vet. Surg. 12 (2): 69-72.
- Hayes, H.M. JR., Wilson, G.P. and Tarone, R.P. 1978. The epidemiological features of perineal hernia in 771 dogs. J. Am. Anim. Hosp. Ass. 14: 703-707.
- Harvey, C.E. 1977. Treatment of perineal hernia in the dog-a reassessment. J. Small Anim. Pract. 18 (8): 505-511.
- Hedlund, C.S. 2007. Surgery of the reproductive and genital system. In: Small Animal Surgery. 3rd ed. T.W. Fossum, C.S. Hedlund, A.L. Johnson, K.S. Schulz, H.B. Seim, M.D. Willard, A. Bahr and G.L. Carroll (eds.). St. Louis: Mosby. 702-754.
- Hedlund, C.S. and Fossum, T.W. 2007. Surgery of the Digestive System. In: Small Animal Surgery. 3rd ed. T.W. Fossum, C.S. Hedlund, A.L. Johnson, K.S. Schulz, H.B. Seim, M.D. Willard, A. Bahr and G.L. Carroll (eds.). St. Louis: Mosby. 339-530.

Holmes, J.R. 1964. Perineal hernia in the dog. Vet. Rec. 76 (44): 1250-1251.

- Hosgood, G., Hedlund, C.S., Pechman, R.D. and Dean P.W. 1995. Perineal herniorrhaphy: Perioperative data from 100 dogs. J. Am. Anim. Hosp. Assoc. 31 (4): 331-342.
- Krahwinkel, D.J. 1983. Rectal diseases and their role in perineal hernia. Vet. Surg. 12 (2): 160-165.
- Lawson, D.D. and Campbell, J.R. 1964. Perineal hernia in the dog. Vet. Rec. 75 (52): 1522-1523.
- Leslie, B., Barboza, L.L., Souza, P.O., Silva, P.S., Delcedo, R., Ortiz, V. and Jr, A.M. 2009. Dorsal tunica vaginalis graft plus only preputial island flap urethroplasty: experimental study in rabbits. J. Pediatric Urol. 5 (2): 93-99.
- Liptak, J.M. and Forrest, L.J. 2007. Soft tissue sarcomas. In: Withrow & MacEwen's Small Animal Clinical Oncology. 4th ed. S.J. Withrow and S.M. Vail (eds.). St. Louis: Saunders. 423-454.
- Mann, F.A., Boothe, H.W., Amoss, M.S., Tangner, C.H., Puglisi, T.A. and Hobson, H.P. 1989. Serum testosterone and estradiol 17-beta concentrations in 15 dogs with PH. J. Am. Vet. Med. Assoc. 194 (11): 1578-1580.
- Mann, F.A., Nonneman, D.J., Boothe, H.W., Welshons, W.V. and Ganjam, V.K. 1995. Androgen receptors in the pelvic diaphragm muscles of dogs with and without perineal hernia. Am. J. Vet. Res. 56 (1): 134-139.
- McGavin, M.D. and Valentine, B.A. 2001. Muscle. In: Thomson's Special Veterinary Pathology. 3rd ed. M.D. McGavin, W.W. Calton and J.F. Zachary (eds.). St. Louis: Mosby. 461-498.
- Merchav, R., Feuermann, Y., Shamay, A., Ranen, E., Stein, U., Johnston, D.E. and Shahar, R. 2005. Expression of relaxin receptor LRG7, canine relaxin, and relaxin like factor in the pelvic diaphragm musculature of dogs with and without perineal hernia. Vet. Surg. 34 (5): 476-481.
- Niebauer, G.W., Shibly, S., Seltenhammer, M. Pirker, A. and Brandt, S. 2005. Relaxin of prostatic origin might be linked to perineal hernia formaton in dogs. Annals New York Academy Sci. 1041(1): 415 -422.

- Orsher, R.J. 1986. Clinical and surgical parameters in dogs with perineal hernia: analysis of results of internal obturator transposition. Vet. Surg. 15 (3): 253-258.
- Orsher, R.J. and Johnston, D.E. 1985. The surgical treatment of perineal hernia in dogs by transposition of the obturator muscle. Comp. Cont. Educ. Pract. Vet. 7 (3): 233-239.
- Parry, N.M.A. 2007. The canine prostate gland: Part 1 non-inflammatory diseases. UK Vet. 12 (1): 1-5.
- Petit, G.D. 1962. Perineal hernia repair in dog. Cornell Vet. 52 : 261-279.
- Raffan, P.J. 1993. A new surgical technique for repair of perineal hernia in the dog. J. Small Anim. Prac. 34 (1): 13-19.
- Read, A.R. and Bellenger, C.R. 2002. Hernia. In: Textbook of Small Animal Surgery. 3rd ed. D. Slatter (ed.). Philadelphia: Saunders. 446-448.
- Robertson, J.J. 1984. Perineal hernia repair in dogs. Mod. Vet. Pract. 65(5) : 365-368.
- Shigeo, T., Kazushi, A., Yoshiki, Tsuneo, S., Shio, T. and Katsuyoshi, N. 2004. Reconstructive surgery of the pelvic diaphragm using the tunica vaginalis communis in a dog with perineal hernia. J. Japan Vet. Med. Assoc. 57 (7): 451-454.
- Sjollema, B.E., Haagen, A.J.V., Sluijs, F.J., Hartman, F. and Goedegebuure, S.A. 1993. Electromyography of the pelvic diaphragm and anal sphincter in dogs with perineal hernia. Am. J. Res. 54 (1): 185-190.
- Sjollema, B.E. and Sluijs, F.J. 1989. Perineal hernia repair in the dog by transposition of the internal obturator muscle. II. Complications and results in 100 patients. Vet. Q. 11(1): 18-23.
- Spreull, J.S.A. and Frankland, A.L. 1980. Transplanting the superficial gluteal muscle in the treatment of perineal hernia and flexure of the rectum in the dog. J. Small Anim. Prac. 21 (5): 265-278.
- Squires, R.A. 2005. Laboratory evaluation of renal disorders. In: BSAVA Manual of Canine and Feline Clinical Pathology. 2nd ed. E. Villiers and L. Blackwood (eds.). Gluocester: BSAVA. 169-183.

- Stoll, M.R., Cook, J.L., Pope, E.R., Carson, W.L. and Kreeger, J.M. 2002. The use of porcine small intestinal submucosa as a biomaterial for perineal herniorrhaphy in the dog. Vet. Surg. 31 (11): 379-390.
- Szabo, S., Wilkens, B. and Radasch, R.M. 2007. Use of polypropylene mesh in addition to internal obturator transposition: a review of 59 cases (2000-2004). J. Am. Anim. Hosp. Assoc. 43 (3): 136-142.
- Upson, D.W. 1972. Pharmacologic principles of gastrointestinal therapy. Vet. Clin. North Am. 2 (1): 49-64.
- Vnuk, D., Lipar, M., Maticic, D., Smolec, O., Pecin, M. and Brkic, A. 2008. Comparison of standard perineal herniorrhaphy and transposition of the internal obturator muscle for perineal hernia repair in the dog. Veterinarski Arhiv. 78 (3): 197-207.
- Vnuk, D., Maticic, D., Kreszinger, M., Radisic, B., Kos, J., Lipar, M. and Babic, T. 2006.
 A modified salvage technique in surgical repair of perineal hernia in dogs using polypropylene mesh. Veterinarni Medicina. 51 (3): 111-117.
- Walker, R.G. 1965. Perineal hernia in the dog. Vet. Rec. 77 (3): 93.
- Weaver, A.D. 1974. Differential diagnosis of tenesmus in the dog. J. Small Anim. Pract. 15 (10): 609-620.
- Weaver, A.D. and Omamegbe, J.O. 1981. Surgical treatment of perineal hernia in the dog. J. Small Anim. Pract. 22 (12): 749-758.
- Weiss, G. 1989. Relaxin in the male. Biol Reprod. 40: 197-200.
- White, R.A.S. and Herrtage, M.E. 1986. Bladder retroflexion in the dog. J. Small Anim. Pract. 27 (11): 735-746.
- Wongsetthachai, P., Pramatwinai, C., Banlunara, W. and Kalpravidh, M. 2010. Urinary bladder wall substitution using autologous tunica vaginalis in male dogs. Res. Vet. Sci. In press doi: 10.1016/j.rvsc.2010.05.015.
- Wrobel, K.H. and Bergmann, M. 2006. Male reproductive system. In: Dellmann's Textbook of Veterinary Histology. 6th ed. J.A. Eurell and B.L. Frappier (eds.).
 Calton: Blackwell publishing. 233-255.

Biography

Miss Kittiya Pratummintra was born on the 11th of May 1983 in Chainat. She got her Doctor of Veterinary Medicine Degree from Faculty of Veterinary Science, Chulalongkorm University in 2007. She has enrolled in the Master of Science Program in Veterinary Surgery since 2009.



ศูนยวทยทรพยากร จุฬาลงกรณ์มหาวิทยาลัย