Sonographic Ductal Changes and Pertinent Characteristics That Associate with Proliferative Lesions of Breast



A Thesis Submitted in Partial Fulfillment of the Requirements for the Degree of Master of Science in Health Development Common Course FACULTY OF MEDICINE Chulalongkorn University Academic Year 2020 Copyright of Chulalongkorn University ภาพรูปท่อและคุณลักษณะร่วมที่เกี่ยวข้องโดยการตรวจอัลตราซาวด์ ที่สัมพันธ์กับรอยโรคของเต้านมที่มีเซลล์เพิ่มจำนวน



วิทยานิพนธ์นี้เป็นส่วนหนึ่งของการศึกษาตามหลักสูตรปริญญาวิทยาศาสตรมหาบัณฑิต สาขาวิชาการพัฒนาสุขภาพ ไม่สังกัดภาควิชา/เทียบเท่า คณะแพทยศาสตร์ จุหาลงกรณ์มหาวิทยาลัย ปีการศึกษา 2563 ลิขสิทธิ์ของจุหาลงกรณ์มหาวิทยาลัย

Thesis Title	Sonographic Ductal Changes and Pertinent Characteristics That		
	Associate with Proliferative Lesions of Breast		
Ву	Miss Anggraeni Ayu Rengganis		
Field of Study	Health Development		
Thesis Advisor	Professor PICHET SAMPATANUKUL, M.D.		
Thesis Co Advisor	Yuda Chongpison, Ph.D.		

Accepted by the FACULTY OF MEDICINE, Chulalongkorn University in Partial Fulfillment of the Requirement for the Master of Science

		Dean of the FACULTY OF MEDICINE
	(Professor SUTTIPONG WACHARASINDI	HU, M.D.)
THESIS COMMITT	EE	
		Chairman
	(Associate Professor KETCHADA UERPA	AIROJKIT, M.D.)
		Thesis Advisor
	(Professor PICHET SAMPATANUKUL, M	I.D.)
	Communication of the second se	Thesis Co-Advisor
	(Yuda Chongpison, Ph.D.)	
	จุหาลงกรณ์มหาวิท	

แองเกรนี อาร์ยู เรงกานิส : ภาพรูปท่อและคุณลักษณะร่วมที่เกี่ยวข้องโดยการตรวจอัลตราชาวด์ ที่สัมพันธ์กับรอยโรคของเต้านมที่มีเซลล์เพิ่มจำนวน. (Sonographic Ductal Changes and Pertinent Characteristics That Associate with Proliferative Lesions of Breast) อ.ที่ปรึกษาหลัก : ศ. นพ.พิเชฐ สัมปทานุกุล, อ.ที่ปรึกษาร่วม : ดร.ญดา จองพิศาล

การดูแลรอยโรคท่อน้ำนมหนาเฉพาะที่พบจากอัลตราซาวด์ยังไม่มีแนวปฏิบัติที่ชัดเจน ส่วนมากของการเจาะดูดด้วยเข็มได้ตัวอย่างที่แทบไม่มีเซลล์ การศึกษานี้มีจุดประสงค์เพื่อหาตัวแปรต้นที่พยากรณ์รอยโรคท่อนมที่มีการเจริญของเซลล์เพื่อสามารถเลี่ยงการเ จาะดูดรอยโรคท่อนมหนาที่อาจไม่มีความจำเป็น โดยออกแบบเป็นศึกษาย้อนหลัง ติดตามกลุ่มผู้ป่วยที่มีรอยโรคท่อน้ำนมหนาเฉพาะที่ไปข้างหน้า หาความสัมพันธ์ของดัชนีต่างๆที่พบร่วมในอัลตราชาวด์กับผลลัพธ์คือท่อนมหนาที่เกิดจากเซลล์เจริญหรือไม่มีเซล ล์ ໃ น ท่ L ຈ ริ ល្អ อ โดยเกณฑ์คือการวินิจฉัยทางจุลทรรศน์ของชิ้นเนื้อหรือการตรวจเซลล์วิทยาร่วมกับการติดตามต่อเนื่องไม่น้อยกว่ าสามปี ผลการรวบรวมข้อมูลในปี พ.ศ.๒๕๕๘ ถึง ๒๕๖๐ ได้ผู้ป่วยหญิงทั้งสิ้น ๑๙๙ คน ของ รพ.จุฬาลงกรณ์ฯ ร้อยละ ๕๖.๓ เป็นผู้ป่วยมาตรวจคัดกรอง(แบบที่ ๑) ร้อยละ ๒๒.๑ เป็นผู้ป่วยที่ตรวจเพราะมีอาการและพบท่อนมหนาร่วม(แบบที่ ๒) และร้อยละ ๒๑.๑ เป็นผู้ป่วยมะเร็งเต้านมที่รักษาหายมาตรวจติดตาม(แบบที่ ๓) สัดส่วนของกลุ่มอายุน้อยกว่า ๕๐ ปีและ ๕๐ ปีขึ้นไป คือ ๕๓:๔๗ ดัชนีที่พบร่วมกับท่อนมหนาพบรอยโรคก้อนในท่อร้อยละ ๖๕.๗ รอยโรคไม่คมชัดที่ผนังท่อร้อยละ ๔๑.๐ ตำแหน่งท่ออยู่ห่างจากหัวนมร้อยละ ๖๙.๐ เส้นเลือดมาเลี้ยงที่ท่อร้อยละ ๓๕.๒ หินปูนในท่อร้อยละ ๓๙.๕ และเส้นผ่านศูนย์กลางท่อเฉลี่ย ๔.๕ มิลลิเมตร (ค่าเบี่ยงเบนมาตรฐาน ๑.๔๓) การวิเคราะห์ผลลัพธ์พบ ภาวะท่อนมชนิดมีเซลล์เจริญมากในท่อจำนวน ๗๑ รอยโรค (๑๘ รอยโรคเป็นมะเร็ง) ร้อยละ ๖๖.๒ เป็นชนิดไม่มีเซลล์มากในท่อ โดยที่ร้อยละ ๕๒.๔ ของการเจาะ ดูดที่รอยโรคพบ ตัวอย่างที่แทบไม่มีเซลล์ การวิเคราะห์โดยใช้สถิติแบบถดถอยพบดัชนีเพียงอันเดียวคือการมีเส้นเลือดมาเลี้ยงตรงท่อนมหนามีคุณสมบัติเป็ นดัชนีพยากรณ์ โดยมีค่าแต้มต่อ ๒.๒๑ (ค่าความเชื่อมั่นที่ร้อยละ ๙๕ คือ ๑.๑๖, ๔.๑๙) การใส่อายุที่เส้นแบ่ง ๕๐ ปี และรูปแบบคลินิกแบบที่ ๒ และ ๓ เข้าไปในสูตรจำลองไม่พบความสำคัญทางสถิติ โดยสรุป การพบเส้นเลือดมาเลี้ยงที่ท่อน้ำนมหนามีความสำคัญในการพยากรณ์ภาวะเจริญของเซลล์ในท่อนม การพบรอยโรคท่อนมหนาเฉพาะที่เพียงอย่างเดียวโดยไม่มีลักษณะร่วมอื่นอาจใช้การเฝ้าสังเกตได้ ลายมือชื่อบิสิต สาขาวิชา การพัฒนาสุขภาพ ปีการศึกษา 2563

011000000	
ลายมือชื่อ	อ.ที่ปรึกษาหลัก
ลายมือชื่อ	อ.ที่ปรึกษาร่วม

6278007130 : MAJOR HEALTH DEVELOPMENT

KEYWORD: breast, ductal changes lesion, ultrasound, fine needle biopsy

Anggraeni Ayu Rengganis : Sonographic Ductal Changes and Pertinent Characteristics That Associate with Proliferative Lesions of Breast. Advisor: Prof. PICHET SAMPATANUKUL, M.D. Co-advisor: Yuda Chongpison, Ph.D.

Managing for sonographic focally thick duct lesions is not established in practice guidelines. Most cases showed scant cells on fine-needle aspiration (FNA). The study aimed to detect any variables that could predict proliferative lesions of the ducts and avoid unnecessary biopsies. A retrospective cohort design was done to analyze the association between ultrasound (US) variables and the outcome of proliferative or non-proliferative ductal lesions, determined by corresponding histopathology or cytology on consecutive follow-ups for at least three years. The data collection from 2015-2017 at King Chulalongkorn Memorial Hospital showed that 199 female patients with 210 index lesions met the eligibility criteria, 56.3% were the patients on screening (setting#1), 22.1% were examined for symptomatic lesions (setting#2), and 21.6% were treated breast cancer in follow-up (setting#3). The patients' age was categorized into <50 and ≥50 years old with a ratio of 53:47. The presence of the six associated US parameters was as follows; internal nodularity (65.7%), mixed echoic wall (41.0%), location at the periphery (69.0%), vascularity (35.2%), calcification (39.5%), and mean diameter of 4.50 (SD 1.43) mm. Of the final outcome, 71 cases had proliferative ductal lesions (18 of which were malignant). The non-proliferative disease was found in 66.2% of cases (52.4% yielded scanty cells on FNA). The regression model depicted vascularity as the single fixed predictor with an odds of 2.21 (95%CI 1.16, 4.19). The age cutoff at 50 and settings#2, #3 categories did not fit well when added to the model with OR of 1.17 (95%CI 0.62, 2.22), 1.87 (95%CI 0.90, 3.87), 0.55 (95%CI 0.23, 1.30), respectively. In conclusion, feeding vessels are a pertinent parameter to be a predictor of proliferative lesions. Focally thick ducts without associated parameters seem not worrisome, and only observation is merited.

Field of Study: Health Development Academic Year: 2020

Student's Signature
Advisor's Signature
Co-advisor's Signature

ACKNOWLEDGEMENTS

I would like to express my sincere gratitude to my advisor Prof. Pichet Sampatanukul for the continuous support, patience, motivation, and immense knowledge of my master's study and related research. I would like to thank Prof. Darunee Boonjunwetwat for giving me the opportunity to learn and participate in Radiology Department, Queen Sirikit Breast Cancer Center. I also would like to express my thanks to Yuda Chongpison, Ph.D., MS, MBA as my co-advisor for her support, motivation, and knowledge. My gratefulness to Assoc. Prof. Ketchada Uerpairojkit, M.D. and all staff members of Health Development Program, Thai CERTC Consortium for their supervision and direction during this course and research.

My sincere thanks also go to all staff members in Queen Sirikit Breast Cancer Center, King Chulalongkorn Memorial Hospital for allowing me to join this center. I wish to acknowledge the strong support from Warisa Tantidolthanes, M.Sc for her support in performing data collection. Special thanks to my family, friends, and colleagues for their precious understanding and massive support.



Anggraeni Ayu Rengganis

TABLE OF CONTENTS

Pa	age
	ii
ABSTRACT (THAI)ii	ii
iv	V
ABSTRACT (ENGLISH)iv	
ACKNOWLEDGEMENTS	V
TABLE OF CONTENTS	⁄i
LIST OF TABLES	x
LIST OF FIGURES	X
CHAPTER I	1
BACKGROUND AND RATIONALE	1
CHAPTER II	5
REVIEW OF RELATED LITERATURES	5
A. Ultrasound pertinent characteristics in breast ductal change lesion	5
B. Clinical risk factor in in breast ductal change lesion III	С
CHAPTER III	3
RESEARCH DESIGN AND METHODOLOGY	3
3.1 Research Questions	3
3.2 Research Objectives	3
3.3 Research Hypothesis	3
3.4 Conceptual Framework14	1
3.5 Keywords15	5

	3.6 Operational Definitions	15
	A. Identification of focally thick duct lesion in ultrasound	15
	B. Description of focally thick duct lesion in ultrasound	16
	3.7 Research Design and Research Methodology	21
	a. Research Design	21
	b. Population and Sample	21
	c. Sample Size Calculation	
	d. Outcome Measurement	23
	3.8 Data collection	25
	3.9 Data Transformation	
	3.10 Data Analysis	31
	3.11 Ethical Consideration	32
	3.12 Limitation	33
	3.13 Expected Benefits and Application	34
	3.14 Obstacles and Strategies to Solve the Problem	34
C	HAPTER IV	35
RI	CHULALONGKORN UNIVERSITY ESULTS OF THE STUDY	35
	A. Demographic Data	35
	B. Factors associated with proliferative lesions	43
	C. Development and validation of the model for proliferative lesion	45
C	HAPTER V	53
D	ISCUSSION	53
	A. Focally thick duct as ductal change lesion of the breast	53
	B. Ultrasound parameters as proliferative lesion predictors	56

C. Proliferative lesion model prediction development and performance	. 60
D. Focally thick duct lesion in clinical practice routine	. 62
E. Strength and limitations	. 66
CHAPTER V	. 67
CONLUSION AND RECOMMENDATIONS	. 67
CONLUSION	. 67
RECOMMENDATIONS	
Appendices	. 69
REFERENCES	.72
VITA	.77



CHULALONGKORN UNIVERSITY

LIST OF TABLES

	Page
Table 1. The sonographic characteristics and outcome among previous studies	8
Table 2. The characteristics of potential focally thick duct predictors and outcom	ie24
Table 3. Clinical baseline characteristics of 199 patients	38
Table 4. Clinical baseline characteristics of 210 index lesions	40
Table 5. Baseline ultrasound characteristics of 210 lesions	41
Table 6. Baseline histology parameters of 210 index lesions	43
Table 7. Association between US parameters and cytohistological result on 199	
index lesions	44
Table 8. Univariate analysis of factors associated with proliferative lesion (n=199)	45
Table 9. Crude odds ratio, adjusted odd ratio and change of odds ratio for	
proliferative lesion by predictors	47
Table 10. Multivariate logistic regression for model 1, 2, and 3	48
Table 11. Diagnostic value of final logistic regression model for model 1	51

Chulalongkorn University

LIST OF FIGURES

	Page
Figure 1. Conceptual framework	. 14
Figure 2. Ductal change has tubular-shaped structure, represent focally thick duct	
lesion	.16
Figure 3. Two different planes of ultrasound examination (a, b). The procedure of	
detection on focally thick duct using ultrasound needs two different planes to	
confirm the configuration of tubular structure. Radial and anti-radial views to	
diagnose the entity.	. 16
Figure 4. Internal nodularity in focally thick duct lesion	. 17
Figure 5. Mixed echoic wall in focally thick duct lesion	. 17
Figure 6 Calcification inside thick duct lumen	. 18
Figure 7. Thick duct lesion with hypervascularity (a) and without hypervascularity ((b)
	. 18
Figure 8. Thick duct in bunch of ducts, measure the biggest duct diameter (a). Thic	ck
duct lesion, measure the greatest diameter in single duct (b)	. 19
Figure 9. Flow Chart in Data Collection Process	. 29
Figure 10. Data recording flow chart	. 30
Figure 11. Ultrasonography of lower outer quadrant of the left breast. Simple tubu	Jlar
shape of the focal thickened duct lesion shown on the two planes	. 36
Figure 12. Ultrasonography of right breast. Intraductal nodule with focal thickened	
duct lesion found on the region lower outer quadrant (a) and branched ductal lesi	ion
with calcification and saccular end (b)	. 36
Figure 13. Study flow chart	. 37

Figure 14. ROC curve for model 1 probability of proliferative lesion among 199 index
lesions
Figure 15. ROC curve for model 2 probability of proliferative lesion among 199 index
lesions
Figure 16. ROC curve for model 3 probability of proliferative lesion among 199 index
lesions
Figure 17. ROC curve for three models' probability of proliferative lesion among 199
index lesions
Figure 18. Focally thick duct lesion found from setting 1 (a) shown proliferative
cytology examination. However, the lesion is proved as papillary lesion that not
harmful and stable in ultrasound follow up (b)
Figure 19. The focally thick duct lesion revealed as DCIS. The cytology showed high
cellularity and histology showed ductal malignancy
Figure 20. The focally thick duct lesion as a benign proliferative lesion (a) that stable
until 3 years follow up by ultrasound (b). Previously, the cytology described as
proliferative with moderate cellularity and non-atypia cell
Figure 21. The focally thick duct lesion revealed as non-proliferative duct dilatation.
Previously, the cytology described as scant cellularity with adipose tissue
Figure 22. The focally thick duct lesion revealed as invasive carcinoma, then surgery.
Previously, the cytology described as proliferative and atypia cell, which showed
early diagnosis on this lesion from screening

CHAPTER I

BACKGROUND AND RATIONALE

Ductal change is a tubular-shaped structure lesion found focally in the breast, with more than two millimeters in transposal diameter on breast ultrasonography (1). The ductal change term can be found in the one of the Breast Imaging-Reporting and Data System (BI-RADS) lexicon that has been followed by radiologists in many countries, including Thailand (2, 3). However, the term lacks detailed characteristics since the lesion is not a major finding and only closely observed on an ultrasonogram (4). The change is not by itself belong to any category of BI-RADS (3, 4). However, ductal or tubular lesions are frequently present in routine practices of radiologists and some radiologists are interested in making a correlation to its pathology (4, 5). The radiologist expert team in Queen Sirikit Breast Cancer Centre, King Chulalongkorn Memorial Hospital, has widely used a tool to identify the ductal lesion. The importance of putting ductal changes into the report and mentioning the need for further investigation, particularly when it comes with characteristics such an echoic lesion, calcification, and vascularization has been considered as the suspected lesion which may have proliferative findings. The site uses the term 'focal thickened duct' that equal to the term 'ductal change'.

Focal thickened ducts are defined as a tubular-shaped structure lesions with a larger diameter than 2 mm and appear as discrete or focal lesions (4, 6). The so-called thickened ducts may be found together with accompanying findings such as calcification, internal echogenicity, and vascularity (3). The findings are frequently noted in three separate clinical settings. Setting #1 is a routine check-up without other findings. Most ductal changes are viewed as non-pathologic lesions, but radiologists would likely to report their presence. Setting #2 is a lesion found during work up due to breast problems such as nipple discharges and masses. Most ductal changes would be attributed for pathologic causes in case of nipple discharge and suggested duct extension in case of masses that look like cancer. Setting #3 is a lesion that appears during surveillance for recurrence in treated breast cancer patients. In this situation, the ductal change in ipsilateral breast (conserving breast) is possibly consequence of prior treatment. In any settings, the finding of focal thickened duct does not have standard management guidelines and therefore

is based mainly on subjective judgement (4).

The combination of imaging evaluation of the ductal system is necessary, such as a combination of one of these modalities: mammography, galactography, ultrasonography, and magnetic resonance imaging (1, 5). Ultrasound and magnetic resonance guidance are the most used imaging guidance on ductal finding (1). Vacuum-assisted devices help improve the accuracy of sampling on the ductal lesion due to the tiny size of the finding (most of them are smaller

than 1 cm) and located within a duct (1). Thus, since 2008, Queen Sirikit Breast Centre for Breast Cancer and Breast Imaging Unit of the Department of Radiology, King Chulalongkorn Memorial Hospital has equipped an instrument to assist FNA procedure. The machine is composed of a negative pressure generator connecting to the needle via a silicon extension tube. During aspiration, operators can control the negative pressure by footpad, making a smooth handling of the needle and in a precision position. By this equipment, so-called Vacuum Assisted Fine-Needle Aspirator, the radiologists can do FNA on the evaluation of non-palpable lesions that include ductal changes of breast. The possibility of ultrasonographic ductal change varies from benign duct entity to the suspicious duct that is more likely to be malignant. The biopsy of the duct frequently obtains less cellularity or pauci-cellular aspirates rather than high cellularity or substantial cell aspirates. The latter is correlated to the pathology term "proliferative diseases" that embrace ductal hyperplasia, intraductal papilloma, atypical proliferations with DCIS and invasive carcinoma (6, 7). Substantial cellular aspirates are marked with the increasing number in cells, thus suggesting as proliferative lesion. Conversely, pauci-cellular aspirates imply as nonproliferative lesions because of the absence of cellular proliferation found on duct ectasia, fibrous change, and fibrocystic change (6, 7).

The results from FNA biopsy will take into consideration for management, for example

patients who have substantial cellular aspirates would be advised for surgical removal (2).

Generally, patients who yield pauci-cellular aspirates or who do not have surgical removal will be followed up in a certain interval with probably re- FNA if indicated (2). Because the term of focal thickened duct or ductal change does not have uniformity in description and many cases of FNA performing (80% in estimation) had pauci-cellular samples, it merits a study for detailed descriptions of what to standardize of the term and for the proper management (1, 4). Hence, the importance of ductal disease is often overlooked and poorly understood. This may lead to

delays in diagnosis and patient care (1).

In this study, we have proposed the ductal change study that intends to identify the

pertinent characteristics of duct changes lesions found in ultrasound. Besides, this study

evaluates the association between pertinent sonographic characteristics as parameter predictors

and proliferative diseases of ductal changes lesion.

4

CHAPTER II

REVIEW OF RELATED LITERATURES

A. Ultrasound pertinent characteristics in breast ductal change lesion

Breast ductal change lesion was frequently a ductal dilatation with echogenicity that

found focally or discrete in sonography (1). Ductal lesion can appear as the manifestation of the

benign or malignant breast diseases. Due to the broad spectrum of the ductal lesion manifestations, the histopathology was absolutely needed on the diagnosis and treatment (8). Some previous studies, from the literature searching in electronic database and reference citation, have shown the relevance in ultrasound finding and histologic result in breast lesions. Several studies have been conducted in different countries to see the ultrasonographic finding in term of ductal changes correlated with the histologic results.

จุหาลงกรณ์มหาวิทยาลัย

The ultrasound parameters had been previously studied to find the association between

certain breast lesion or breast disease and the outcome. In this study used six ultrasound

parameters, viz. internal nodularity, mixed echoic wall, calcification, ductal location, vascularity,

and ductal diameter. Some of the ultrasound parameters were aligned with previous study from

Kim et al with significant association between malignant and benign duct ectasia. Even though

the target outcome of the disease was different; our study explored the sonographic of intraductal nodule, calcification, location, size, and ductal wall thickening,

In detail, Kim et al studied the differences in ultrasonographic findings between malignant and benign mammary duct ectasia. The evaluation on ultrasonographic findings in terms of involved ductal location, size, margin, intraductal echogenicity, presence of an intraductal nodule, calcification, ductal wall thickening, and echo changes of the surrounding breast parenchyma, was correlated with the pathological features from surgically proven lesion. The result, from the total 54 lesion which divided into 46 benign lesions and 8 malignant lesions, was shown that significantly associates with malignant duct ectasia in term of peripheral ductal location, an ill-defined margin, ductal wall thickening, and hypoechoic change of the surrounding parenchyma with odds ratio (95% CI): 0.05 (0.00-0.49), 0.03 (0.00-0.27), 20 (2.63-192.69), and 13.2 (1.31-159.79), respectively, with p-value <0.05. Those significant features on US highly

recommend a prompt biopsy (6).

Two other studies only focus on intraductal mass from the breast imaging, which was correlated with the malignancy on the breast. The study in 2015 by Sheikh et al showed that the ultrasound and mammographic findings in term of intraductal mass have association with malignancy. Total 251 intraductal breast masses from 198 patients were assess from both ultrasound and mammogram. Ultrasound assessed about the mass, distance from the nipple, pattern of duct filling by the mass, involving the branch ducts, and presence of abnormal axillary lymph nodes. The result showed that 46 malignant masses were significantly correlated with ultrasound in term greater size than the benign mass, greater distance from the nipple, filling the duct completely, extended outside the duct, and involved branch duct (9). Compared to previous study which focused on the intraductal mass lesion, our study also studied the ductal location and the size of the lesion. The previous study showed a significant association between

location and lesion's size.

Another study from Kim et al in 2013, had focused on the intraductal mass in breast

ultrasound as the predictors of malignancy. The retrospective study on 147 women who had 163

intraductal masses with more than 24 months of follow up. Among 8% of the total masses were

diagnosed as malignant breast disease. The result showed that malignancy was significantly

associated with symptoms, personal history of breast cancer, larger size of mass, complete filling

the duct, and involving the branch duct, with p-value <0.05 (10).

The study from Park et al in 2017 investigated about non-mass lesion (NML) on clinical and

radiological finding and correlated with malignancy. The retrospective study which was

conducted in 2011-2014 found 119 women with 121 NMLs with available histopathologic or

sonographic follow-up (over 2 years) data. The studied variables in this study were clinical variables (patient's age, symptoms, and mammographic density), ultrasound findings (distribution and associated features, e.g., calcification, architectural distortion, and ductal changes), and histopathologic data. Results of the 121 NMLs showed that 88 (72.7%) were benign and 33 (27.3%) were malignant. Malignancy was significantly associated with palpability (p-value < 0.001). Mammographic findings (frequent calcifications combined with asymmetry) and sonographic distribution (linear-segmental) and associated features (associated calcifications (p-value = 0.019) or architectural distortions (p-value = 0.015)) on ultrasound were significantly different between benign and malignant lesions (p-value < 0.001, p-value = 0.004, and p-value = 0.001, respectively) (11).

The ultrasound parameters derived based on the literature and clinical experience in daily

basis. The six ultrasound parameters were chosen because they are the most distinct variables in

ultrasound to evaluate the thick duct lesions.

Table 1. The sonographic characteristics and outcome among previous studies

Author	Year	Imaging	Imaging parameter			Outcome		Results		5
		modality								
Kim,	2010	US	ductal	location,	size,	malignant	and	54	lesion	which

K.W., et			margin, intraductal	benign	divided into 46
al			echogenicity, presence of	mammary duct	benign lesions and 8
			an intraductal nodule,	ectasia	malignant lesions,
			calcification, ductal wall		was significantly
			thickening, and echo		associated with
			changes of the		malignant duct
			surrounding breast		ectasia
			parenchyma		
El	2015	US and	Ultrasound assessed	intraductal	46 malignant masses
Sheikh,		mammo	about the mass, distance	mass to be	were significantly
H., et		graphic	from the nipple, pattern	associated with	correlated with
al.,		จุ 1 C HU	of duct filling by the	malignancy	ultrasound
			mass, involving the		
			branch ducts, and		
			presence of abnormal		
			axillary lymph nodes		
Kim,	2013	US	symptoms, personal	intraductal	Among 8% of the

W.H., et			history of breast cancer,	mass as the	total malignant
al			larger size of mass,	predictors of	masses breast
			complete filling the duct,	malignancy	showed that
			and involving the branch		malignancy was
			duct		significantly
					associated with US
					parameter
Park,	2017	US	distribution and	non-mass	Breast NMLs on
J.W., et			associated features	lesion (NML) on	ultrasound showed
al			(calcification,	clinical and	high risk of
			architectural distortion,	radiological	malignancy
		จุ 1 C HL	and ductal changes)	finding and	
				correlated with	
				malignancy	

B. Clinical risk factor in in breast ductal change lesion

Setting became important to study in ductal change lesion since the lesion was hardly

find in women without symptoms. However, the study from Guo et al found that malignant

The study also stated that very limited knowledge on uncommon lesions finding in asymptomatic women, however about 2.8% of malignancy was constituted by (12). The sign and symptoms which commonly appeared in women were palpable lumps and nipple discharge (1). However, the incidentally detected symptoms in asymptomatic women need careful imaging surveillance (12). In this study setting divided into three setting corresponded to the daily practice findings, includes screening, women with symptoms, and women with previous cancer history.

intraductal masses were more often associated with symptoms and a personal history of cancer.

Patients' age correlated with the incidence of breast cancer. In the study from Bae et al

omen under 50 years old had a significantly increased frequency of additional cancer detection

by pre-operating MRI, compared with women more than 50 years old with OR 3.3; 95% CI 1.2-9.2;

p-value = 0.02). In the same study, age at diagnosis was an independent risk factor associated

with higher frequency of additional cancer detection by MRI with younger women (< 50 years)

had 3.2-fold higher frequency of cancer detection (13).

Breast malignancy in women consistently found in left breast than in the right breast

(14). At least 5% difference in cancer incidence found in left breast than in right breast (14, 15).

This predisposition highly associated with genetic factors rather than breast size (14). The

occurrence pattern of breast malignancy especially in early lesion provide the development of detection and diagnosis.



Chulalongkorn University

CHAPTER III

RESEARCH DESIGN AND METHODOLOGY

3.1 Research Questions

1. What are the association between cyto-histology finding and the ultrasound characteristics

as parameter predictors of the ductal change lesion?

2. Does the predictive model have good performances for predicting proliferative lesion in

ductal change lesion found in ultrasound?

3.2 Research Objectives

1. To identify the pertinent characteristics as parameter predictor (internal nodularity, mixed

echoic wall, calcification, peripheral location, vascularity, and ductal diameter) for focally

thick duct lesion found in ultrasound

2. To determine the pertinent characteristics of breast sonographic duct changes lesion that

UHULALONGKORN UNIVERSIT

correlate with proliferative lesions

3. To develop the prediction model for focally thick duct lesion found in ultrasound

3.3 Research Hypothesis

- 1. The ultrasound characteristics of duct changes have associations with proliferative lesion
- 2. The predictive model has good performances for predicting proliferative lesion

3.4 Conceptual Framework

The scope of the study based on ultrasound characteristic and cyto-histologic finding:

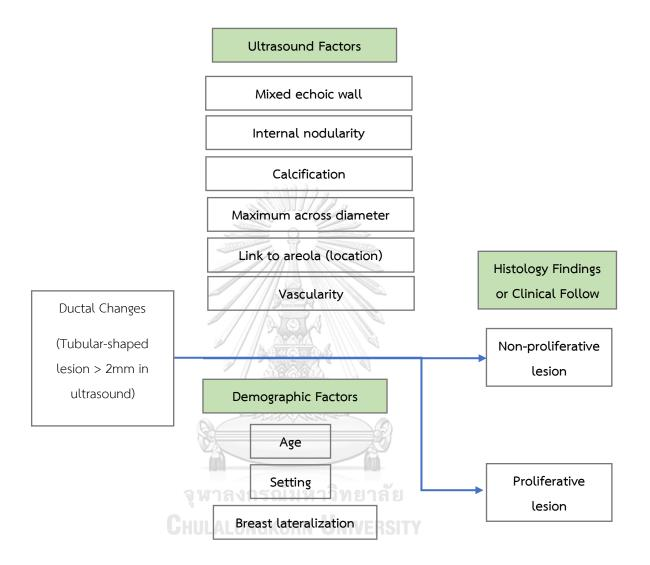

Figure 1. Conceptual framework

3.5 Keywords

Ductal lesion, proliferative, ultrasound, breast cancer, vacuum-assisted fine needle

aspiration

3.6 Operational Definitions

A. Identification of focally thick duct lesion in ultrasound

- Focally thick duct lesion identifies as a single or branched tubular-shape structure

represent as ductal system in the breast, which is focally found in ultrasound

examination (Fig. 2)

- Criteria:
 - 1. Ultrasound images contains two planes of ductal views with different configuration and found duct features with at least one plane have duct features (Fig. 3)
 - **พ.ต.สงกรณ์มหาวิทยาล**ัย
 - 2. Sonographic images supported any ductal features finding as association to

focally thick duct lesion

3. The suspected thick duct lesion which has any attributes that does not go

along with ductal configuration in term of shape and size in duct criteria should be excluded, for example diameter of the suspected lesion larger fatty lobule, nodule with marked lobulated margin, and diffuse prominent ducts

4. focally thick duct was found in area of the breast without any suspicion

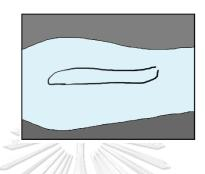

Figure 2. Ductal change has tubular-shaped structure, represent focally thick duct lesion

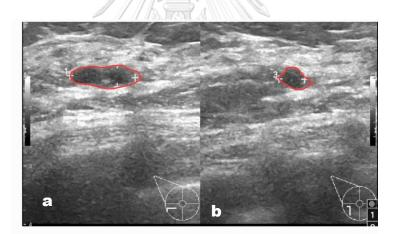

Figure 3. Two different planes of ultrasound examination (a, b). The procedure of detection on focally thick duct using ultrasound needs two different planes to confirm the configuration of tubular structure. Radial and anti-radial views to diagnose the entity.

B. Description of focally thick duct lesion in ultrasound

Focally thick duct assessed along with some parameter, there are following

parameters (4, 6):

a. Internal nodularity showed mild dilatation of the duct which contain echogenicity

as internal debris, solid mass, or ductal lining cell projection (9, 12), with anechoic

lumen of the duct and assessed using two different sonographic planes.

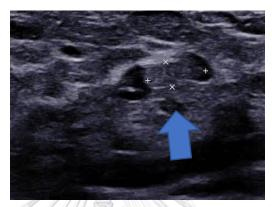

Figure 4. Internal nodularity in focally thick duct lesion

b. Mixed echoic wall, represent as thickened wall sign, showed the complexity or

bunch of ducts or in the affected area. It assessed by comparing ductal wall with by

fibro-adipose tissue by ultrasound (16) and ductal lumen.

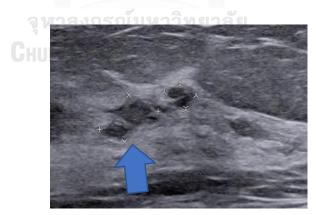

Figure 5. Mixed echoic wall in focally thick duct lesion

c. Calcification shows presence the accumulation of calcium salts in a body of lumen

of the duct. In some cases, real-time ultrasound is difficult to evaluate calcification,

thus need mammogram as additional tool.

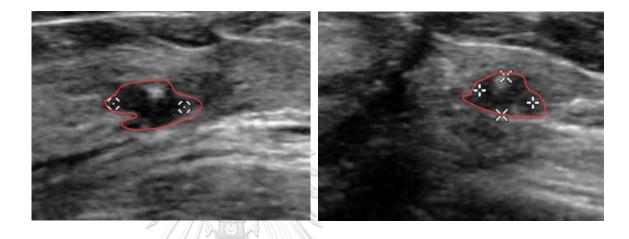

Figure 6 Calcification inside thick duct lumen

d. Vascularity shows presence or absence of the color doppler flow that represents

the feeding vessel in ultrasound. Additional color doppler image is warranted to

จุหาลงกรณ์มหาวิทยาลัย

show the vascularization activity around the focally thick duct.

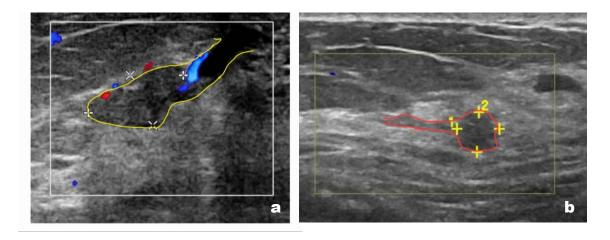

Figure 7. Thick duct lesion with hypervascularity (a) and without hypervascularity (b)

- e. Location of the duct that is evaluated by the region where the lesion lies, which is divided into central location defined as the subareolar and periductal areas, and peripheral defined as the upper outer quadrant, upper inner quadrant, lower outer quadrant, lower inner quadrant, and mid area. Location of the duct assessed by any linkage to areolar area within duct lies which represent any connection with areolar or not.
- f. Maximum across diameter is defined as maximum width of duct. For single duct, the diameter measurement used the maximum diameter of the duct. Whereas for bunch of ducts, the diameter measurement was done on the one biggest duct.

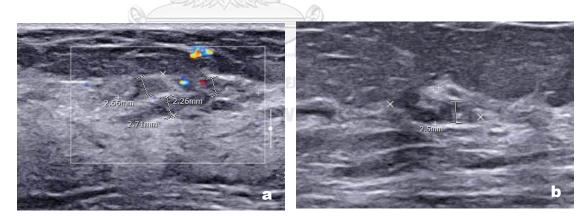

Figure 8. Thick duct in bunch of ducts, measure the biggest duct diameter (a). Thick duct lesion, measure the greatest diameter in single duct (b).

1. Clinical setting defines as the clinical status when the FNA procedure had done to the

index duct of the breast, which divided into three settings:

- Setting #1 is routine check-up/ clinical (without any symptom).
- Setting #2 is patient presented with suspicious mass or nipple discharge.
- Setting #3 is treated breast cancer patient on surveillance.
- 2. FNA abbreviates for fine-needle aspiration, is a biopsy technique using needle of gauge

22 or 23, and the biopsy yields sample that is prepared as cytology smear for cytologic

diagnosis (17). In this study, the cytologic diagnosis will be surrogate outcome. The cytology result is either suggesting of proliferative or suggesting non-proliferative lesions. Distinctive term that used in cytology result is substantial cellular aspirate which suggest proliferative lesions and pauci-cellular aspirates which suggest non proliferative lesions.

3. Proliferative lesions are breast diseases that have cellular proliferations/ increasing in number of cells. Proliferative lesion defines as histology verifying proliferative lesion or

malignancy (6, 17, 18).

4. Non-proliferative lesions, in this study, are changes in the breast that do not have cellular proliferation. The lesions involved some breast disease or self-recovered and non-changed in three-years period of follow up (6, 17, 18). Non proliferative lesion defines as cytology suggests non-proliferative lesion and clinical /imaging showed no progression over follow up 3-year period; or histology verifying non-proliferative lesion.

3.7 Research Design and Research Methodology

a. Research Design

Retrospective Cohort Study

b. Population and Sample

Population

Patients who undergone fine needle aspiration biopsy guided by ultrasound at

King Chulalongkorn Memorial Hospital from January 1, 2015, until December 31,

2017.

- Inclusion and Exclusion Criteria
 - 1. Inclusion criteria
 - a. Women, age > 17 years old.
 - b. Had records of cytology reporting from FNA of breast lesion done

under direct ultrasound guidance at focal thickened duct in the years

2015 - 2017.

- c. Had corresponding ultrasonogram that available at the time of study.
- d. Had medical records, pertinent surgical pathology and/or follow up

data for at least three years since the first-time date of FNA procedure

of study.

e. Had cyto-histology result from the cytology examination from US-FNAB

or histology examination from surgical specimen.

- 2. Exclusion criteria
 - a. Ultrasonograms were not meet the criteria of thickened duct lesion.
 - b. Final pathology results did not explain the index focal thickened duct

lesion.

c. The follow up data of ultrasound did not complete (less than three

years follow up) for the non-surgical patients.

c. Sample Size Calculation

Data collection was be done to build a regression model as a predictive tool on

proliferative lesion as the final outcomes. According to the rule of thumb, potential

associated factors are identified using recommended method, 10 events per predictor

variable (19). In this study, there are 9 factors, hence, number of events needed is 9 x 10

= 90 events.

Previous epidemiological study of Silvera and Rohan showed that the prevalence of benign proliferative epithelial disorders was 15-64% (20). Another sonography study that took concern in intraductal mass showed 62.21% prevalence of the lesions (10). Assumed 10% rate of missing data, thus the sample size needed is this study is (90/0.64) / (1-.01) = 157.

Proliferative lesions define as cellular proliferations or increasing in number of

d. Outcome Measurement

cells in breast biopsy resulting in physiologic or pathologic breast diagnosis (6, 17, 18). The proliferations can be benign proliferative epithelial (ductal epithelial hyperplasia) and atypical proliferative (papillary neoplasm, ductal carcinoma in situ, invasive ductal carcinoma) (6, 17, 18). Breast biopsy involved some methods such as fine needle biopsy, core needle biopsy, vacuum assisted biopsy, while in this study focused on the vacuum assisted biopsy guided by ultrasound. In this study, proliferative lesion defined using two methods. Firstly, the histology verifying proliferative lesion or malignancy using specimen from the surgical procedure. Secondly, the proliferative lesion in cytology finding in biopsy then followed up to be stable lesion in the end of observation time would be concluded as proliferative lesion.

Non-proliferative lesions, in this study, were changes in the breast that do not have cellular proliferation. The lesions encompassed duct ectasia, fibrous change, fibrocystic change, scar, self-recovered and non-changed in three-years period of follow up (6, 17, 18). Non proliferative lesion defined as cytology suggests non-proliferative lesion from the cytology, histology, and follow study. Non-proliferative outcome suggested from the cytology result from biopsied lesion and clinical/imaging showed no progression (regression) over follow up 3-year period; or histology verifying nonproliferative lesion.

The surrogate outcome from cytology results used to assist the final outcome. In this study, cytology outcome was divided into four groups, viz. high, moderate, low, and scant cellularity. The high and moderate cellularity assigned as proliferative lesion in the end of follow up period, whereas the low and scant cellularity assigned as non-

proliferative lesions. For the patients who had surgery in the end of follow up period,

the histology result counted as the final outcome.

จุหาลงกรณ์มหาวิทยาลัย

Candidate predictors	Range	Types of Data	Descriptions
Age	17-90	continuous	Age at data collected. In the
			analysis patient age was
			described as <50 and \geq 50 years
			old

Table 2. The characteristics of potential focally thick duct predictors and outcome

Setting	1,2,3	categorical	1 = routine check-up, 2 =
			patients with suspect cancer or
			nipple discharge, 3 = treated
			cancer patients
Breast lateralization	1,2	categorical	1 = right, 2 = left
Internal nodularity	0,1	categorical	1 = present, 0 = absent
Mixed echoic wall	0,1	categorical	1 = present, 0 = absent
Calcification	0,1	categorical	1 = present, 0 = absent
Vascularity	0,1	categorical	1 = present, 0 = absent
Lies in peripheral	0,1	categorical	1 = present, 0 = absent
location			
Maximum across	2-12	continuous	the width of single duct or the
diameter			width of the greater duct for
			bunch of ducts in mm
Histology result	0,1	categorical	1= proliferative lesion, 0 = non
			proliferative disease

3.8 Data collection

Research Protocol

1. Protocol registration

The study has been reviewed and approved by Institutional Research Ethical Board Committee, IRB No. 666/63 and COA No. 1473/2020. Besides, the permission be sought from the director of King Chulalongkorn Memorial Hospital and Chulalongkorn Research Hospital Unit to use hospital data to be processed. Any information revealing the subjects' identities is avoided.

2. Recruitment

Patients, who met with the eligibility criteria, enrolled to the study retrospectively by reviewing online medical record chart of fine needle aspiration biopsy guided by ultrasound result and cyto-histologic result of King Chulalongkorn

Memorial Hospital from January 1, 2015, to December 31, 2017.

Patient breasts were registered. The patient who had one index lesion in one

breast, the clinical and imaging data analyzed on that breast. If there were more

than one lesion in the breast, the one that was the most distinct would be the

chosen index lesion. If a patient had index lesions in both breasts, only one lesion

included into the analysis with random selection.

3. Data collection and management

- Firstly, Pathology Assistant handled the patients' list from the online hospital record (breast cytology archival in years 2015, 2016, 2017) according to research period to the principal investigator (PI).
- The PI screened patients who met with eligibility criteria, then collect data for

baseline characteristics of patients' breast and ultrasound imaging results. The imaging data compiling under supervision of the radiologist expert. Data recorded were included age, date of examination, and history of breast cancer. Result from the FNA guided ultrasound collected for the index thick duct including internal nodularity, mixed echoic wall, ductal location, calcification, maximum across diameter, and any vascularity. Besides, result from cytology

and histologic finding reviewed by pathologist and authorized for the follow up

จุหาลงกรณ์มหาวิทยาลัย

on online medical record. Case record form used to record all of patients' data

and any identification of the patients (name, ID number, etc.) were not

appeared. Panel review was conducted to minimize the risk of bias due to

subjectivity in imaging results, likewise the patients were anonymous to protect

the right and maintain patients' confidentiality.

• Data collection was done by the research team and data management handled

by the PI. The research team consist of the PI and qualified physicians of Queen

Sirikit Centre for Breast Cancer (QSC), King Chulalongkorn Memorial Hospital, as

well as the staff assistant of the Pathology Department.

• Consensus protocol:

The ultrasound characteristics data was collected based on the panel

review to fill out the case record form of the ductal characteristics. On the

panel review, the final decision of sonographic ductal change according to the

operational definition was made.

• The researcher used keywords "breast" and certain period to search the

patients. All the patients' records were reviewed against the eligibility criteria

thus avoid selection bias. Only eligible patients were included in the study then

were reviewed for the clinical and sonographic parameters. After the consensus,

จุฬาลงกรณมหาวิทยาลัย

the cytology and histology results were done blindly. The decision was done by

the expert in each field.

3.9 Data Transformation

Data collection process:

Patients' selection based on the eligibility criteria from King Chulalongkorn Memorial Hospital online database. Fill up the data of patient's breast from ultrasound imaging data (cannot be printed)



Data collection of ultrasonography

result by panel review

Data collection of cytology-histology results under reviewed

by the pathologist doctor using hospital database

จุฬาลงกรณ์มหาวิทยาลัย C<u>HULALONGKORN UNIVERSITY</u>

Data collection from the follow up results under reviewed

by the pathologist doctor using hospital database

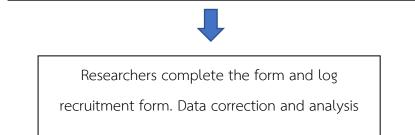

Figure 9. Flow Chart in Data Collection Process

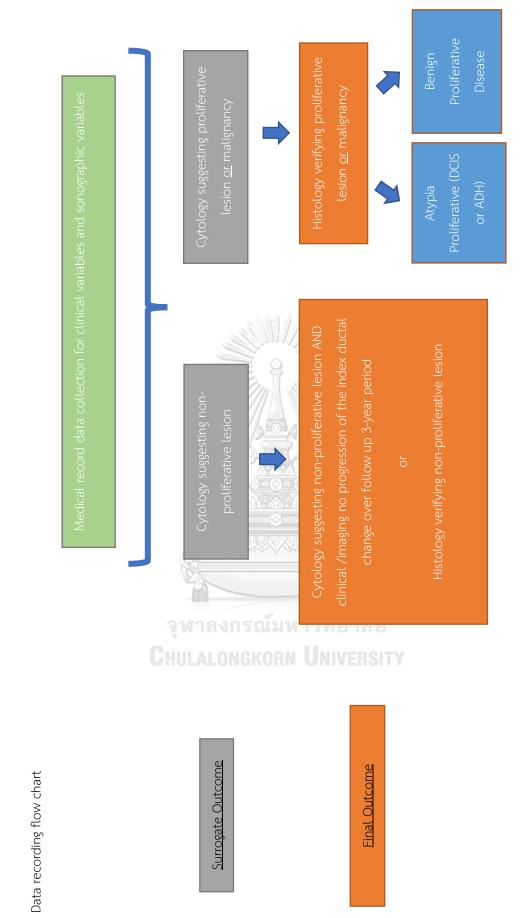

Figure 10. Data recording flow chart

3.10 Data Analysis

summarize the histologic and breast ultrasound characteristics, as well as patients'

Demographic and baseline variables were presented using descriptive statistics to

characteristics, as follows:

Measurement data expressed as the mean ± Standard Deviation (SD) for continuous

variables.

Measurement data employed as the frequencies (n) and percentages (%) for categorical

variables.

Regarding the study objective, univariable analyses for comparisons in proportions was conducted along the p-value. The Chi square test and independent t-

test were used to determine factors associated with proliferative lesions.

The predictive model using binomial logistic regression was generated to

determined factor associated with the final outcomes. Nine independent variables were

included into the regression model. To develop and validate a model for proliferative

lesions, all subjects were analysed:

Univariable analysis used to start the model development, to determine factors

associated with the proliferative lesions, such as independent t-test and Chi-square

test which produce crude odds ratio (OR) and 95% CI. Variables with univariable p-

- A rigid parsimonious regression model generated by only included independent variables with p-value < 0.05 which kept in the final model. A risk score ($z = b_0 + b_1x_1 + b_2x_2 + ... + b_px_p$) was developed based on regression coefficient (b) from the final logistic regression model. Adjusted OR and 95% CI were reported as the result.
- Multicollinearity among independent variables in the model was evaluated using variance inflation factor (VIF).
- Goodness of fit test for the final model was assessed using Hosmer-Lemeshow chi-

square test which test the agreement between predicted probabilities based on the model and actual observed probabilities.

All data analysis was conducted using Stata version 15.1 (StataCorp, College Station,

Texas, USA, serial number 301506268458 licensed to MDCU).

3.11 Ethical Consideration

All procedures performed in studies involving human participants in accordance with the

ethical standards of the institutional and/or national research committee and with the 1964

Helsinki Declaration and its later amendments or comparable ethical standards. The approved

proposal for ethics approval from the Ethics Committee from Faculty of Medicine, Chulalongkorn

University has been waived. This research fulfilled the ethical consideration as follows:

1. Respect for persons – Data collected without name or surname of the patients to ensure

the data will be kept safely and de-identified before analysis. Hospital ID number used

for tracking the laboratory and ultrasound result and would not appear in any

documentation.

2. Beneficence – Result of the study presented in general, not as individual data. The study

will be benefit for the physician and patients for the diagnosis and treatment care plan.

3. Justice – eligibility criteria are appropriate for representing the target patients.

Letter asking for permission to use Hospital data to the director of King Chulalongkorn

Memorial Hospital and Chulalongkorn Research Hospital Unit had been processed.

จุหาลงกรณ์มหาวิทยาลัย

3.12 Limitation

UNULALUNGKURN UNIVERSITY

The study design was retrospective descriptive study which use secondary data

as the source of data collection. Some ultrasound images were difficult to evaluate since

ultrasound examination was an operator-depended and real-time procedure.

3.13 Expected Benefits and Application

The result of the study showed relationship between ductal lesion in breast

ultrasound and proliferative disease from the cyto-histology result in women, this can

used by:

1. The radiologists can make specific assessment about the ductal changes in

breast ultrasound more precisely.

2. The specific assessment can be used to formulate more efficient and effective

communication tools to the referring physician clearly and consistently.

3. The result of the study can assist the radiologists to make final assessment and

specific management recommendation. It may avoid further unnecessary procedure of US-FNA in patients having probability of breast abnormality, thus

can be lessen the burden of patients.

3.14 Obstacles and Strategies to Solve the Problem

Since the vacuum-assisted fine needle aspiration biopsy guided by ultrasound is

an operator-depended procedure and real-time procedure, the result might be

subjective. Thus, it needs complete recording in ultrasound assessment including

different plane of the probe to minimize it.

CHAPTER IV

RESULTS OF THE STUDY

A. Demographic Data

A total of 1,789 patients were enrolled in this study between period of three years, from

January 2015 until December 2017. The study was carried out at The Queen Sirikit Breast Cancer

Centre, King Chulalongkorn Memorial Hospital, Bangkok, Thailand. In details, there were 539

patients in 2015; 541 patients in 2016; and 709 patients in 2017. During the review process of

1,789 recruits, 1,315 patients were excluded due to uncomplete data and different target lesion

on FNAB such as mass, cyst, nodule, and other lesions (seroma, lymph node, focal shadow, etc).

The results of ultrasound disclosed a positive thickened duct lesion among 390 patients were

shown in figure 10 and 11.

All patients were subjected to do breast ultrasonography and undergone ultrasound

guided fine needle aspiration biopsy. About 390 patients of the FNA biopsy guided ultrasound had cytology result from the procedure. After comprehensive review for the ultrasound examination follow up test until three years and any histology report from the previous surgery, there were 210 index lesion who assessed for the pathology examination for proliferative lesion

from 199 patients.

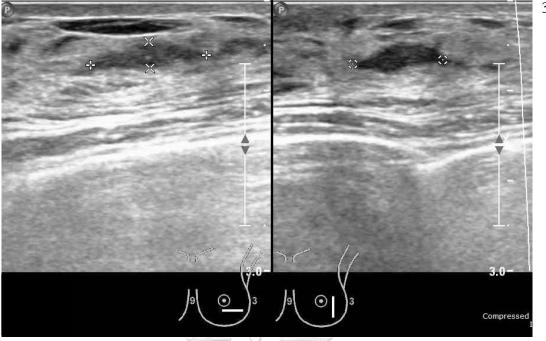

Figure 11. Ultrasonography of lower outer quadrant of the left breast. Simple tubular shape of

the focal thickened duct lesion shown on the two planes

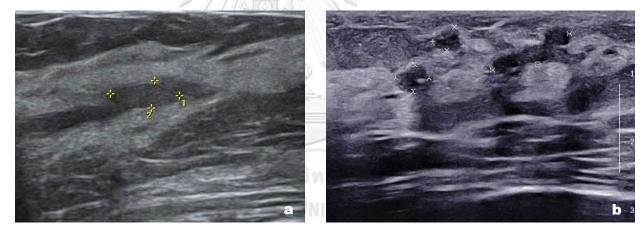

Figure 12. Ultrasonography of right breast. Intraductal nodule with focal thickened duct lesion found on the region lower outer quadrant (a) and branched ductal lesion with calcification and saccular end (b)

36

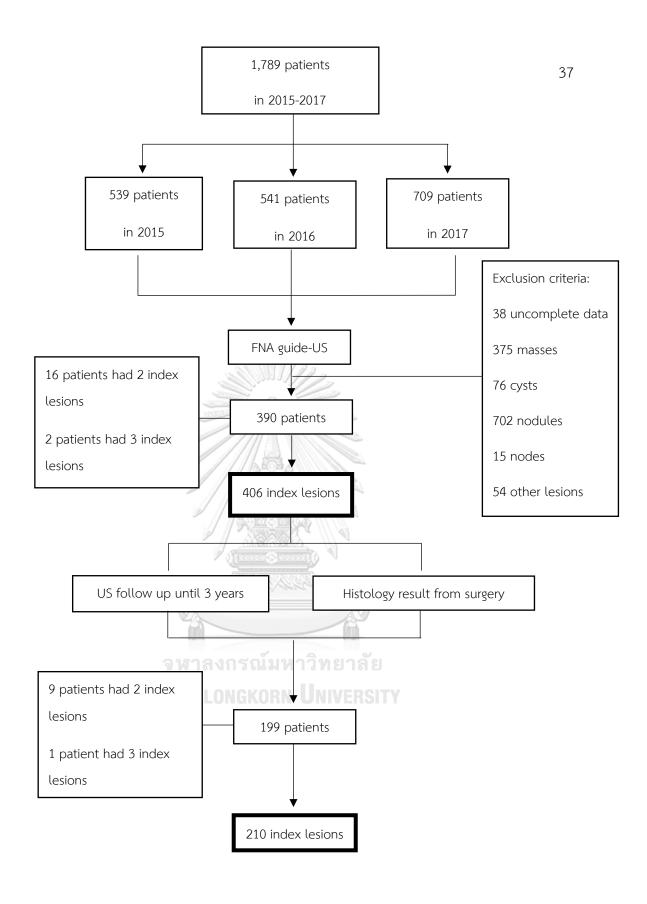

Figure 13. Study flow chart

Clinical baseline data among 199 patients from this study shown in table 3. Of 199 patients were females and the age ranged from 21 to 84 years old, with median age 49 years old. The mean age for the subjects was 50.46 with 10.86 standard deviation. Most of the patients came to the centre for screening or routine check-up without any symptoms, estimated 56.3%. About 44 (22.1%) of the patients were come for diagnosis or follow up of the former suspicious mass, lesion, or nipple discharge and 21.6% patients were treated breast cancer or patients on treatment who come for surveillance. Most of the patients came to the center because of the palpable mass as the symptom about 14.1%, while about 5.5% came due to nipple discharge.

Baseline Data Mean ± SD or number (%) Total (n=199) Age (year) 50.46 ± 10.86 Mean \pm SD Median (Q1, Q3) 49.0 (21, 84) 93 (46.7%) ≥ 50 < 50 106 (53.3%) Setting #1 112 (56.3%) #2 44 (22.1%) #3 43 (21.6%)

Table 3. Clinical baseline characteristics of 199 patients

Symptoms

Palpable mass	28 (14.1%)
Nipple discharge	11 (5.5%)
Both of palpability and nipple discharge	2 (1.0%)
Nipple ulcer	1 (0.5%)
Mastalgia	2 (1.0%)
None (screening)	112 (56.3%)
Previous breast cancer	43 (21.6%)

Baseline data among 210 index lesions from this study shown in table 4. Lesions were

almost equally laid in both breasts, around 109 (51.9%) lesions were found in left breast,

whereas 101 (48.1%) lesions in the right breast. The fine needle aspiration biopsy guided

ultrasound mostly done in central region of the breast, especially in subareolar or peri-areolar

area and upper outer quadrant of the breast around 26.2% and 24.8%, respectively. The least

area of the lesions to be found were lower mid area, mid inner area, and lower inner quadrant,

about 3.3%, 3.3%, and 2.9%, respectively. Most of the patients was diagnosed on BIRADS system

score 4. More than half of the patients were BIRADS 4A about 156 patients, then BIRADS 4B were

10 patients (21.0%).

Baseline Data	Mean ± SD or number (%)
	Total (n=210)
reast lateralization	
Right	101 (48.1%)
Left	109 (51.9%)
esion's region	
Central area	55 (26.2%)
Lower inner quadrant	6 (2.9%)
Lower mid area	7 (3.3%)
Lower outer quadrant	22 (10.5%)
Mid inner area	7 (3.3%)
Mid outer area	17 (8.1%)
Upper inner quadrant	15 (7.1%)
Upper mid area	29 (13.8%)
Upper outer quadrant	มหาวิทยาลัย 52 (24.8%)
urgery	RN UNIVERSITY
Excision or mastectomy	76 (36.2%)
Follow up study for stable lesion	134 (63.8%)
IRADS	
2	2 (0.5%)
3	8 (3.8%)
4A	166 (79.1%)

Table 4. Clinical baseline characteristics of 210 index lesions

4B	10 (21.0%)
4C	7 (3.3%)
5	7 (3.3%)

Table 5 described baseline ultrasound data from 210 index lesions. The ductal lesion was classified into six parameters. Internal nodularity present in two third of all index lesions, around 65.7%. Mixed echoic wall found in 86 patients (41.0%). The data showed that 83 (39.5%) of the patients had internal calcification. Minority of the duct showed feeding vascularization about 74 (35.2%) from the ductal index lesions. Majority of the index lesions laid on the peripheral side of the breast, about 145 (69.0%) and only 65 (31.0%) in the central area. The caliber of the ductal diameter was divided into four groups, 2-3.99 mm with 82 patients (39.0%), 4-5.99 mm with 96 patients (45.7%), 6-7.99 mm with 26 patients (12.4%), and more than 8 mm with 6 patients (2.9%), respectively. The mean of the diameter was 4.50 with 1.43 SD.

Table 5. Baseline ultrasound characteristics of 210 lesions

Baseline Data	Mean ± SD or number (%)
	Total (n=210)
Internal nodularity	
Absent	72 (34.3%)
Present	138 (65.7%)

Mixed echoic wall 124 (59.0%) Absent Present 86 (41.0%) Calcification 127 (60.5%) Absent 83 (39.5%) Present Vascularization 136 (64.8%) No Yes 74 (35.2%) Location Peripheral 145 (69.0%) Central 65 (31.0%) Width 4.50 ± 1.43

The histology findings from 210 index lesions described in table 6. The cytohistological

parameters were defined into two categories, 71 (33.8%) proliferative lesions and 139 (66.2%) non proliferative lesions. Proliferative lesion comprised of malignant proliferative lesion 8.6% and benign proliferative lesion 25.2%. There were four types of surrogate outcome resulted by cytology examination from FNA biopsy which majority was scant cellularity, about 110 lesion

Baseline Data	Mean ± SD or number (%)
	Total (n=210)
nal outcome	
Non proliferative lesion	139 (66.2%)
Proliferative lesion	71 (33.8%)
Malignant proliferative lesion	18 (8.6%)
Benign proliferative lesion	53 (25.2%)
irrogate outcome	
Scant cellularity	110 (52.4%)
Low cellularity	41 (19.5%)
Moderate cellularity	30 (14.3%)
High cellularity	29 (13.8%)

Table 6. Baseline histology parameters of 210 index lesions

B. Factors associated with proliferative lesions

Table 7 displayed result from a Chi Square Test on each ultrasound characteristic to show any correlations with the proliferative lesion. The ductal lesion vascularization was the only ultrasound parameters which had correlation with the cytohistological result with 0.004 (p-value). Whereas the rest of the radiological characteristics such as internal nodularity, mixed echoic wall, calcification, peripheral location of the duct, and diameter of the duct did not have any correlation with the cytohistological result, with p-value 0.895; 0.480; 0.759; 0.255; and 0.309, respectively.

Ultrasound	Number of	Number of non- proliferative	p- value
characteristics	proliferative lesions	lesions	
Internal nodularity		J	
No	24	45	0.895
Yes	44	86	
Calcification			
No	40	80	0.759
Yes	28	51	
Mixed echoic wall			
No	38	80	0.480
Yes	30	รา 1วิทยาลัย	
Vascularization	Chulalongkorn	University	
No	36	96	0.004
Yes	32	35	
Lies in peripheral are	a		
No	24	36	0.255
Yes	44	95	
Width of duct	4.42 ± 1.41 (4.18-4.67)	4.64 ± 1.44 (4.29-4.99)	0.309*

Table 7. Association between US parameters and cytohistological result on 199 index lesions

*Unpaired t test for continuous diameter variable only

C. Development and validation of the model for proliferative lesion

The dataset was analyzed into three parts: univariate analysis, multiple multivariate analysis, and. proliferative lesion risk equation generating. The dataset was contained 199 index lesion which used six ultrasound parameters and three demographic parameters to identify which

factors related to proliferative lesion.

1. Univariate Analysis

The dataset was obtained to develop proliferative lesion model. Nine potential prognostic variables, including internal nodularity, mixed echoic wall, calcification, vascularization, width of the duct, peripheral location, age, breast lateralization, and clinical setting was analyzed in univariate analysis. Based upon a univariable analysis, three factors were found to be statistically significant, viz. vascularization, age, and setting with p-value <0.001, 0.15, and 0.04,

respectively (table 8).

Table 8. Univariate analysis of factors associated with proliferative lesion (n=199)

Predictors	Crude OR	95% CI	p- value
Internal nodularity	0.95	0.51, 1.77	0.89
Calcification	1.09	0.60, 1.99	0.75
Mixed echoic wall	1.23	0.68, 2.24	0.48
Vascularization	2.43	1.30, 4.57	<0.001

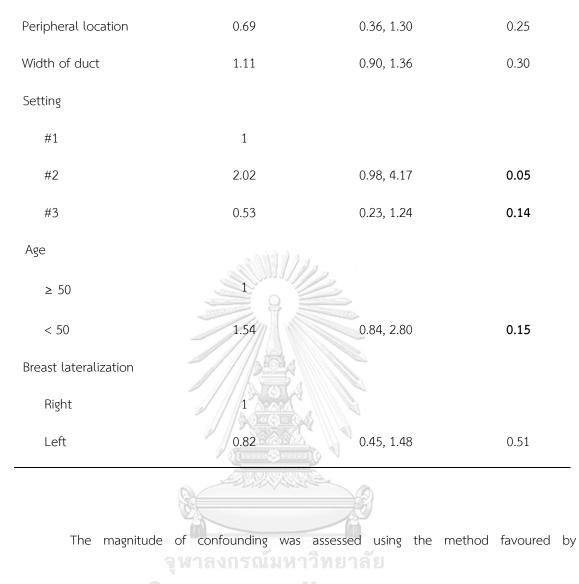

biostatisticians. A factor that makes the difference between crude and adjusted odds ratio of more than 10% would be considered as confounder. Vascularization appeared as fixed variable among all predictors. All parameters did not show any difference more than 10%. However, age and setting showed the highest difference in odds ratio compared to the rest of variables.

Magnitude of confounding = $\frac{ORcrude - OR \ adjusted}{ORadjusted}$

Predictors	Crude OR	Adj. OR	Adj. OR of	Change
	(95%CI)	(95%CI)	vascularization	of OR
			(95%CI)	(%)
Vascularization	2.43 (1.31, 4.50)	-	2.43 (1.31, 4.50)	-
Mixed echoic wall	1.23 (0.68, 2.24)	1.16 (0.63, 2.13)	2.41 (1.30, 4.45)	0.82%
Calcification	1.09 (0.60, 1.99)	1.05 (0.57, 1.93)	2.43 (1.31, 4.49)	0%
Width of duct	1.11 (0.90, 1.36)	1.08 (0.88, 1.33)	2.39 (1.29, 4.42)	1.67%
Internal nodularity	0.95 (0.51, 1.77)	1.01 (0.54, 1.90)	2.44 (1.31, 4.51)	-0.40%
Peripheral location	0.69 (0.36, 1.30)	0.75 (0.39, 1.44)	2.37 (1.28, 4.40)	2.53%
Setting			2.29 (1.22, 4.28)	6.11%
#2	2.02 (0.98, 4.17)	1.89 (0.91, 3.91)	-	-
#3	0.53 (0.23, 1.24)	0.54 (0.23, 1.27)	-	-
Age group	0.76 (0.41, 1.42)	1.30 (0.70, 2.41)	2.30 (1.22, 4.31)	5.65%
Breast lateralization	0.82 (1.31, 4.50)	0.82 (0.45, 1.50)	2.43 (1.31, 4.50)	0%

Table 9. Crude odds ratio, adjusted odd ratio and change of odds ratio for proliferative lesion by predictors

In multivariate analysis, peripheral location and type of setting are excluded due to greater AIC (p-value > 0.05). As the result, only one parameter is selected in the final model. Vascularization shows as the fixed predictor in all models.

		Model 1			Model 2			Model 3	
Predictors	q	Adj. OR	p-value	م	Adj. OR	p- value	٩	Adj. OR	4
		(95%CI)			(95%Cl)			(95%CI)	value
Internal nodularity	I	ନ୍ CHI	ı	'	1	ı	ı	I	I
Mixed echoic wall	I	- หา มL4		1		ı	ı	I	I
Calcification	ı	ลง เL0	-		1 Black				
Width of duct	I	กร NG					I	I	I
Vascularization	0.89	2.43 (1.31, 4.50)	0.004	0.83	2.30 (1.22, 4.31)	0.009	0.79	2.21 (1.16, 4.19)	0.015
Peripheral location	I	IM IM RN	22				ı	I	I
Setting		าวิา ปห				Ja			
#2	I	A SJ ^	-	ŀ		I	0.62	1.87 (0.90, 3.87)	0.08
#3	I	ม กลัง RS	3			ı	-0.58	0.55 (0.23, 1.30)	0.18
Age group	I	IJ, ITY	ı	0.26	1.30 (0.70, 2.41)	0.40	0.16	1.17 (0.62, 2.22)	0.61
Breast lateralization	I	I	ı	I	I	I	ı	I	I
Constant	-0.98		<0.001	-1.10		<0.001	-1.07		<0.001
Pseudo R ²	0.43%		0.03	0.12%		0.03	6.01%		<0.001
Pearson test			<0.001			0.20			0.11
Hosmer-Lemeshow test			<0.001			0.45			0.74

Table 10. Multivariate logistic regression for model 1, 2, and 3

48

All models showed vascularization as the strongest predictor and adjusted to two other predictors, which is peripheral age and setting. In model 3, the focally thick duct lesion had higher risk to be proliferative lesion with adjusted OR of 2.10 compared to without feeding vascularization (95% Cl: 1.16, 4.19). If patient came from setting 2 and had age less than 50-year-old would have higher risk to be proliferative lesion with adjusted OR of 1.87 (95% Cl: 0.90, 3.87) and 1.17 (95% Cl: 0.62, 2.22), respectively. However, the focally thick duct lesion decreased the risk of proliferative lesion with adjusted OR of 0.55 in setting 3 (95% Cl: 0.23, 1.30). The prediction model is fit the data quite well with p-value from Hosmer-Lemeshow test was 0.74 and Pearson test of goodness of fit was 0.11 (Table 10). However, the variables age and setting might be confounding factors (Table 9).

 $Z = -1.07 + 0.79^*$ vascularization + 0.16*age <50-year-old + 0.62 (if setting 2) -

0.58 (if setting 3)

Setting	Z
#1	-1.07 + 0.79*vascularization + 0.16*age <50-year-old
#2	-1.07 + 0.79*vascularization + 0.16*age <50-year-old + 0.62
#3	-1.07 + 0.79*vascularization + 0.16*age <50-year-old - 0.58

The discrimination ability of final logistic regression was evaluated using ROC curve. ROC curve was applied to define the effect of cut point for predicted probability of proliferative lesion on sensitivity and specificity which showed area under ROC curve (c-statistics) of 0.601 for model 1 (Figure 14), 0.625 for model 2 (Figure 15), and 0.671 for model 3 (Figure 16). Figure 17 showed the comparison of all models in ROC curve with p-value 0.028. The graph showed ROC area 0.601 (95%CI 0.53, 0.67) for model 1, ROC area 0.625 (95%CI 0.54, 0.70) for model 2, and ROC area 0.671 (95%CI 0.59, 0.74) for model 3.

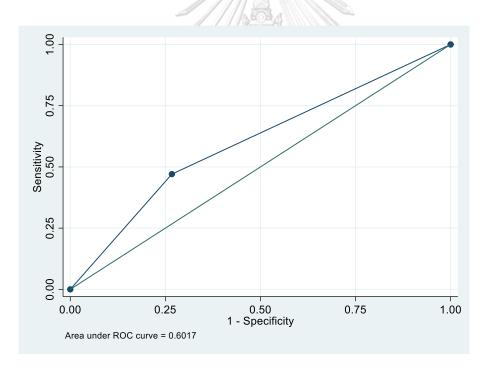

Figure 14. ROC curve for model 1 probability of proliferative lesion among 199 index lesions

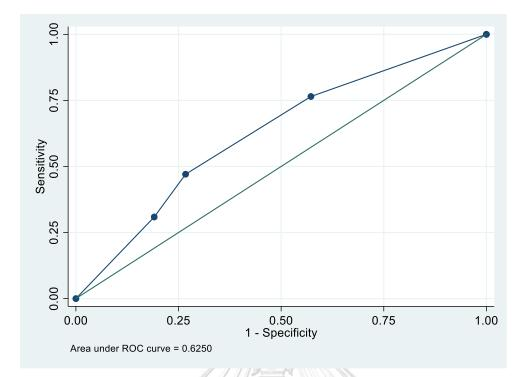

Figure 15. ROC curve for model 2 probability of proliferative lesion among 199 index lesions

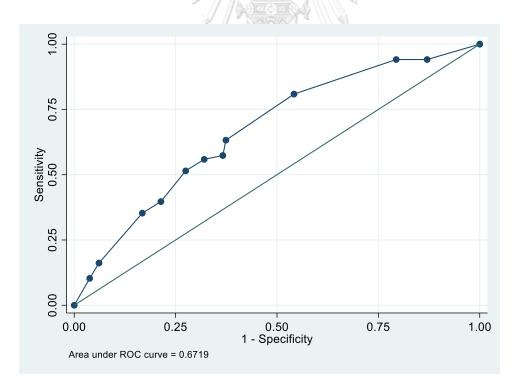

Figure 16. ROC curve for model 3 probability of proliferative lesion among 199 index lesions

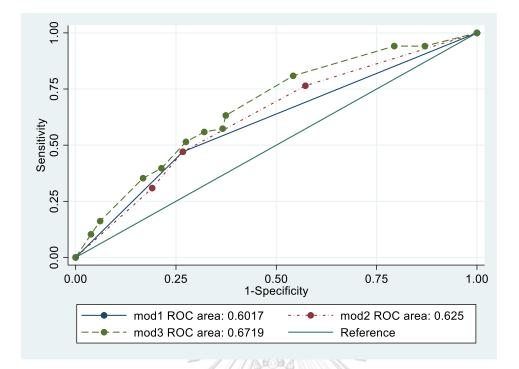

Figure 17. ROC curve for three models' probability of proliferative lesion among 199 index lesions

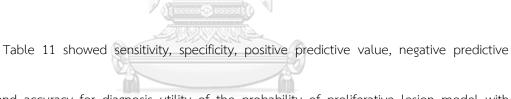

value, and accuracy for diagnosis utility of the probability of proliferative lesion model with

vascularization. Model 1 showed sensitivity of 45.9% and specificity of 72.8%, respectively.

Table 11. Diagnostic value of final logistic regression model for model 1

ROC area 95% CI	0.594 (0.525, 0.662)	
Sensitivity (%) 95% Cl	45.9% (34.3, 57.9)	
Specificity (%) 95% Cl	72.8% (64.5, 80.1)	
LR + (%) 95% CI	1.69% (1.17, 2.44)	

LR - (%) 95% CI

0.743% (0.588, 0.93)

47.9% (35.9, 60.1)

PPV (%) 95% CI

NPV (%) 95% CI

71.2% (62.9, 78.6)



CHAPTER V DISCUSSION

A. Focally thick duct as ductal change lesion of the breast

The ductal change lesion is observed on the tubular entity on sonographic examination if only its transposal diameter more than two mm (1). The lesion is focally found on one area of the breast, then called focally thick duct lesion. Thus, focally thick duct lesion is a tubular-shape structure lesion found focally in the breast represent ductal system, with more than two mm in transposal diameter. This statement was parallel with the study by Ferris James et all stated that duct had tubular structure which normally collapsed and not visible with 1-2 mm in diameter (1). The number was set as cut off value to its minimum detection on high-resolution ultrasound. In expectation, the detection of malignant or pre-malignant lesion can be escalated in the tiny lesion.

Ductal change would present as focal area of dilatation due to obstruction in milk duct or peri-ductal inflammation (1). The imaging modality remained as the gold standard for evaluating the ductal system was ductography (1). However, ultrasound imaging appeared as new standard reference because of better resolution and availability (12). Ultrasound could be fruitful for assisted the diagnostic in biopsy procedure (17). MRI also used to evaluate ductal lesion. MRI can be advantageous since it could show the ductal extend from the nipple until terminal duct if any abnormality appeared as the enhancement even without contrast injection. However, compared to the MRI examination on breast that has high sensitivity but low specificity, ultrasound result showed more prominent on the evaluation on breast ductal changes (21).

The ductal change lesion typically found in patient who present with palpable mass and/or clear or bloody nipple discharge (1, 12). Women with focal asymmetry in routine screening in mammogram were likely to be ductal lesion in follow up ultrasound examination

(12). Surveillance study after breast cancer treatment was warranted to discover of ductal lesion.

Biopsy was recommended for lesion detected on diagnostic studies that revealed as benign

papilloma, ductal carcinoma in situ or invasive ductal carcinoma (Figure 16 and 17) (12, 22).

จุหาลงกรณ์มหาวิทยาลัย

Figure 18. Focally thick duct lesion found from setting 1 (a) shown proliferative cytology examination. However, the lesion is proved as papillary lesion that not harmful and stable in ultrasound follow up (b).

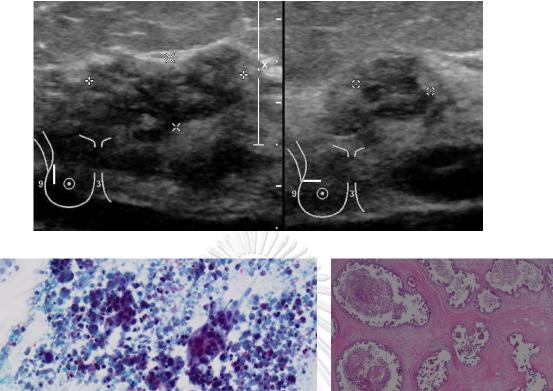

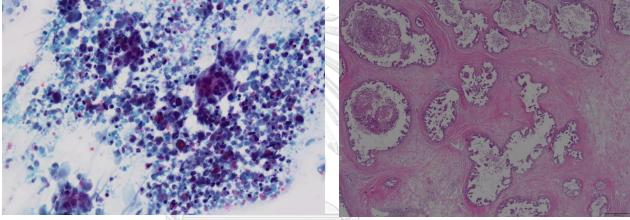

Figure 19. The focally thick duct lesion revealed as DCIS. The cytology showed high cellularity and histology showed ductal malignancy.

Vacuum assisted fine needle biopsy guided by ultrasound (FNAB) was commonly used in

our institution (23). The procedure could reach out the sub-centimeter lesion and diagnosed the breast malignancy earlier (22). Even though most of the cytology showed scant cellularity, proliferative result considerate as meaningful outcome to diagnosis breast disease. The pathology invasive ductal carcinoma (24). The FNAB is the part of the triple assessment which is the gold standard for evaluating the patients with palpable breast lesion, that consisted of clinical examination, imaging, and cyto-histological biopsy (25, 26). In detail, clinical assessment comprises patients' history including (age) and physical examination; radiological imaging such as ultrasound and mammography; and pathological analysis such as fine needle and core needle biopsy (27). This procedure was done to assess any symptomatic problem arising in breast, such as palpable lump, nipple discharge, or mastalgia (1). The biopsy assisted the evaluation on palpable breast lump to diagnose into benign or malignant lesion (28, 29). Since the symptoms could be manifested as broad range of breast disease such as fat necrosis, fibroadenoma, or abscess. Moreover, it might be emerged as invasive carcinoma (28).

B. Ultrasound parameters as proliferative lesion predictors

Ductal change lesion on the breast was poorly understood on breast imaging study (1,

Chulalongkorn University

11). This entity in ultrasound can be found as single focal lesion or multiple lesions, thus the

lesion can be identified as a single or branched tubular-shape structure. The ductal change lesion

should be focal in the change, means only certain area of the breast that affected not diffuse.

Even though its focal, the change can be occurred in multiple ducts either single tubular duct or

branching duct. Diffuse breast duct change might be due to hormonal change or ageing. Tubular-

structured lesion in ultrasound represent one pathologic condition in one duct or could be in one segment.

Thick duct lesion is a unique entity which has some characteristics in ultrasound. First, internal nodularity showed as a mild dilatation of the duct which contain echogenicity as internal debris, solid mass, or ductal lining cell projection (9, 12), with anechoic lumen of the duct and assessed using two different sonographic planes. The special character was found the crescent sign that indicates lesion inside the duct (intraductal nodule). This can be explained by the mechanism of nodule growth in one side of the tubal lumen, made remaining space into more anechoic or hypoechoic in ultrasound.

Secondly, mixed echoic wall, represent as thickened wall sign, showed the complexity or

bunch of ducts or in the affected area. The comparison of echogenicity in ductal wall with by

fibro-adipose tissue by ultrasound and its lumen was made to assess this parameter (16). Most of

the case revealed to be group of dilated ducts. The ductal thick wall might represent some

proliferation or inflammation process in that area.

Third, location will tell which ductal part involved into changes, which is very important

to see the ductal distribution where it can be more suspicious peripherally (30). Location of the

duct that is evaluated by the region where the lesion lies, to assess any linkage to areolar area

which represent any connection with areolar area. Since major duct lies on retro areolar or subareolar area, whereas terminal duct includes TDLU lies more peripherally which most of DCIS case initiated here. In the other word, ductal change lesion in terminal duct more worrisome since many breast malignancies start from this area. Need to be carefully examined about the surrounding area of the duct, since hyperechoic in surrounding area will tell any cell infiltration or

fibrosis in fibro-stromal area.

Fourth, calcification shows presence the accumulation of calcium in the lumen of the

duct. Sometimes real-time ultrasound is difficult to evaluate calcification, thus need

mammogram as adjunctive modality. Mammogram is established as the reference tool to

evaluate the calcification on the breast (31, 32). Mammogram will capture any focal asymmetry

or microcalcification in the ductal lesion, but this tool cannot visualize duct clearly. If

mammogram found calcification, then positive for the calcification finding on the lesion.

However, if mammogram did not find any calcification, then became doubtful for the

calcification finding.

Fifth, vascularity of the duct was assessed to evaluate any feeding vessel in ultrasound.

Using colour doppler image, the vascularization activity around the focally thick duct can be

easily found. Lastly, the maximum across diameter is defined as maximum width of ductal

change lesion. The suspected thick duct lesion has typical size that fit to its configuration. Thus, on its evaluation need to be carefully evaluated the shape and size of the ductal change lesion. In some case, the diameter of the suspected lesion might be larger than 5 mm without any explanation of any accumulation of duct, suspected fatty lobule, nodule with marked lobulated margin, and diffuse prominent ducts, thus these cases should not be examined as focally thick

duct lesion.

The presence of the six associated ultrasound parameters in the focally thick duct

lesions, could be seen as internal nodularity (65.7%), mixed echoic wall (41.0%), location at the

periphery (69.0%), vascularity (35.2%), calcification (39.5%), and mean diameter of 4.50 (SD 1.43)

mm. Among the six parameters, vascularization showed significant association with the

proliferative lesion as histology outcome, p-value 0.004. Nevertheless, the rest of the parameters

จุหาลงกรณมหาวิทยาลัย

cannot be ignored during routine practice since their existence have clinical value and clinically

significant. The operational definition for some ultrasound variables needs more concerned to

be clear and can be established. This is impacted on the increasing the p-value on the

association analysis. Furthermore, it can affect the inter-rater reliability because of the vague of

the ductal change lesion definition in practice by one clinician to the others. In the future, need

further study to define the ductal change lesion more clearly.

C. Proliferative lesion model prediction development and performance

In our study, we created a proliferative lesion prediction equation in model 3 comprised of three predictors as ultrasound characteristics and demographic parameters. This is the first

study to evaluate a ductal change lesion of the breast in Thai women population for prediction

of some sonogram pertinent characteristics.

Since sonographic focally thick duct lesions is not established in practice guidelines, knowledge of the lesions is scarce, making it lack detailed characteristics (1). Most of the ductal change lesions were pauci-cellular samples which does not have uniformity in description, lead to some potential drawbacks in the routine practice. An identification and detection of sonogram variables that could predict proliferative lesions of the ducts is needed. According to categorized predictors in model 3, the predictive performance of model 2 is

vascularization parameter as fixed predictor. We used Hosmer-Lemeshow chi-square test to calibrate all models with significant results in model 3. The model had good discrimination that these showings indicated that the model had accurate predictions for patients. Confirmed results showed in probabilities by ROC curve (Figure 17) that revealed model 3 had higher AUC ROC as 0.671 (95%CI 0.59, 0.74) compared with two other methods. However, the variables age and setting might be found to be confounding factors in this prediction model (Table 9).

In the model 3, the age showed that women under 50-years old had 1.17-fold to have proliferative lesion compared to the older women. The previous study found higher odds ratio in younger age to the breast malignancy, accounted as 3.2-fold (13). The vascularization depicted the feeding vessel around the lesion. The formation of blood vessels was used for the grow of ductal proliferation or angiogenesis of breast carcinoma (33). Even though some ultrasound parameters did not appear as significant variables, such as ductal size, ductal location, any calcification, internal nodule, and mixed echoic wall, they remained important sonographic parameter in the practice (10, 11). The larger diameter, appearance of calcification, internal nodule, mixed echoic thick wall, and peripheral location showed a positive association towards breast disease (9-11). We compared the predictive model with the previous study by Park et al. The study showed prediction analysis between malignant and benign lesion on non-mass lesion. The study

showed odds ratio of ultrasound and mammogram parameters on non-mass lesion including ductal changes lesions. The results showed significant association between calcification on mammogram and distribution, calcification, architectural distortion and duct ectasia found on ultrasound (11). Some ultrasound parameters overlapped with our study, however, the scope of

the lesion in the previous study was broader, not only captured the ductal change lesions.

The final model shows high accessibility of health care setting since the vascularization predictor can be easily obtained by colour doppler ultrasound. The vascularization depicted as the strongest predictor. In the clinical practice, we can see the usage of vascularization through diagnostic utility with sensitivity of 45.9% (95% CI: 34.3, 57.9), specificity of 72.8% (95%CI: 64.5, 80.1), positive predictive value of 47.9% (95%CI: 35.9, 60.1), and negative predictive value of

71.2% (95% CI: 62.9, 78.6).

The proliferative lesion prediction model comprised of malignant and benign proliferative lesion, that can be used in routine practice. The feeding vessels showed as pertinent parameter to predict of proliferative lesions in focally thick duct lesion. The final prediction model which contained ultrasound parameters is suitable for recognizing the sub-centimetre lesion and assist the judgement on the decision making. Focally thick ducts without associated parameters could be observed with certain interval period using ultrasound since the lesion did

not give alarm to be suspected lesion.

D. Focally thick duct lesion in clinical practice routine

Various imaging modalities are available on breast ductal abnormalities evaluation.

Galactography, known as ductogram, remains the gold standard for ductal evaluation. The

method uses contrast agent that can help visualized any defect on duct that appeared as filling

defect (1). Ultrasound arises as the new of emerging ductal diagnostic tool. Using high resolution

of sonography can help to detect any duct dilatation and or duct thickened. This tool can also assist the diagnostic and therapeutic procedure using fine or core needle biopsy.

The procedure of detection on focally thick duct using ultrasound needs two different planes to confirm the configuration of tubular structure. Radial and anti-radial views help to diagnose the entity. Radial view will give location and ductal extension from subareolar to peripheral, and anti-radial view shows the echoic content and ductal margin (1). Additional colour doppler image is warranted to show the vascularization activity around the focally thick duct.

The detection suspicious focally thick duct can make significant change in patients' diagnosis since most of them was non proliferative lesion (66.2%), especially scant cellularity in cytology (52.4%). However, 8.2% was malignant proliferative lesion, which the proportion is outnumbered the probability of breast cancer according to BIRADS 3. Hence, about 33.8% of the patients carefully need ultrasound examination for focal thick duct lesion identification, follow up, and/or biopsy procedure. Early detection for focally thick duct utilized the benefit of ultrasound to detect sub-centimetre lesion in breast ducts using vacuum assisted biopsy guided by ultrasound, because it can diagnosed the breast malignancy earlier and leaved non suspicious ductal lesion to be followed up (17, 22).

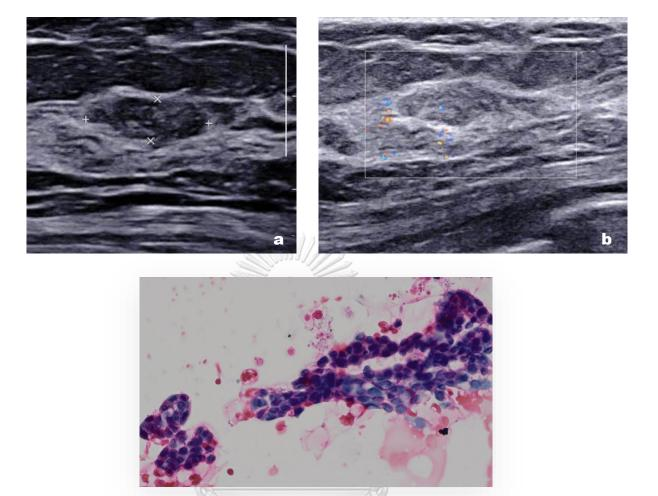

จุหาลงกรณ์มหาวิทยาลัย

Figure 20. The focally thick duct lesion as a benign proliferative lesion (a) that stable until 3 years follow up by ultrasound (b). Previously, the cytology described as proliferative with moderate cellularity and non-atypia cell.

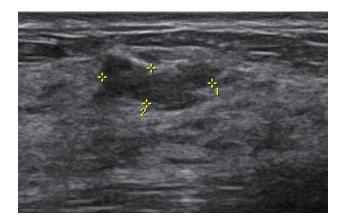

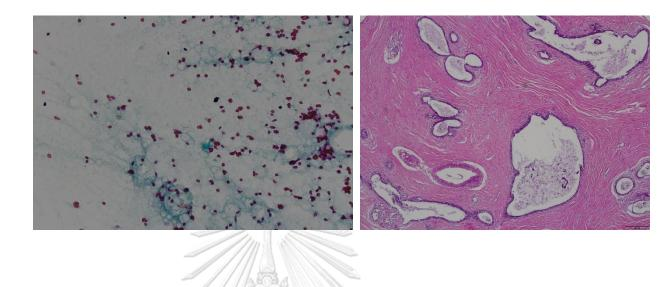

Figure 21. The focally thick duct lesion revealed as non-proliferative duct dilatation. Previously, the cytology described as scant cellularity with adipose tissue.

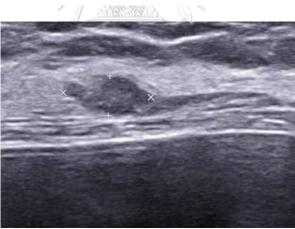

Figure 22. The focally thick duct lesion revealed as invasive carcinoma, then surgery. Previously, the cytology described as proliferative and atypia cell, which showed early diagnosis on this lesion from screening.

Management of focally thick duct lesions found on ultrasound can be challenging (12).

Of the final outcome, 71 cases had proliferative ductal lesions with 18 of which were malignant.

It is important to identify the lesion at screening and follow up study. Due to the consideration of high-risk on malignancy, surgical procedure was often advised (12, 34). However, follow up care on imaging and clinical was beneficial to reduce the burden on patient due to unnecessary surgical procedure. The non-proliferative disease was found in 66.2% of cases (52.4% yielded scanty cells on FNA). In addition, ultrasound follow up of the certain lesions was warranted because certain number is scant cellularity that unmerited biopsy.

E. Strength and limitations

Our study has several limitations: first, this is a retrospective study which did not show

real time ultrasound procedure. As a result of the limited images from retrospective study, some

ultrasound parameters cannot be evaluated, and the case was excluded. Second, as we did not

conduct external validation, our prediction models might not be generalizable to all patients.

Despite these limitations, our study has several strengths. First, there are limited number of

CHULALONGKORN UNIVERSITY

studies on ductal change lesions and our study is the first to assess focally thick duct lesion specifically in Thai patients. Second, the identification of ultrasound parameter that simple and easily to found during routine practice since ultrasound is an efficient and cost-effective tool to assess any breast abnormality. Third, the predictors in proliferative lesion which provide less bias

in routine clinical practice.

CHAPTER V

CONLUSION AND RECOMMENDATIONS

CONLUSION

Breast ductal change was present as tubular-shape structure with focal abnormality in

ultrasound. Vacuum-assisted biopsy guided by ultrasound can improve the accuracy of sampling,

because the ductal change is a sub-centimeter lesion that smaller than 1 cm and located within

a duct. Among the six ultrasound parameters, vascularization showed significant association with

the proliferative lesion as histology outcome.

Proliferative lesion prediction model is developed in this study. The fixed predictor

which is vascularization shown to be most significant predictor in the model. More than half of

the lesion resulted in scant cellularity with non-proliferative outcome. According to analysis of

the parameters, follow up of the certain lesions is needed because certain number of lesion

were scant cellularity that unwarranted biopsy. In the prediction model, the absence of

vascularity was entailed follow up study rather than biopsy. The proliferative lesion prediction

model is expected to help assist the radiologist to early detect for focally thick duct lesion and

avoid unnecessary biopsy procedure for the patients.

RECOMMENDATIONS

Further study needs to conduct in prospective study and external validation should be done. This study started from the practical daily work from the basis of experience, so it needs more in specific definition of predictor for the future project. Besides, inter-rater reliability analysis can be performed in multi-centre study. More sonographic characteristics should be explored as

predictor candidate, such as types of calcifications and periductal area with specific and clear-cut

definition.



CHULALONGKORN UNIVERSITY

Appendices

No. Form :

Date

Case Record Form : DD/DD/20DD (date/month/year) Patient's Characteristics 1. Date of FNAB guided by US

2. Age years old \square_1 : Setting #1 3. Clinical settings \square_2 Setting #2

(date/month/year)

Setting #3

Histology Finding

4. Diagnosis :

 \square_1 5. Surgery : Yes

Years:

 \square_3

Code ID:

			No		\square_2
6. Classification of surrogate outcome:					
	Cytology suggesting	prolifera	tive lesion or n	nalignancy	\square_1
	Cytology suggesting non-proliferative lesion				
7.	Classification of final ou	itcomes:	1/2		
	Histology verifying p	roliferati	ve lesion or ma	alignancy	\square_1
Histology verifying non-proliferative lesion					\square_2
Cytology suggesting non-proliferative lesion AND					\square_3
no progression over follow-up					
Ultrasound Finding ชาลงกรณ์มหาวิทยาลัย Chulalongkorn University					
1.	Internal nodularity	:	Present	\square_1	
			Absent	\square_2	
2.	Location	:	Central	\square_1	
			Peripheral	\square_2	
3.	Mixed echoic wall	:	Present	\square_1	

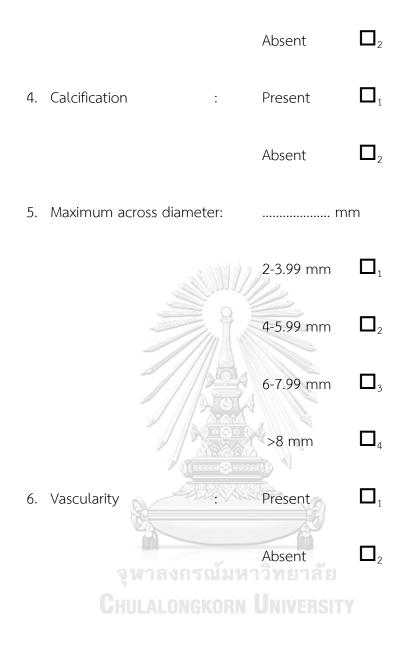

REFERENCES

1. Ferris-James DM, Iuanow E, Mehta TS, Shaheen RM, Slanetz PJ. Imaging Approaches to Diagnosis and Management of Common Ductal Abnormalities. RadioGraphics. 2012;32(4):1009-30.

2. Hsu W, Zhou X, Petruse A, Chau N, Lee-Felker S, Hoyt A, et al. Role of Clinical and Imaging Risk Factors in Predicting Breast Cancer Diagnosis Among BI-RADS 4 Cases. Clin Breast Cancer. 2019;19(1):e142-e51.

3. Lee J. Practical and illustrated summary of updated BI-RADS for ultrasonography. Ultrasonography. 2017;36(1):71-81.

4. Park CJ, Kim EK, Moon HJ, Yoon JH, Kim MJ. Reliability of Breast Ultrasound BI-RADS Final Assessment in Mammographically Negative Patients with Nipple Discharge and Radiologic Predictors of Malignancy. J Breast Cancer. 2016;19(3):308-15.

5. Guo R, Lu G, Qin B, Fei B. Ultrasound Imaging Technologies for Breast Cancer Detection and Management: A Review. Ultrasound Med Biol. 2018;44(1):37-70.

6. Kim KW, Cho KR, Seo BK, Whang KW, Woo OH, Oh YW, et al. Sonographic Findings of Mammary Duct Ectasia: Can Malignancy be Differentiated from Benign Disease? jbc. 2010;13(1):19-26.

7. Dogan BE, Ceyhan K, Tukel S, Saylisoy S, Whitman GJ. Ductal dilatation as the manifesting sign of invasive ductal carcinoma. J Ultrasound Med. 2005;24(10):1413-7.

8. Rubin E, Mazur MT, Urist MM, Maddox WA. Clinical, radiographic, and pathologic correlation of atypical hyperplasia, ductal carcinoma in situ, and ductal carcinoma in situ with micro-invasion. The Breast. 1993;2(1):21-6.

9. El Sheikh H, Almetaher HA, Abdalla HS, Shareef MM. Intraductal breast masses: Sonographic and mammographic predictors of malignancy. The Egyptian Journal of Radiology and Nuclear Medicine. 2015;46(4):1271-8.

10. Kim WH, Chang JM, Moon WK, Cho N, Yi A, Koo HR, et al. Intraductal Mass on Breast Ultrasound: Final Outcomes and Predictors of Malignancy. American Journal of Roentgenology. 2013;200(4):932-7.

11. Park JW, Ko KH, Kim EK, Kuzmiak CM, Jung HK. Non-mass breast lesions on

ultrasound: final outcomes and predictors of malignancy. Acta Radiol. 2017;58(9):1054-60.

12. Guo Y, Raghu M, Durand M, Hooley R. Retroareolar masses and intraductal abnormalities detected on screening ultrasound: can biopsy be avoided? Br J Radiol. 2018;91(1090):20170816.

13. Bae MS, Moon WK, Cho N, Chang JM, Seo M, Park I-A, et al. Patient Age and Tumor Size Determine the Cancer Yield of Preoperative Bilateral Breast MRI in Women With Ductal Carcinoma In Situ. American Journal of Roentgenology. 2013;201(3):684-91.

14. Cheng SA, Liang LZ, Liang QL, Huang ZY, Peng XX, Hong XC, et al. Breast cancer laterality and molecular subtype likely share a common risk factor. Cancer Manag Res. 2018;10:6549-54.

15. Perkins CI, Hotes J, Kohler BA, Howe HL. Association between breast cancer laterality and tumor location, United States, 1994-1998. Cancer Causes Control. 2004;15(7):637-45.

16. Calas MJG, Koch HA, Dutra MVP. Ultra-sonografia mamária: avaliação dos critérios ecográficos na diferenciação das lesões mamárias. Radiologia Brasileira. 2007;40:1-7.

17. Amedee RG, Dhurandhar NR. Fine-needle aspiration biopsy. Laryngoscope. 2001;111(9):1551-7.

18. Mitra S, Dey P. Grey zone lesions of breast: Potential areas of error in cytology. J Cytol. 2015;32(3):145-52.

19. Vittinghoff E, McCulloch CE. Relaxing the rule of ten events per variable in logistic and Cox regression. Am J Epidemiol. 2007;165(6):710-8.

20. Silvera SA, Rohan TE. Benign proliferative epithelial disorders of the breast: a review of the epidemiologic evidence. Breast Cancer Res Treat. 2008;110(3):397-409.

21. Liberman L, Morris EA, Dershaw DD, Abramson AF, Tan LK. Ductal Enhancement on MR Imaging of the Breast. American Journal of Roentgenology. 2003;181(2):519-25.

22. Pistolese CA, Castrignanò A, Ricci F, Meucci R, Croce G, Mondillo M, et al. Ultrasound-Guided Vacuum-Assisted Biopsy in Small Breast: A Cost-Saving Solution. Clin Breast Cancer. 2019;19(2):e352-e7.

23. Sampatanukul P, Boonjunwetwat D, Thanakit V, Pak-Art P. Integrated criteria of

fine-needle aspiration cytology and radiological imaging for verification of breast cancer in nonpalpable lesions. J Med Assoc Thai. 2006;89(2):236-41.

24. Watanabe T, Yamaguchi T, Tsunoda H, Kaoku S, Tohno E, Yasuda H, et al. Ultrasound Image Classification of Ductal Carcinoma In Situ (DCIS) of the Breast: Analysis of 705 DCIS Lesions. Ultrasound Med Biol. 2017;43(5):918-25.

25. Yue D, Swinson C, Ravichandran D. Triple assessment is not necessary in most young women referred with breast symptoms. Ann R Coll Surg Engl. 2015;97(6):466-8.

26. Sangma MB, Panda K, Dasiah S. A clinico-pathological study on benign breast diseases. J Clin Diagn Res. 2013;7(3):503-6.

27. Nigam M, Nigam B. Triple Assessment of Breast – Gold Standard in Mass Screening for Breast Cancer Diagnosis. IOSR Journal of Dental and Medical Sciences (IOSR-JDMS). 2013;7(3):1-7.

28. Karim MO, Khan KA, Khan AJ, Javed A, Fazid S, Aslam MI. Triple Assessment of Breast Lump: Should We Perform Core Biopsy for Every Patient? Cureus. 2020;12(3):e7479.

29. Singh A, Sofia, N.S.Neki. Diagnostic accuracy of triple assessment in palpable breast lump. International Journal of Current Research in Medical Sciences. 2017;3(6):1-8.

30. Chen R, Hu B, Zhang Y, Liu C, Zhao L, Jiang Y, et al. Differential diagnosis of plasma cell mastitis and invasive ductal carcinoma using multiparametric MRI. Gland Surg. 2020;9(2):278-90.

31. Schnitt SJ, Collins LC. Biopsy interpretation of the breast. 2013:69-93.

32. Boonjunwetwatmd D, Chyutipraiwan U, Sampatanukul P, Chatamra K. Sensitivity of mammography and ultrasonography on detecting abnormal findings of ductal carcinoma in situ. J Med Assoc Thai. 2007;90(3):539-45.

33. Carpenter PM, Chen WP, Mendez A, McLaren CE, Su MY. Angiogenesis in the progression of breast ductal proliferations. Int J Surg Pathol. 2011;19(3):335-41.

34. Youk JH, Kim EK, Kwak JY, Son EJ, Park BW, Kim SI. Benign papilloma without atypia diagnosed at US-guided 14-gauge core-needle biopsy: clinical and US features predictive of upgrade to malignancy. Radiology. 2011;258:81.



Chulalongkorn University



Chulalongkorn University

VITA

NAME	Anggareni Ayu Rengganis		
DATE OF BIRTH	26 March 1993		
PLACE OF BIRTH	Yogyakarta, Indonesia		
INSTITUTIONS ATTENDED	Medical Doctor, Faculty of Medicine, Nursing, and Public Health,		
	Universitas Gadjah Mada, Indonesia (2011- 2017)		
HOME ADDRESS	Petchaburi Soi 6, Ratchathewi, Bangkok, Thailand, 10400		
PUBLICATION	1. Choridah L, Icanervilia AV, de Wit MJM, van Asselt ADI,		
	Kurniawan WT, Fahmi YI, Rengganis AA. 2021. Knowledge and		
2	Acceptance Towards Mammography as Breast Cancer Screening		
6	Tool Among Yogyakarta Women and Health Care Providers		
1	(Mammography Screening in Indonesia). J Cancer Educ. 36(3):532-		
J	537. doi: 10.1007/s13187-019-01659-3. PMID: 31776894; PMCID:		
	PMC8099792.		
	2. Retnowulan H, Achadiono DNW, Rengganis AA. 2016. The		
0	relationship between six minutes walking distance and quality of		
(C)	life in pulmonary tuberculosis sequelae patients. Acta Interna The		
-	Journal of Internal Medicine. 6(2): 56-65. doi:		
จุ พา	10.22146/actainterna.35840		
AWARD RECEIVED CHUL	Silver Medal Winner of Indonesian National Scientific Week in		
	Research, Indonesia (2014)		
	The research's title is optimization of synthetic leather design with		
	lead filler as radiation-protecting apron for health care provider in		
	radiology unit		